



ALT SOLUNUM YOLU ENFEKSİYONLARI

Radyolojik Ayırıcı Tanı

Dr Hüdaver Alper

Ege Üniversitesi Tıp Fakültesi

Radyoloji Anabilim Dalı

Pediyatrik Radyoloji Bilim Dalı

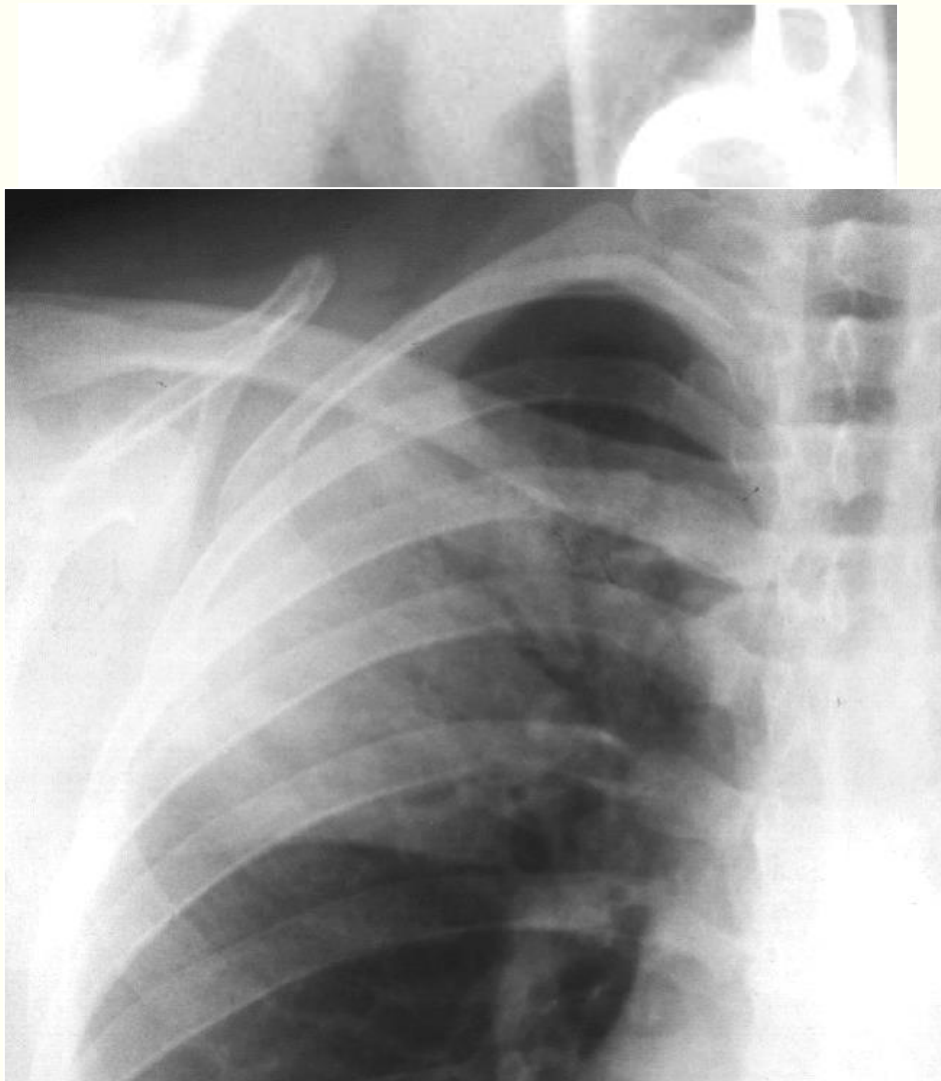

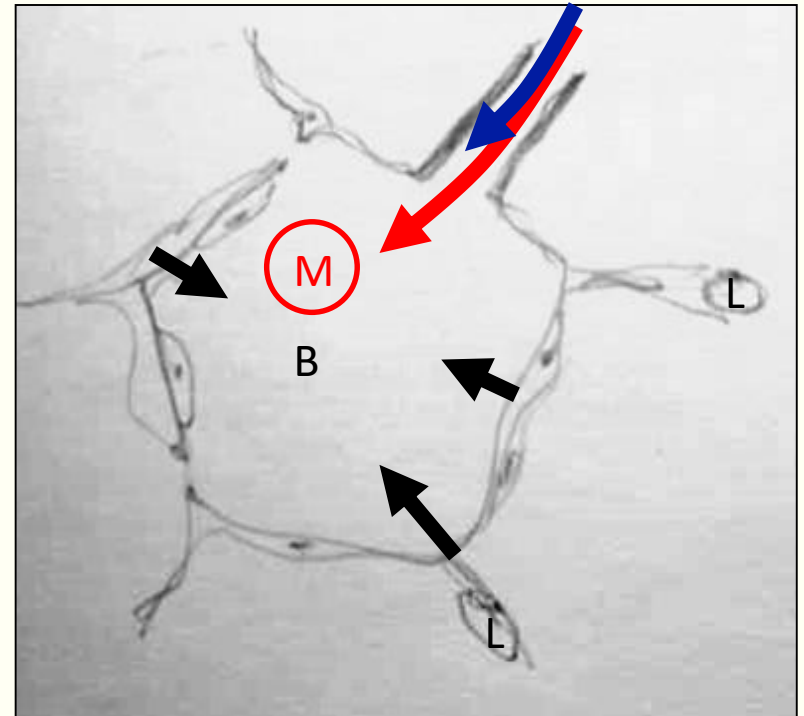

Acute Lower Respiratory Tract Infection.
N Engl J Med; 358:716-727, 2008

Joseph P. Mizgerd, Sc.D.



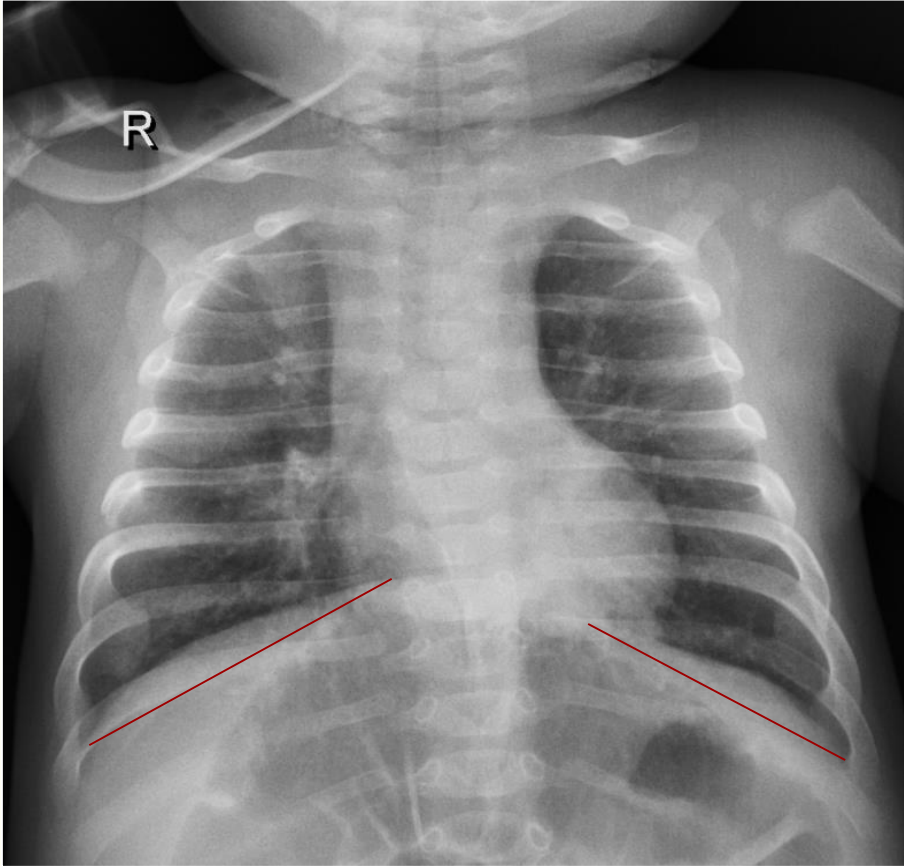

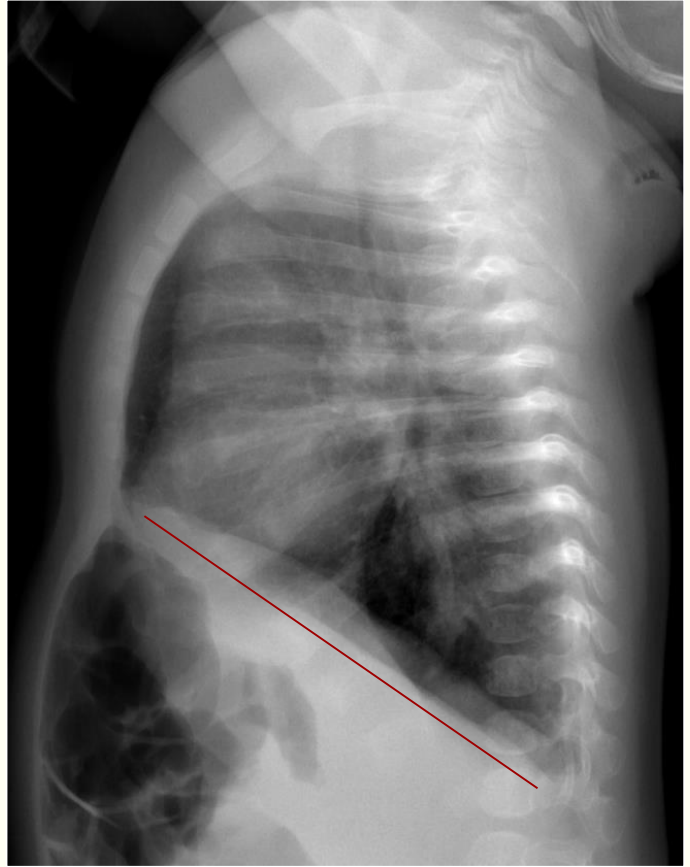

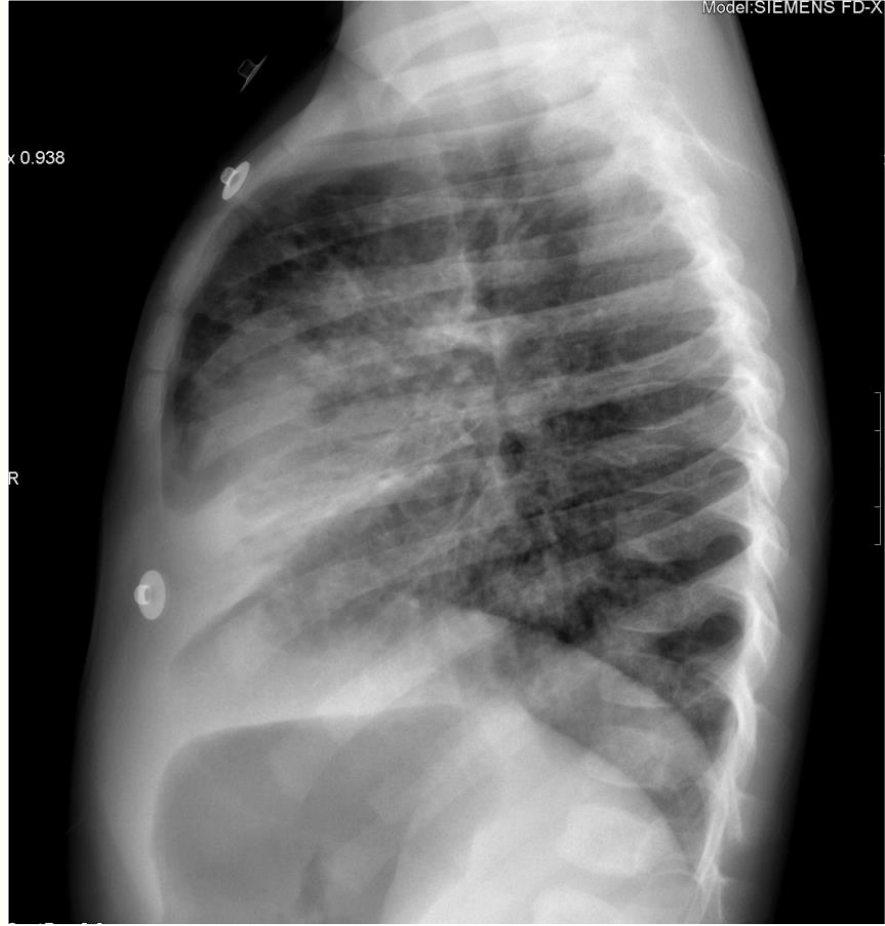

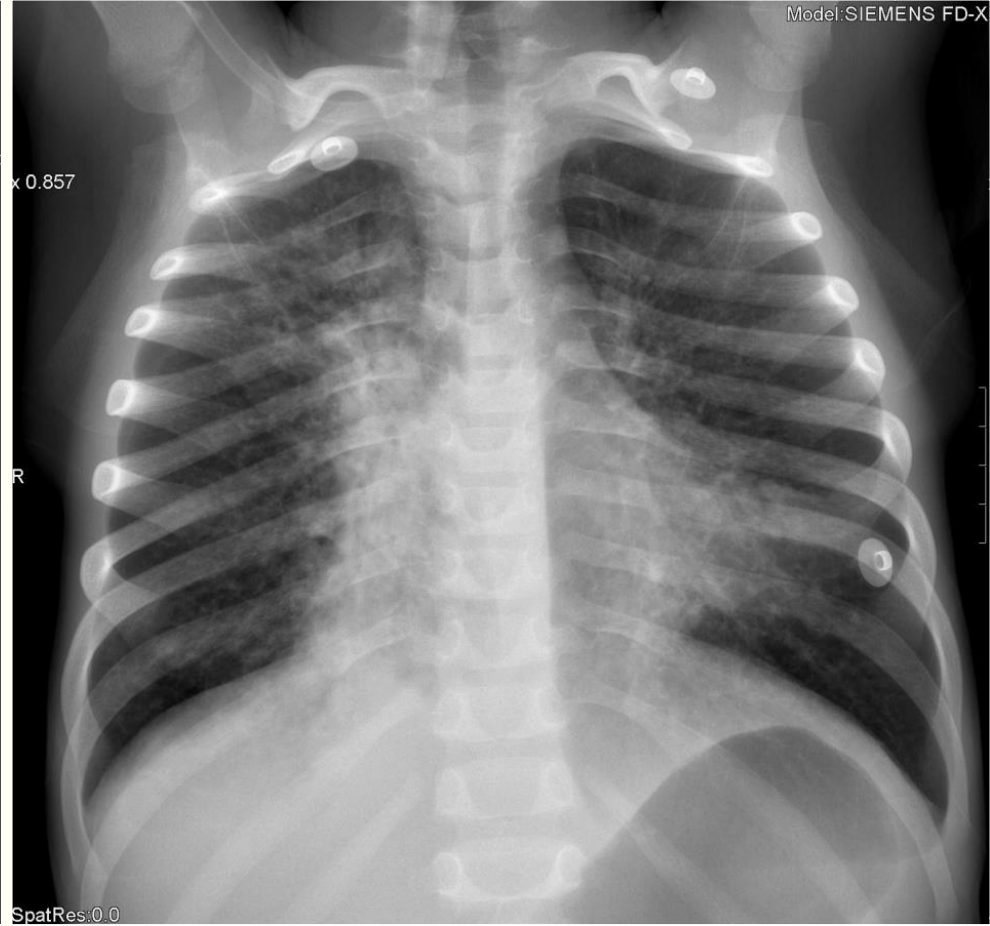

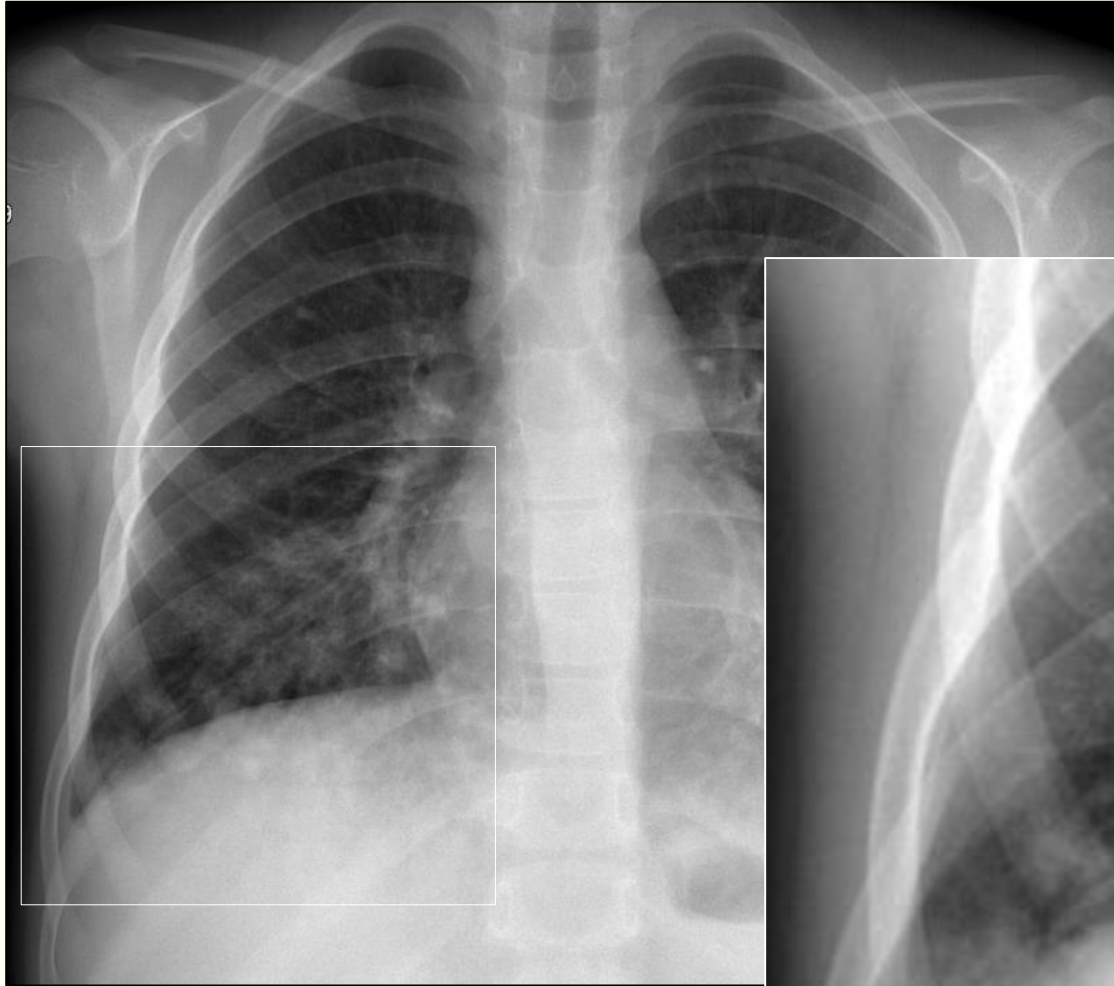

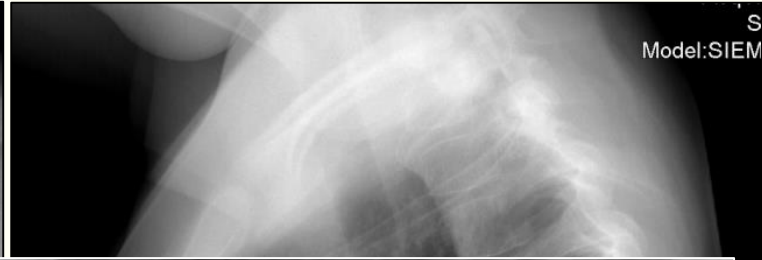

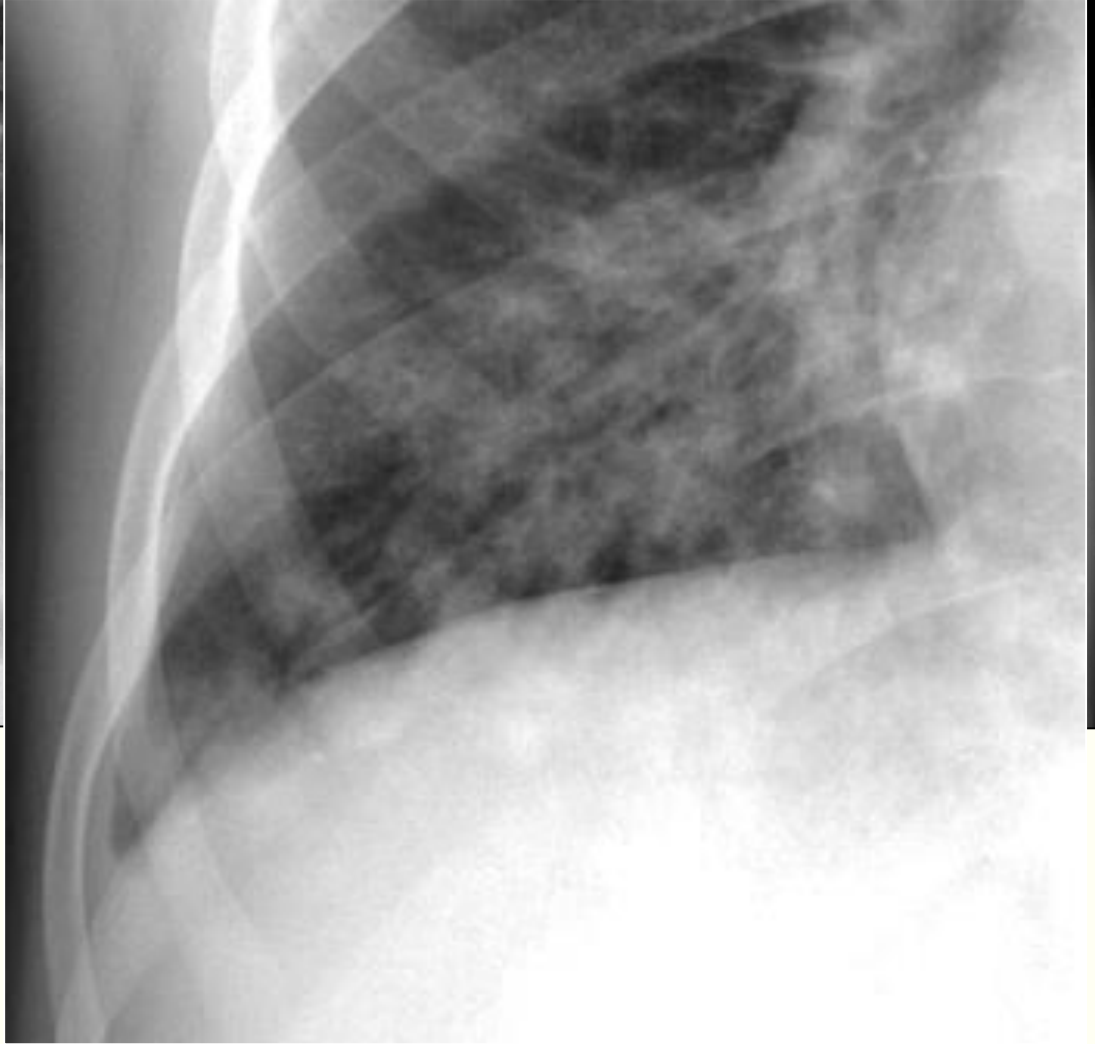

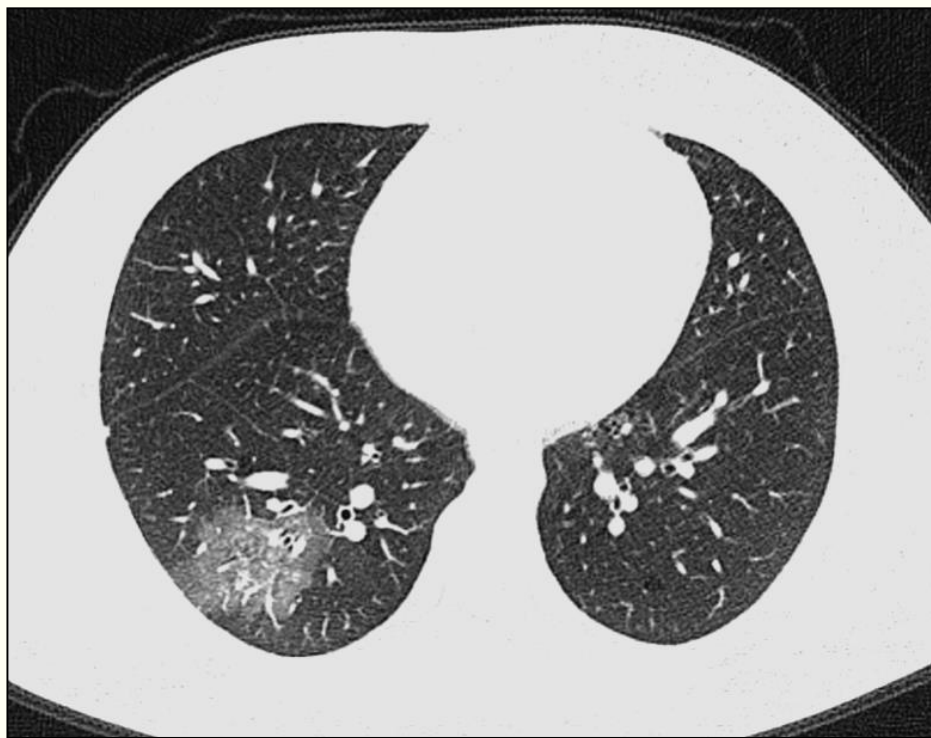

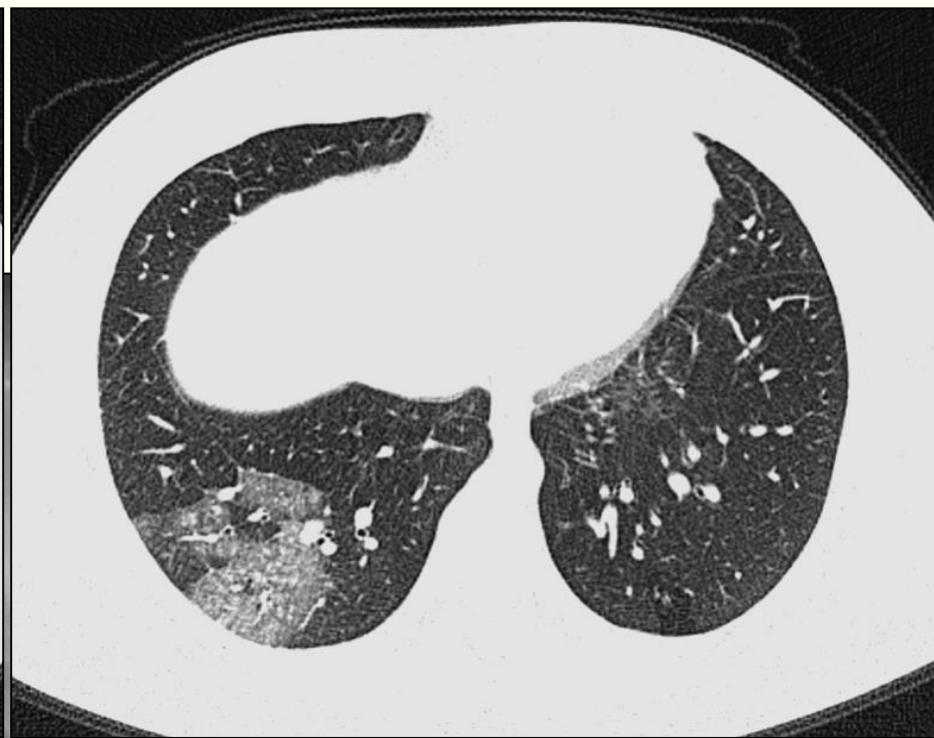

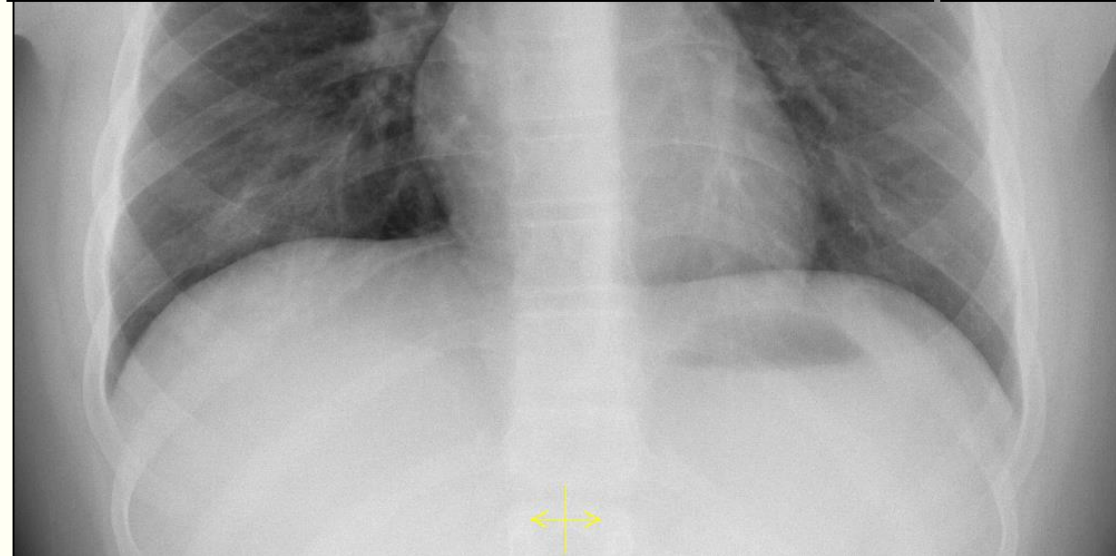

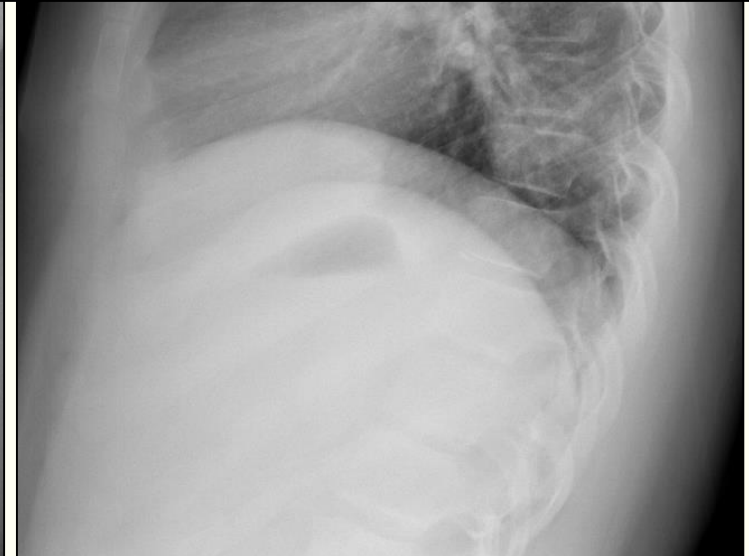

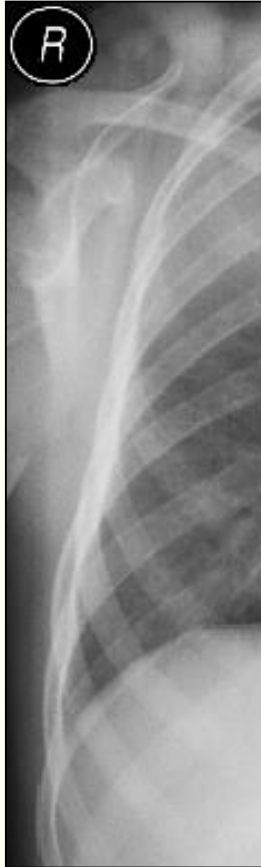

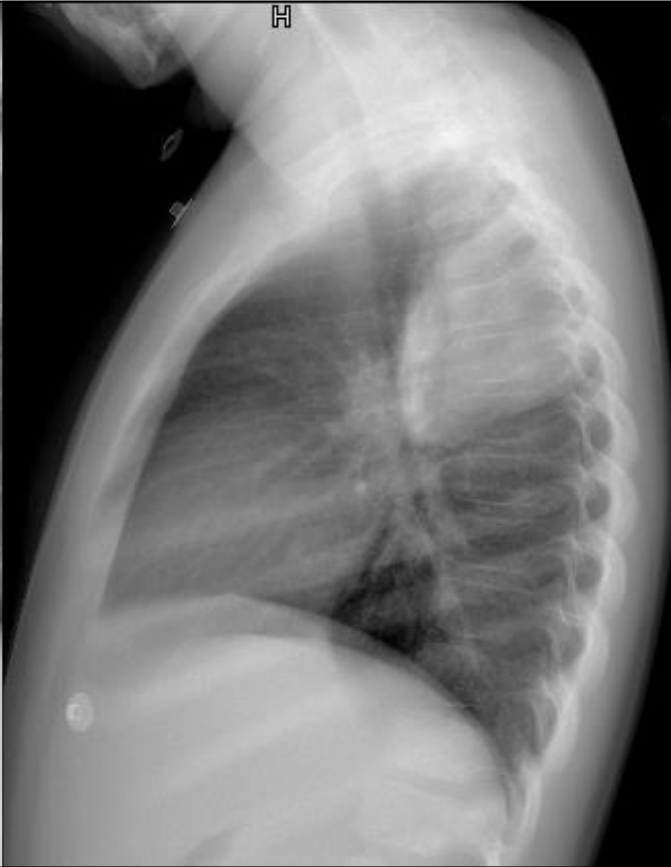

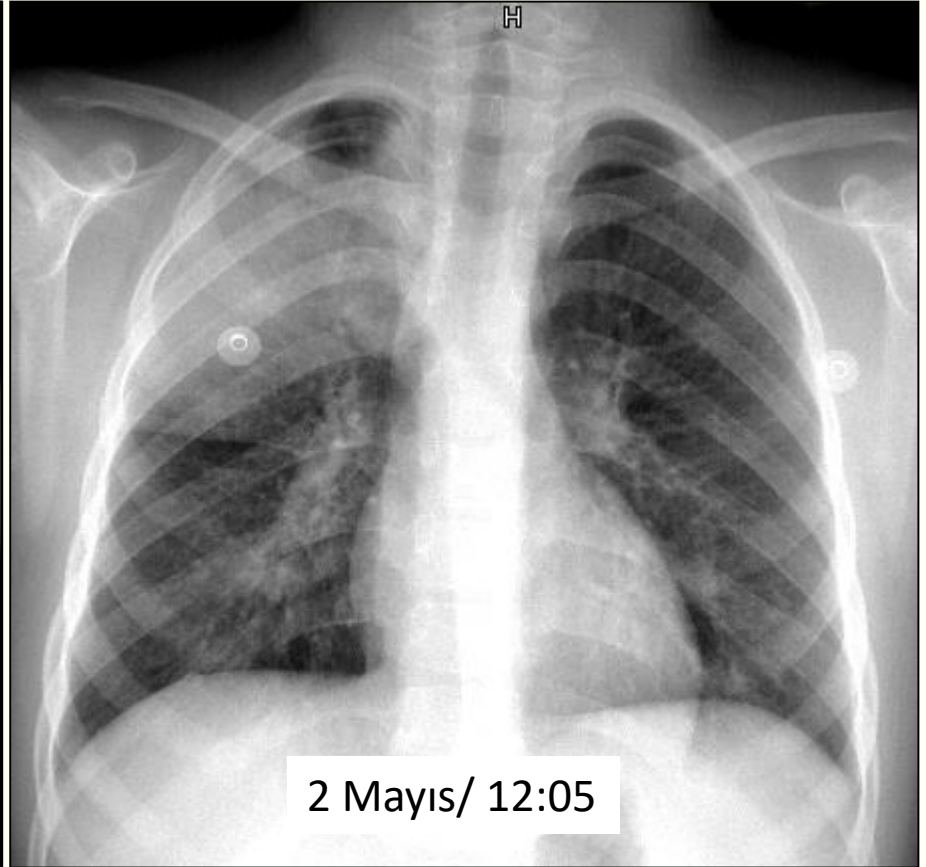

2 Mayıs/ 12:05

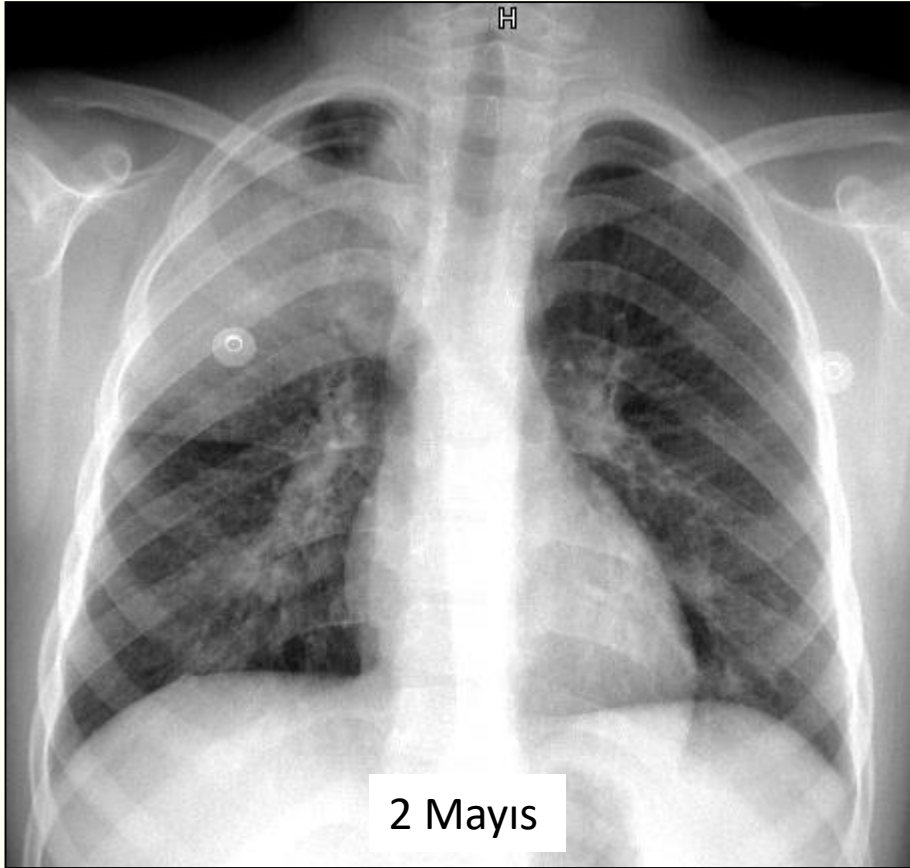

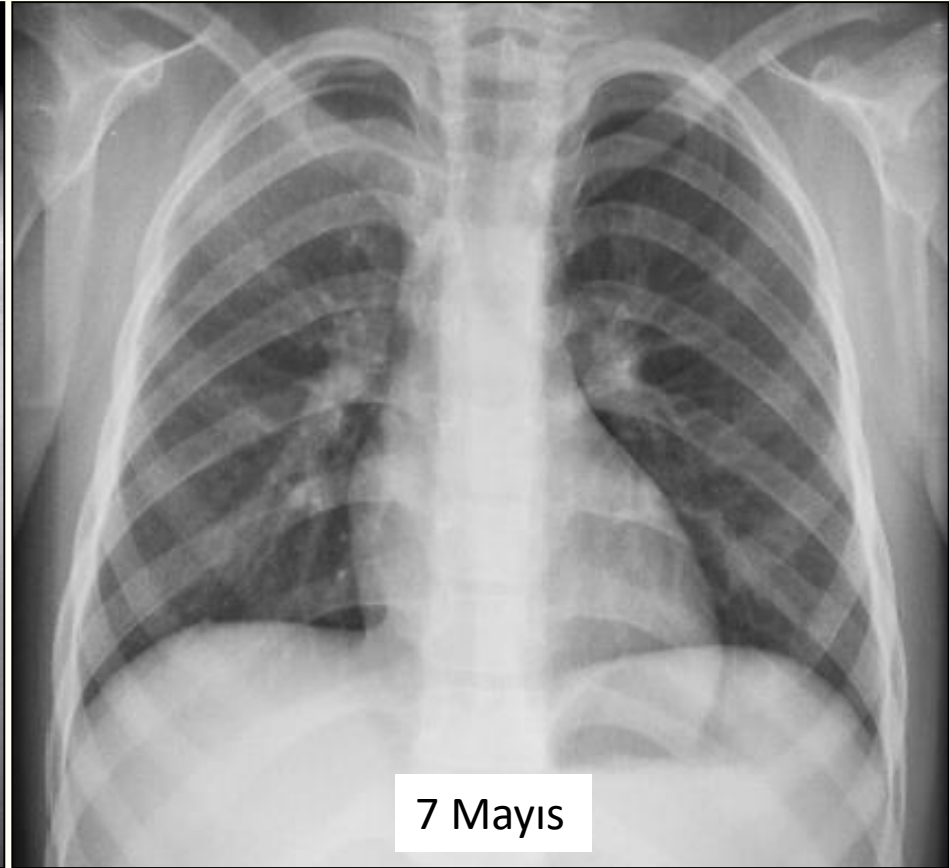

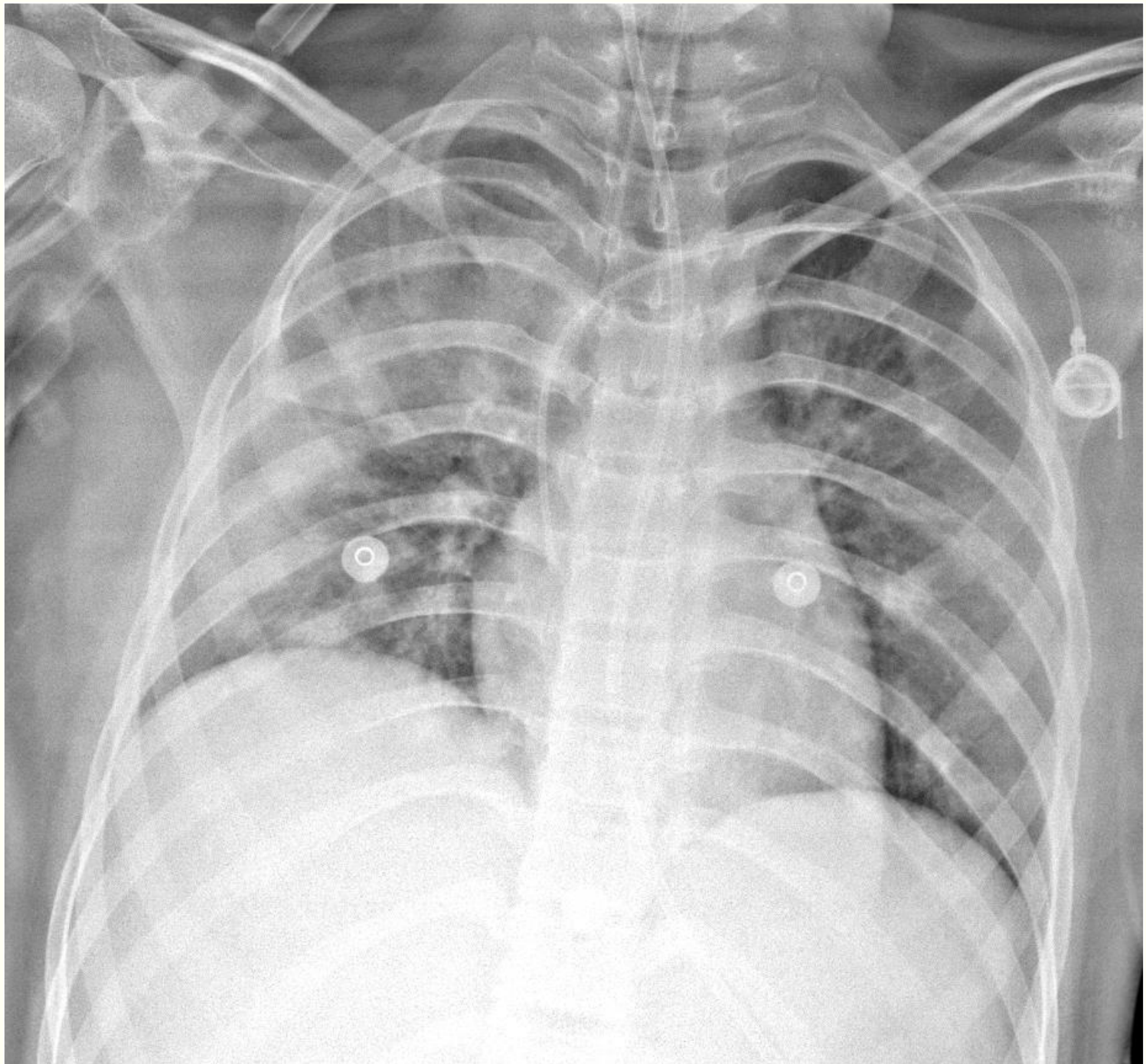

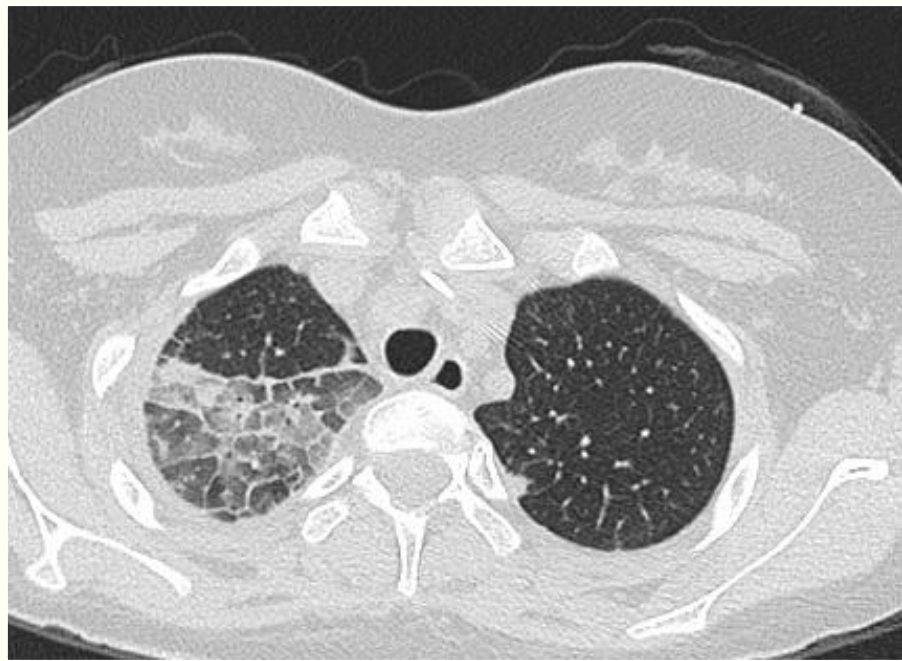

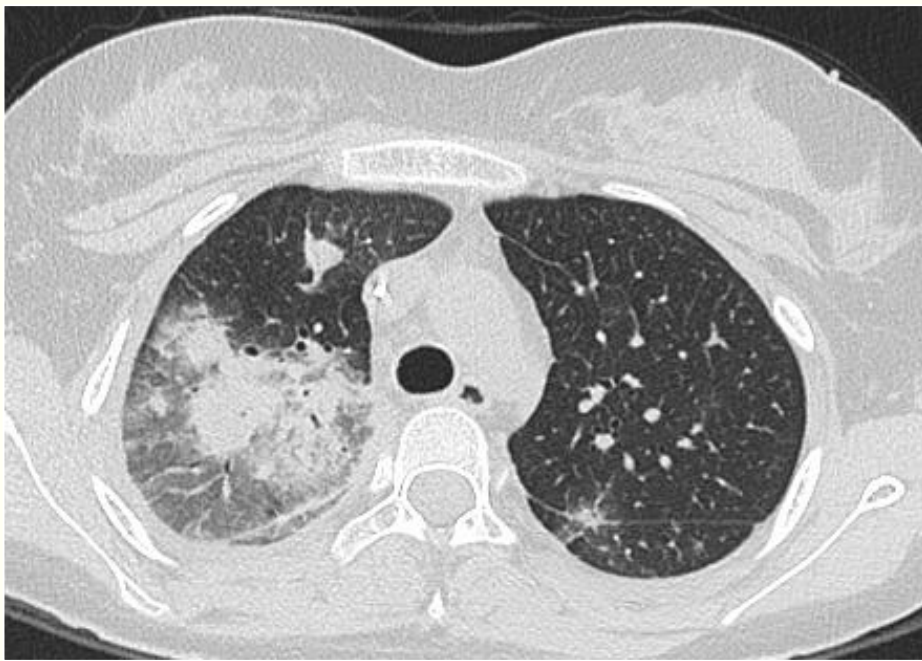

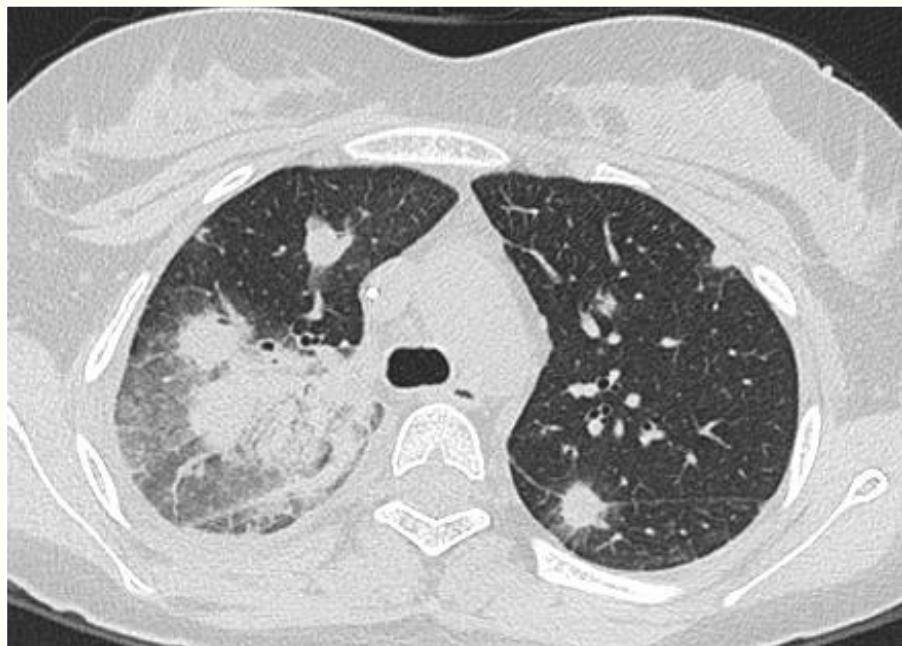

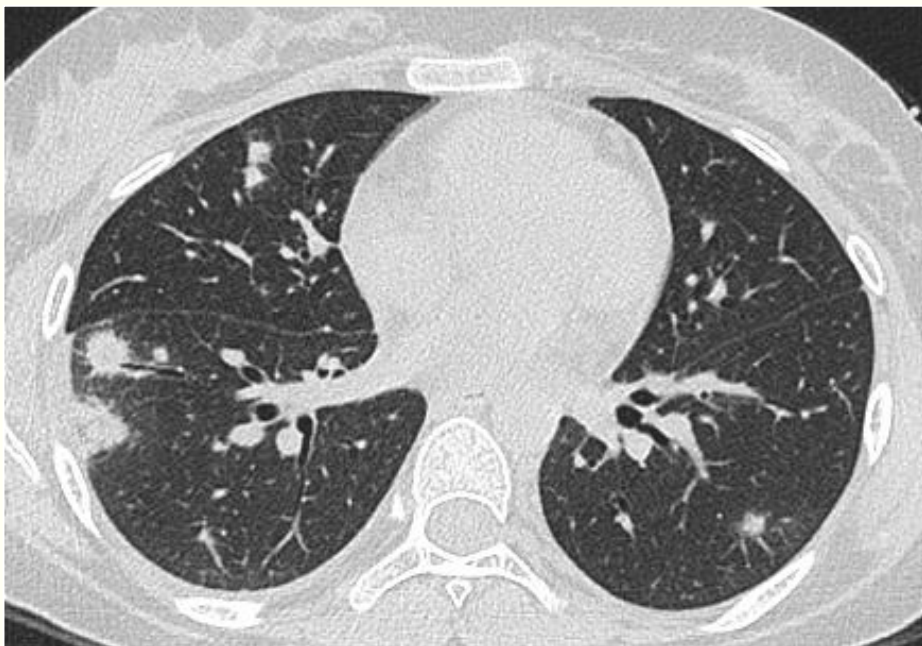

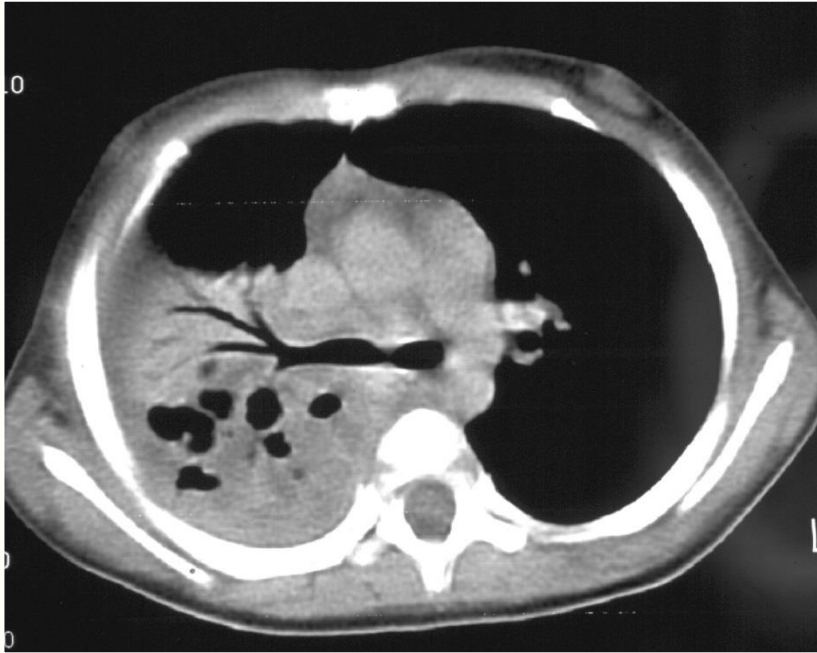

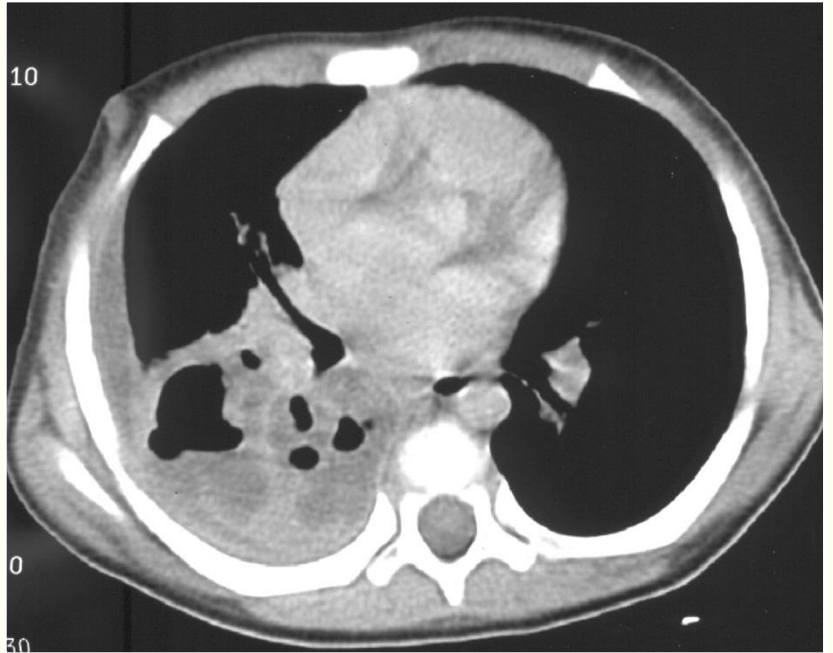

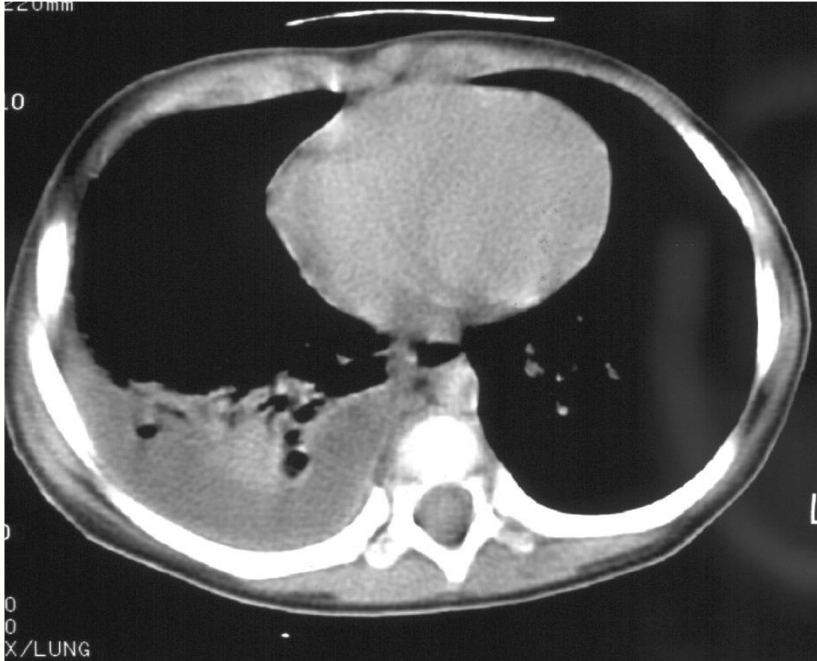

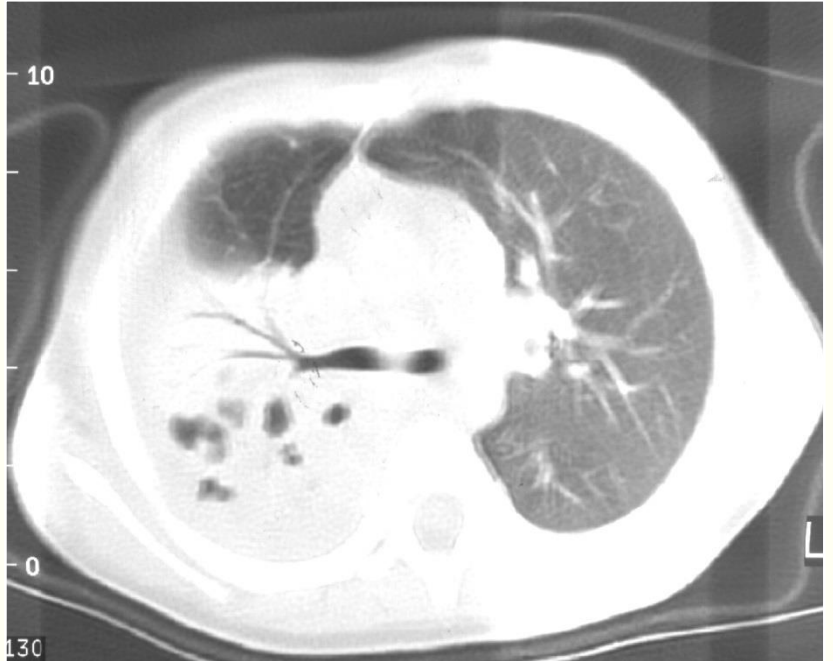

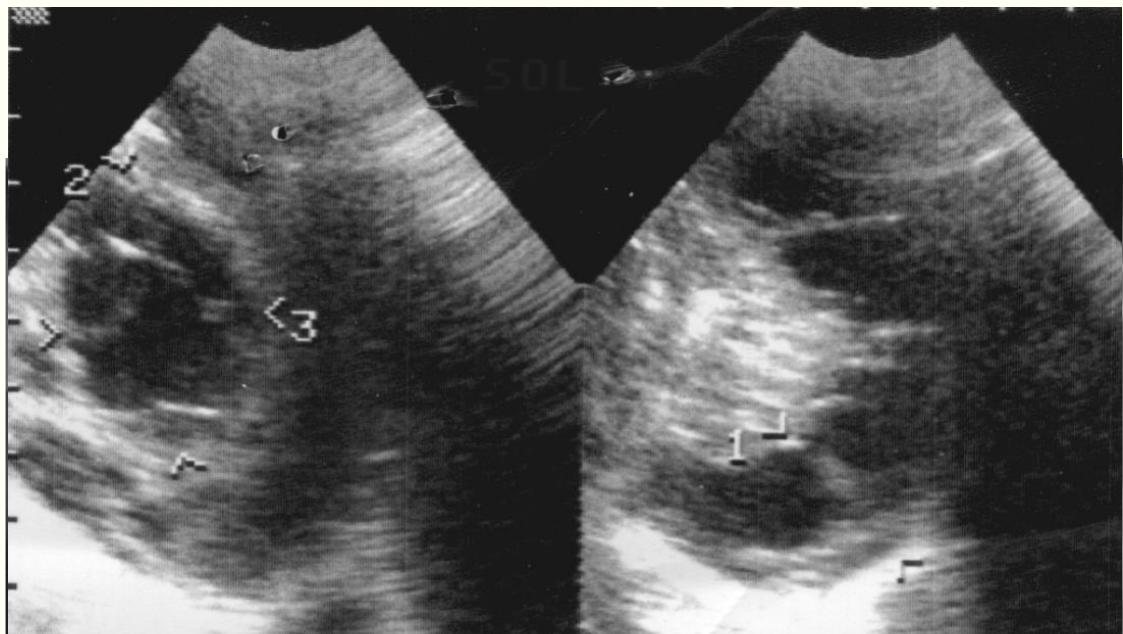

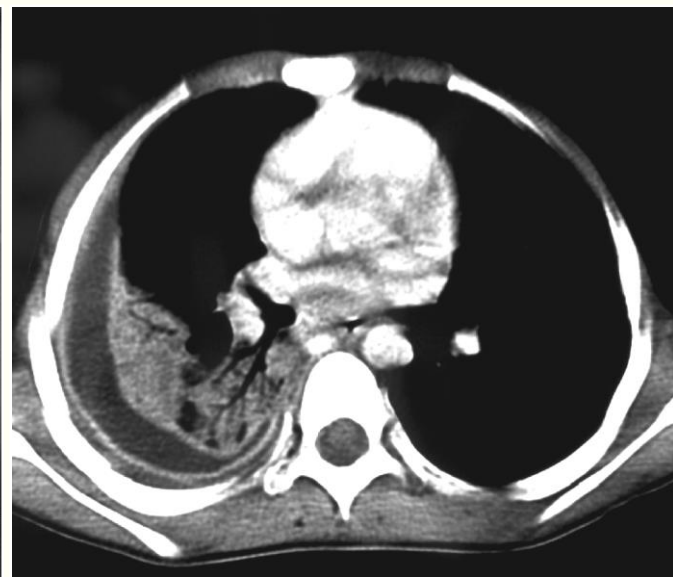

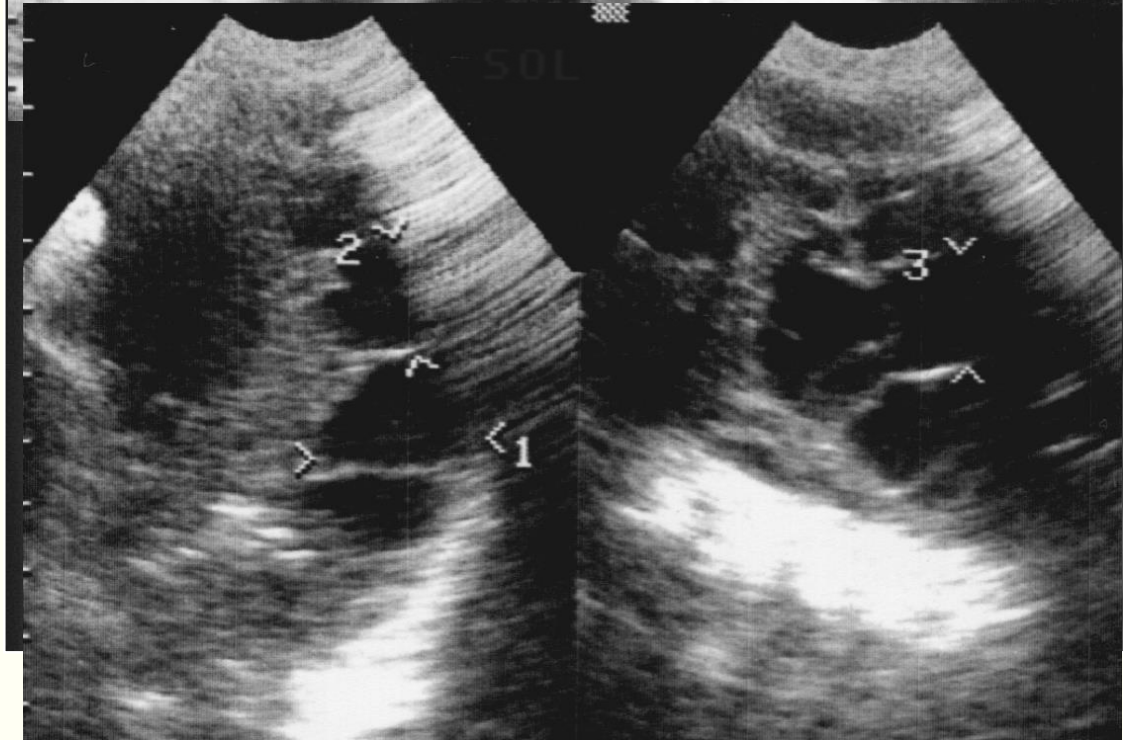

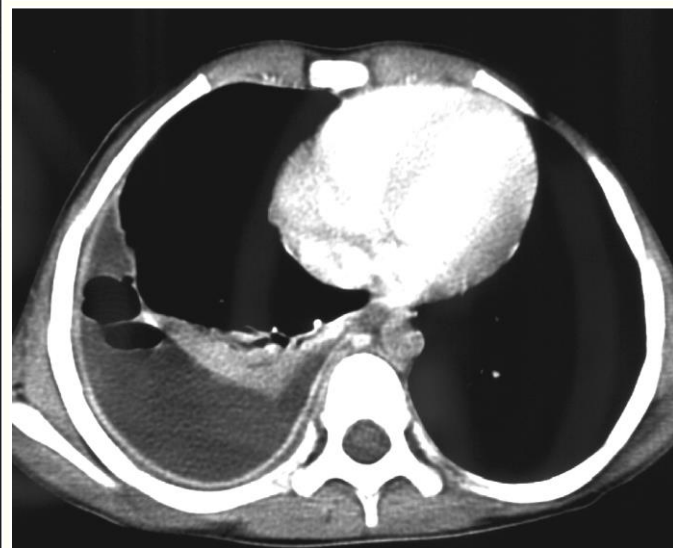

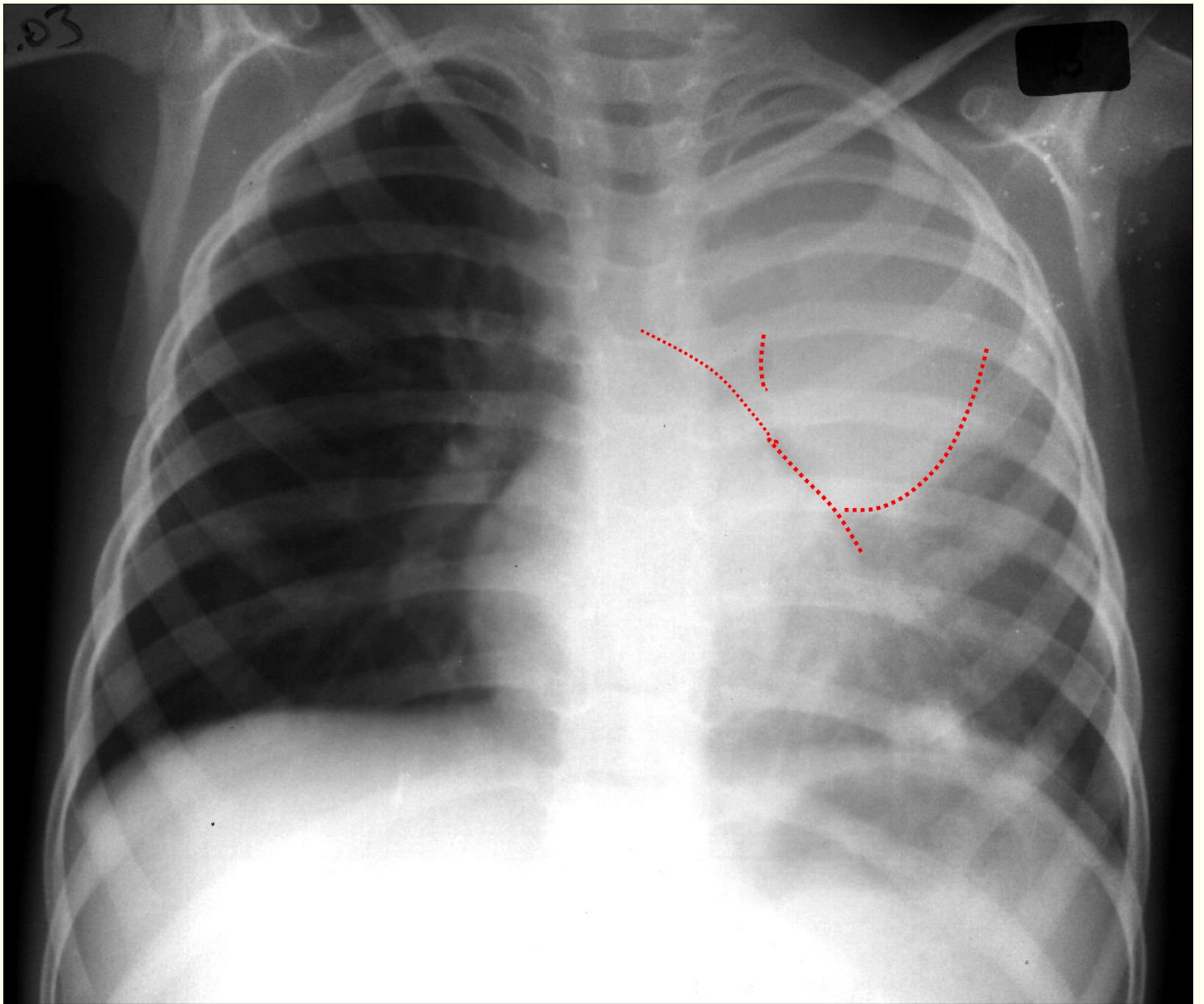

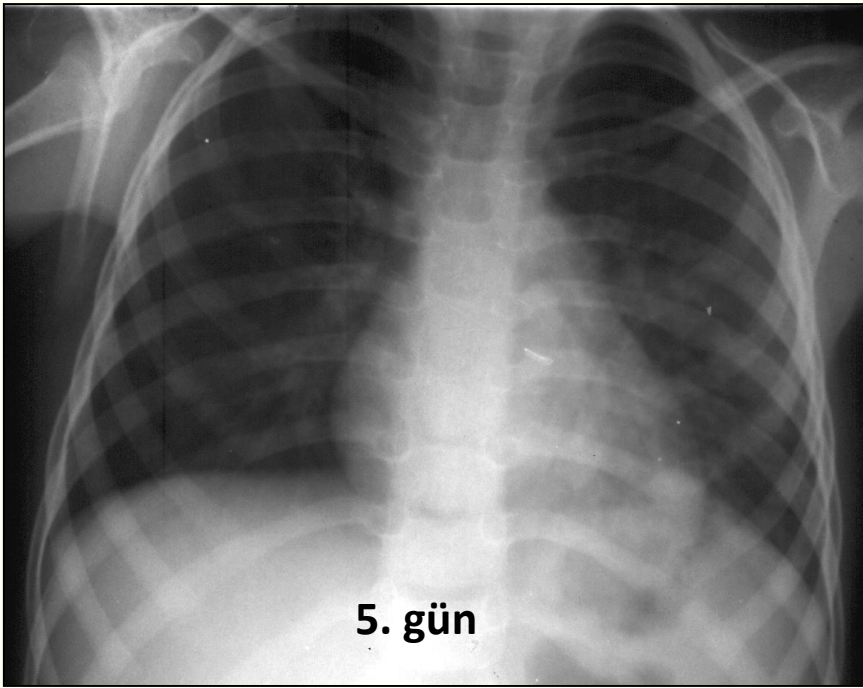

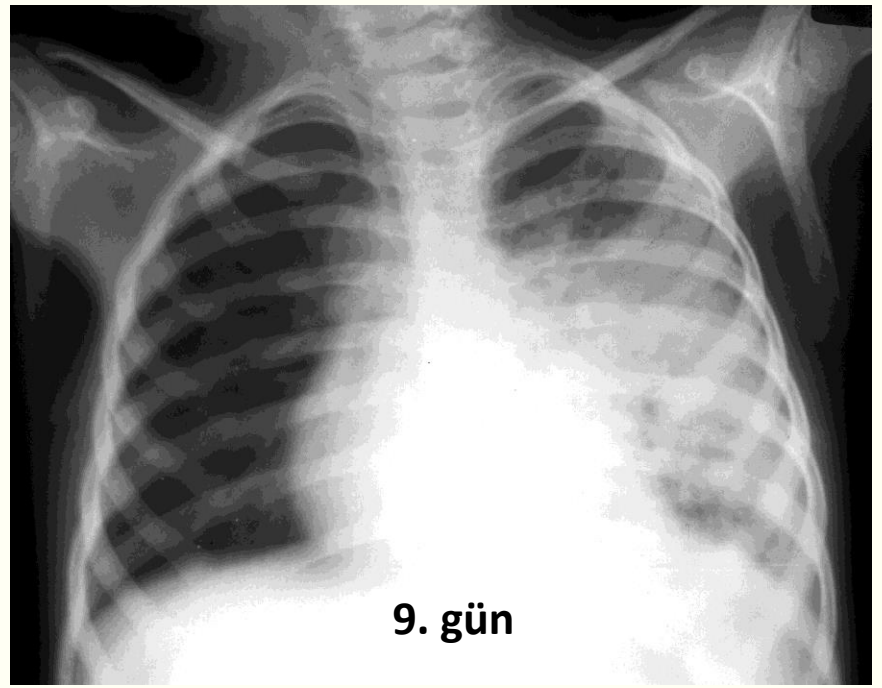

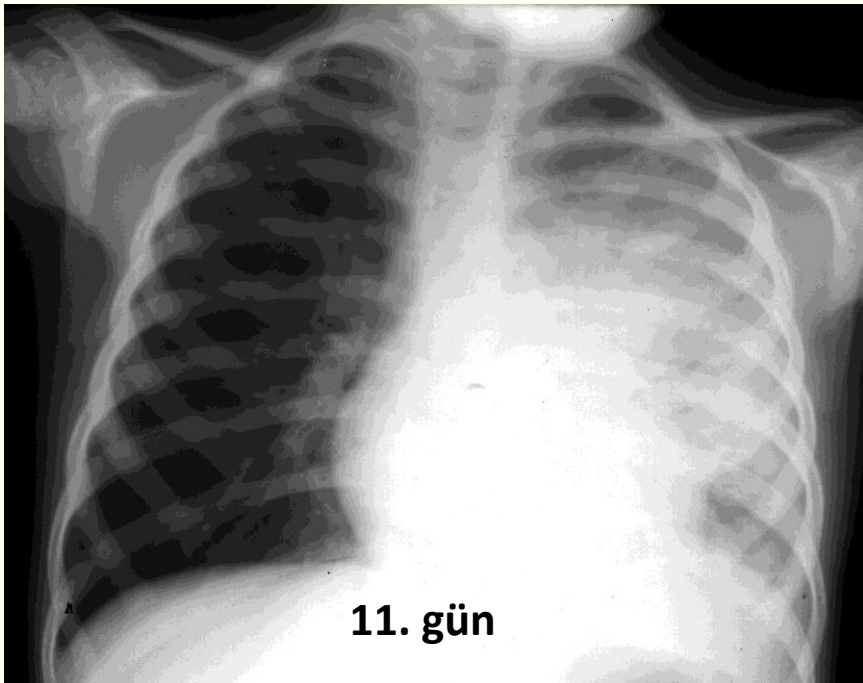

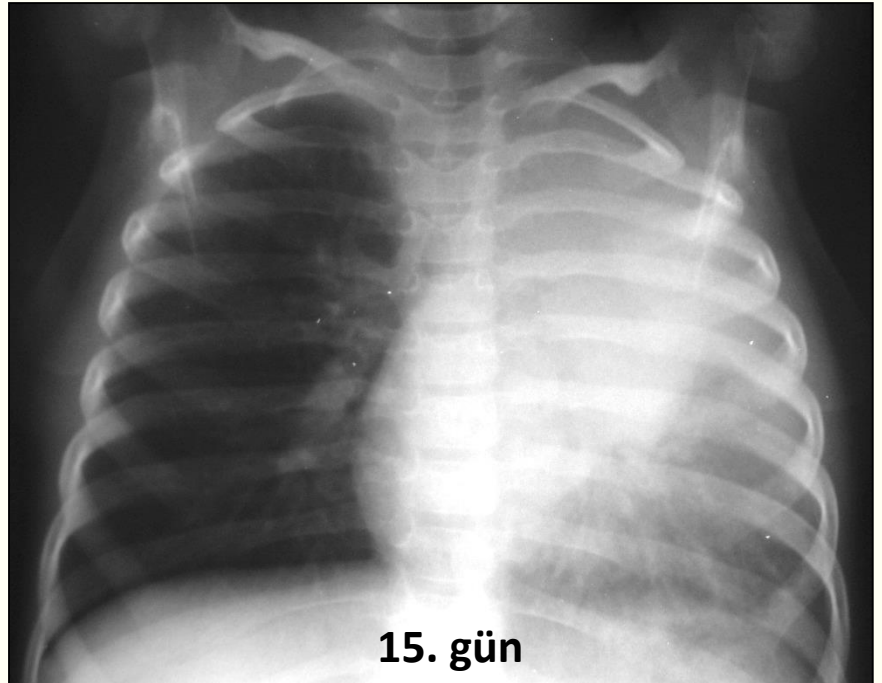

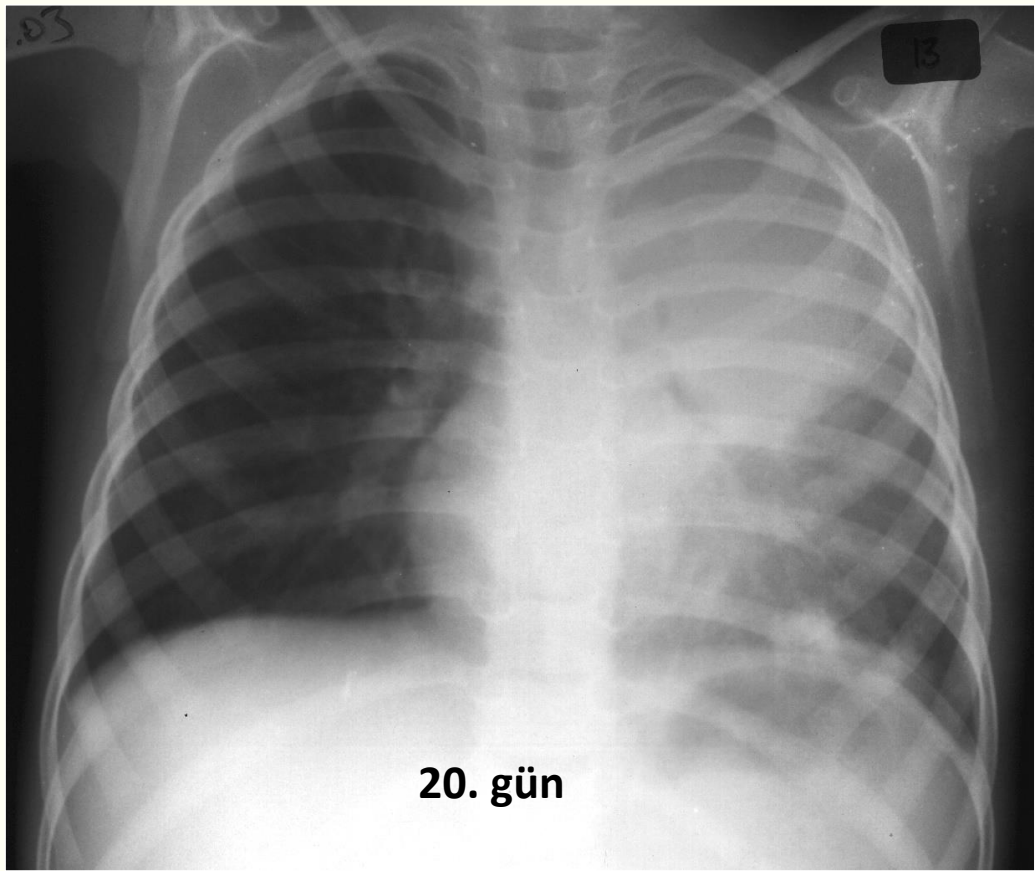

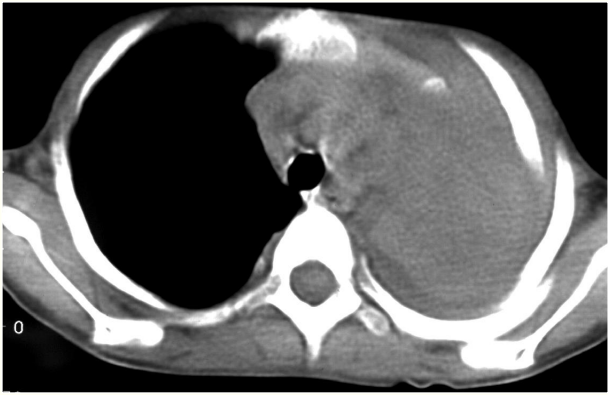

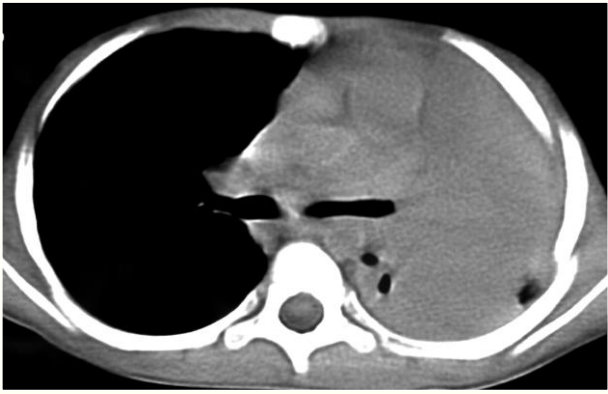

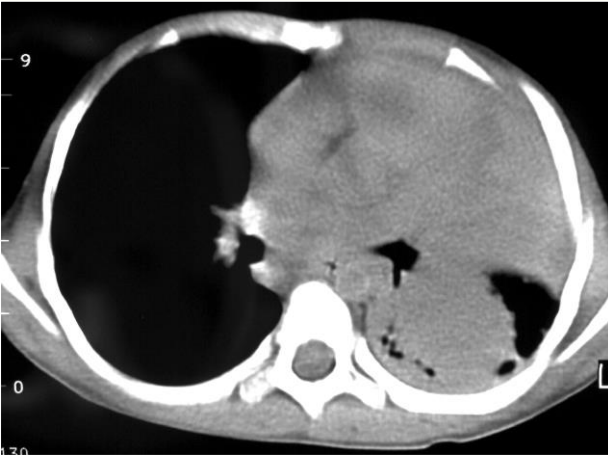

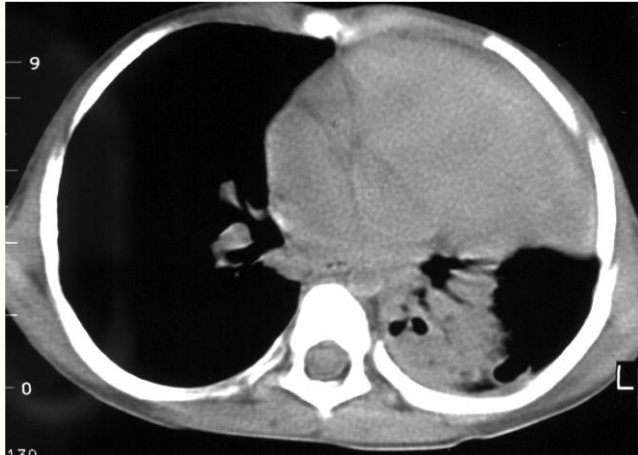

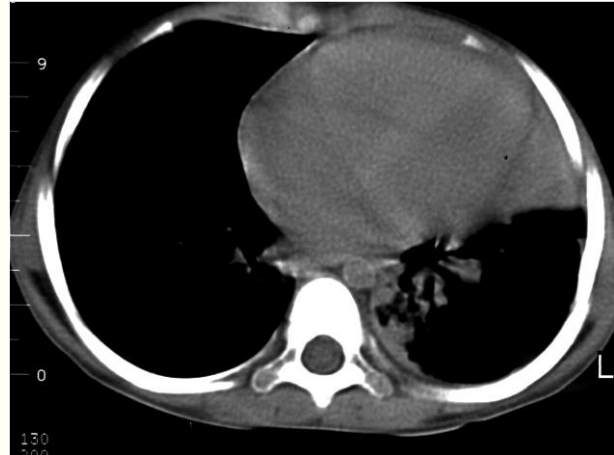

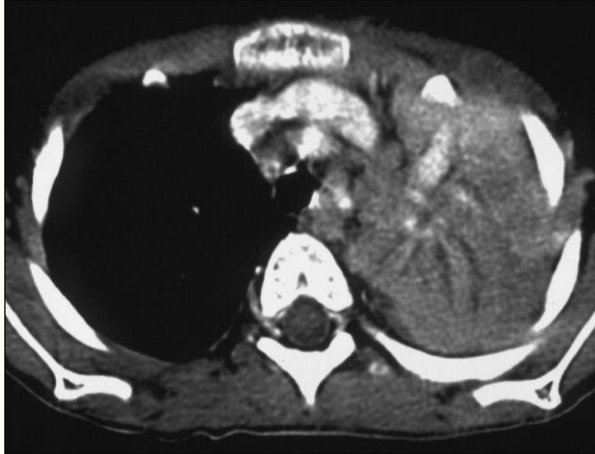

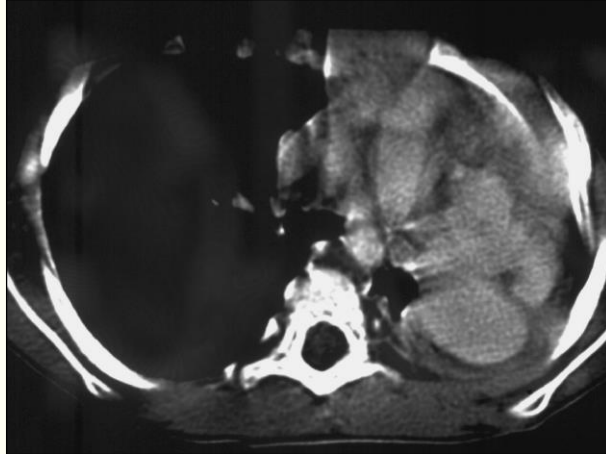

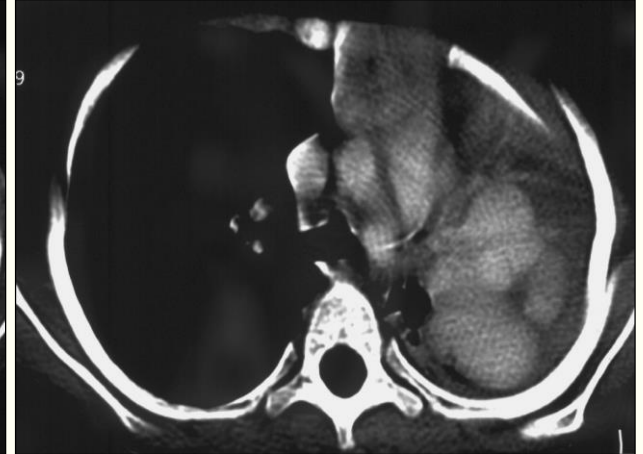

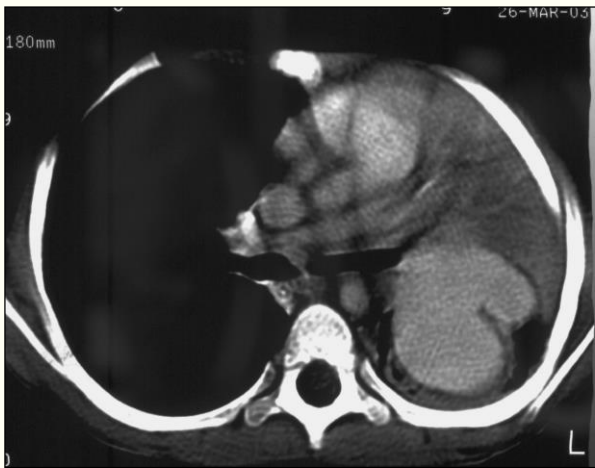

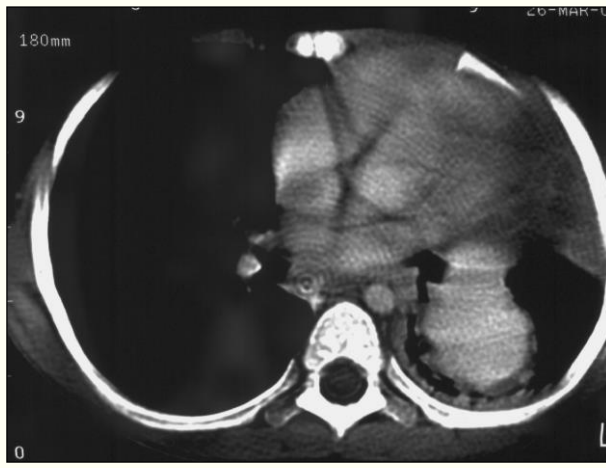

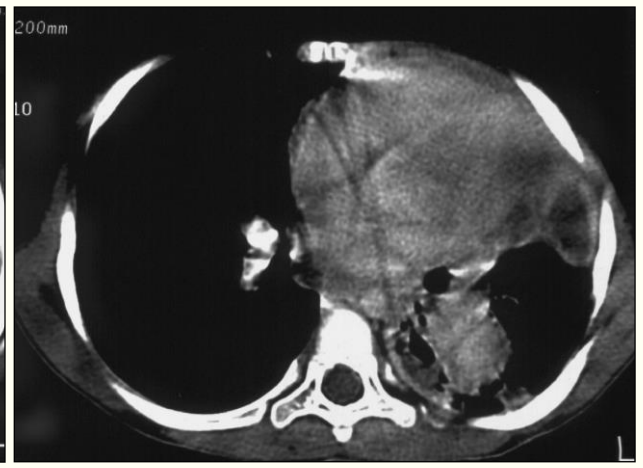

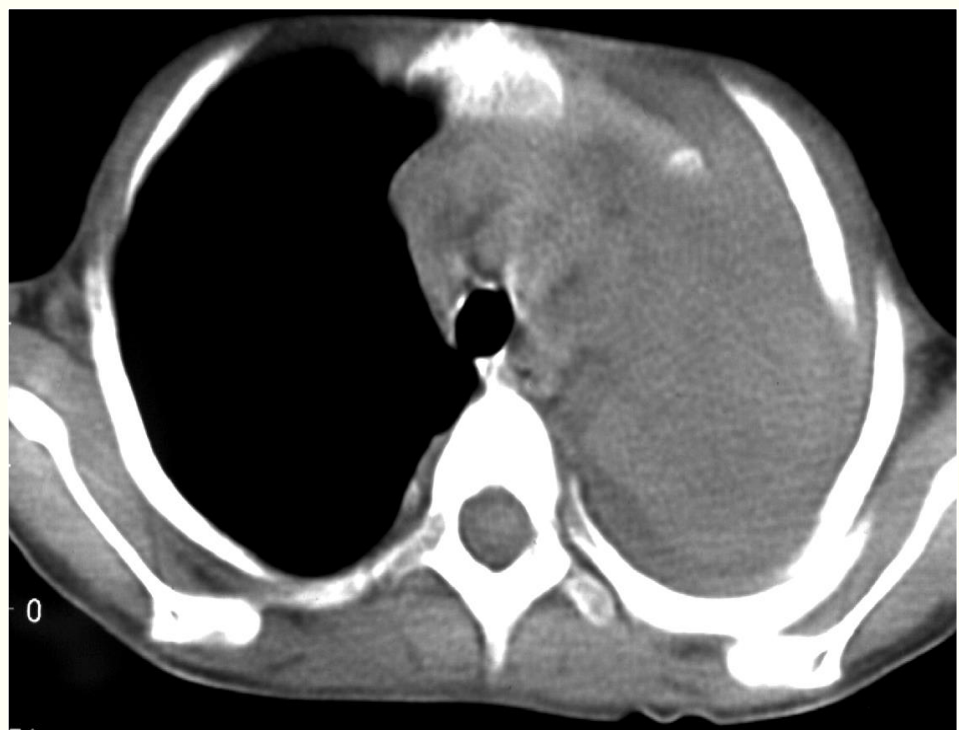

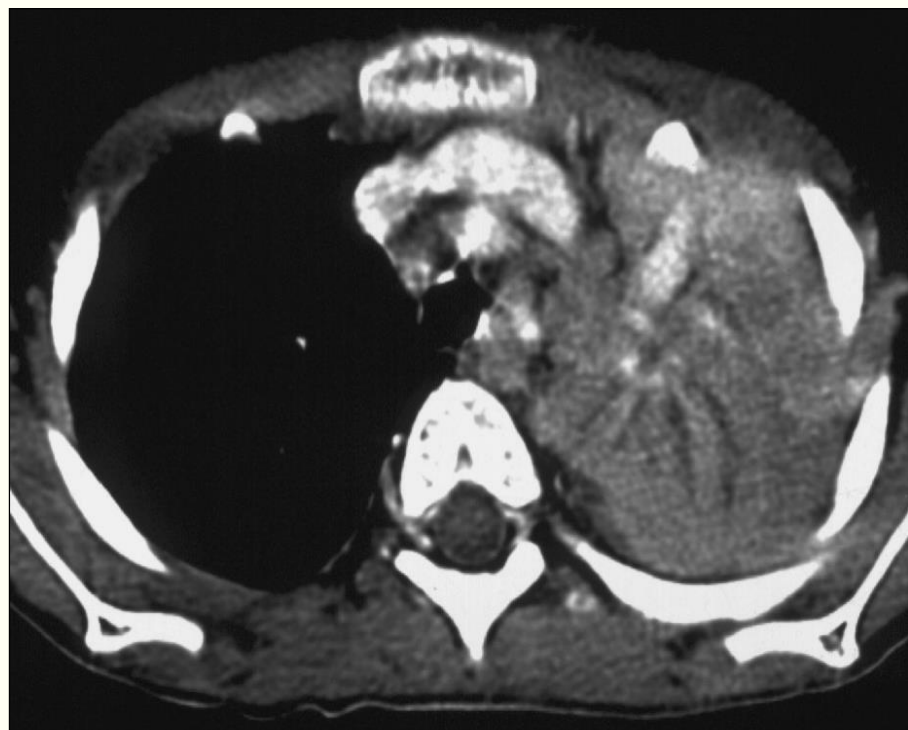

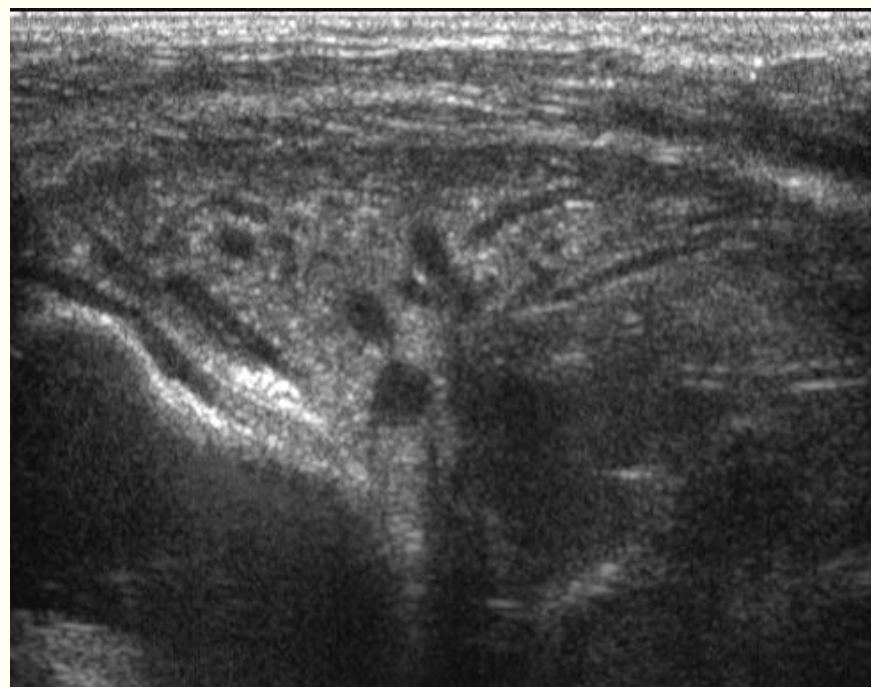

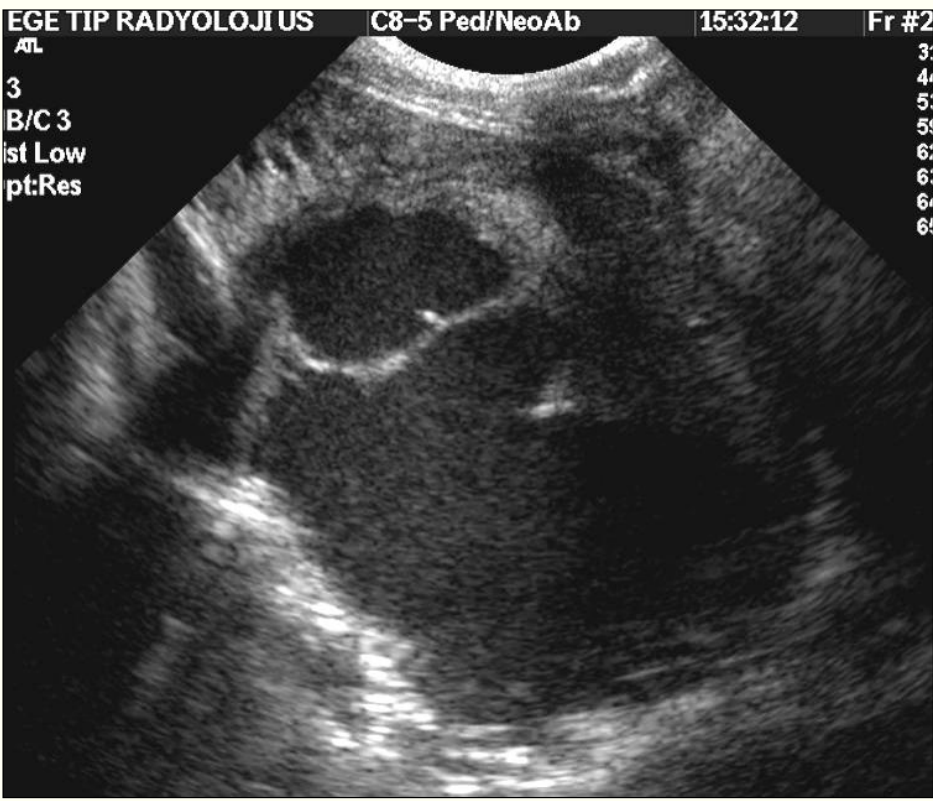

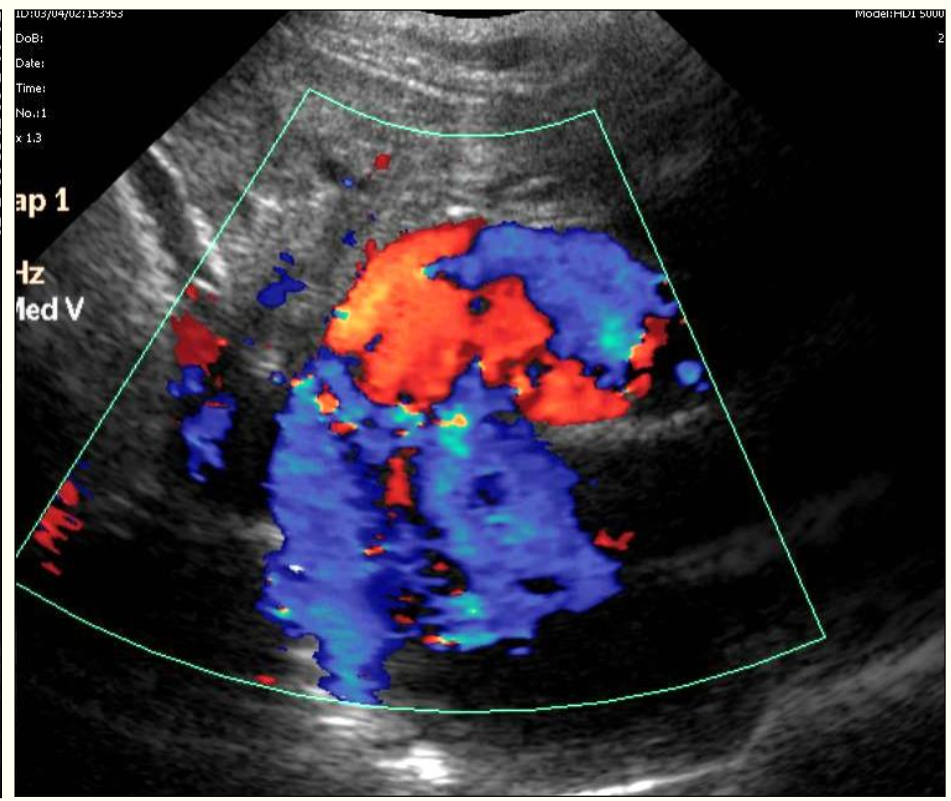

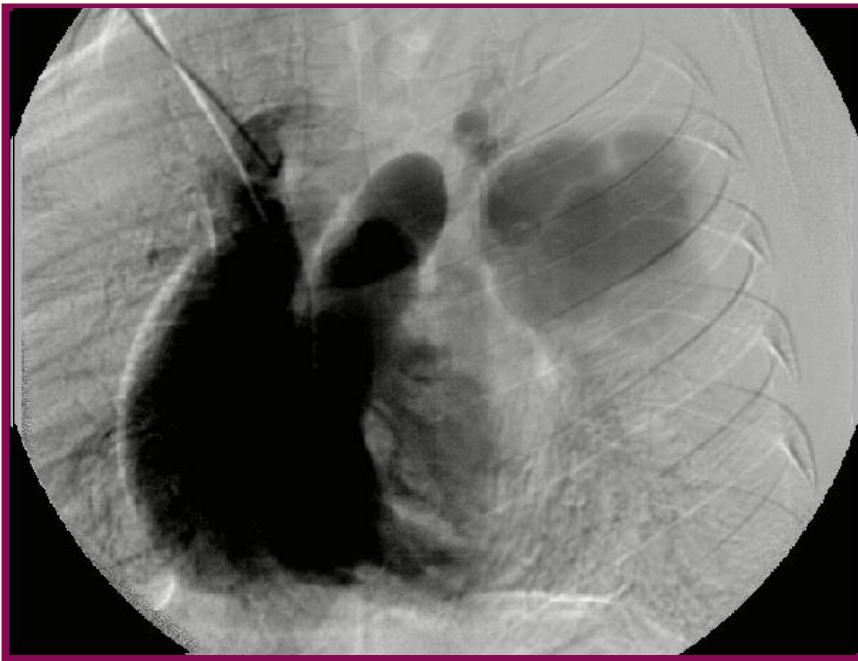

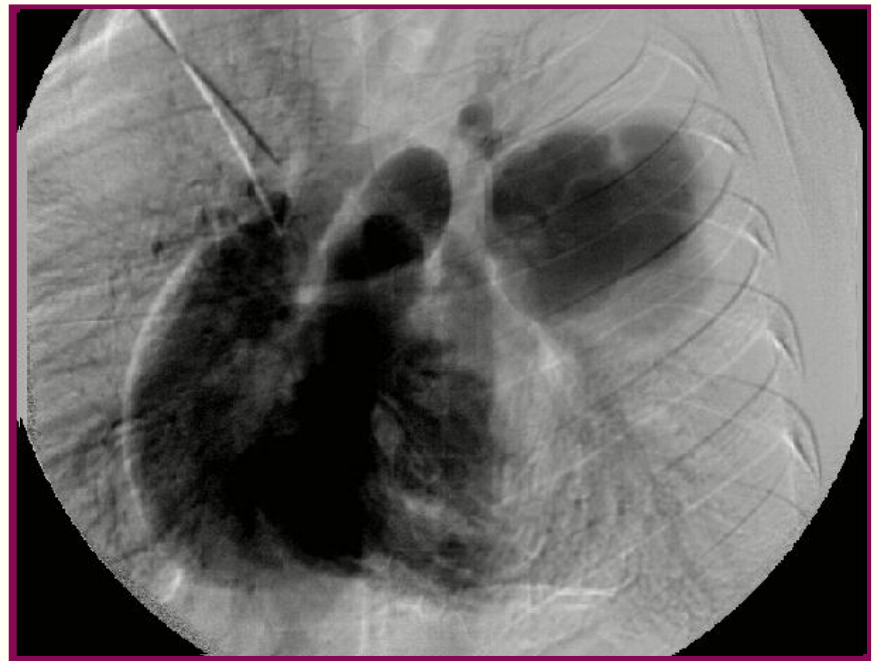

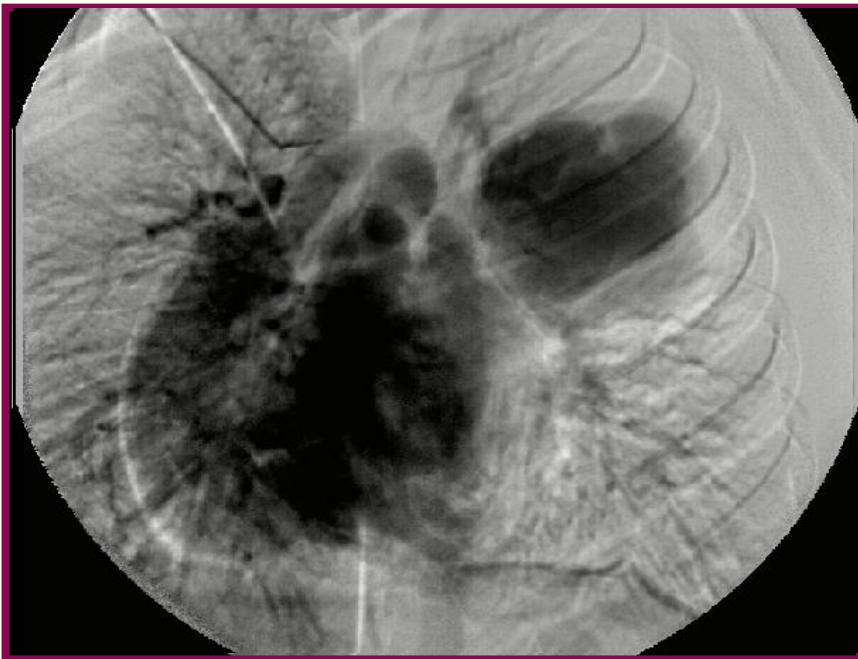

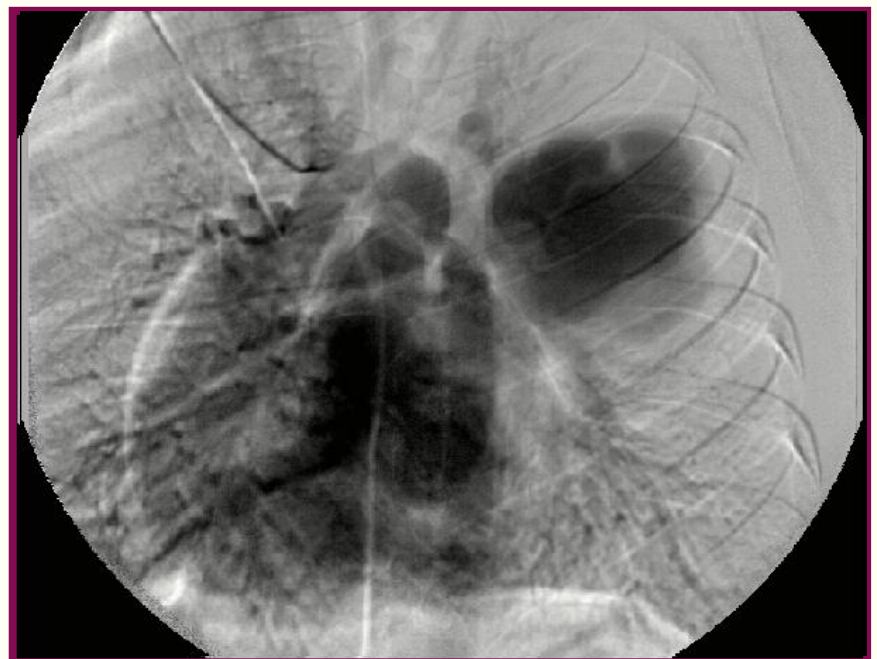

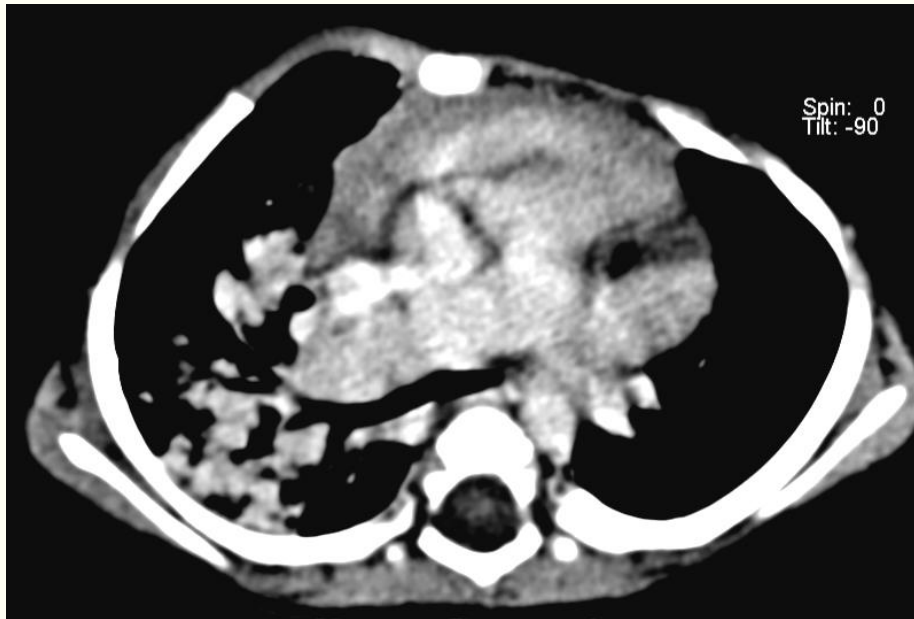

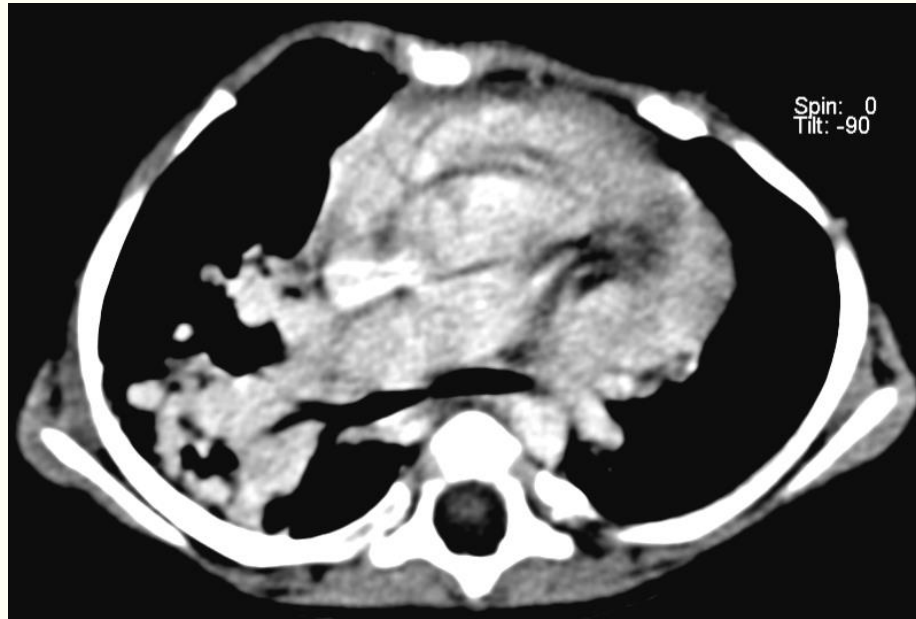

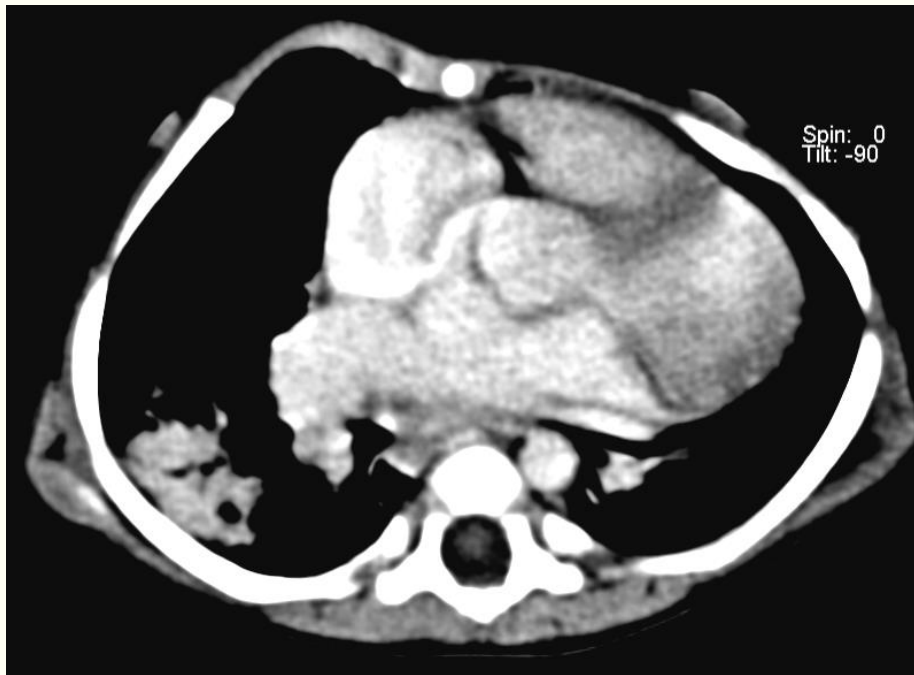

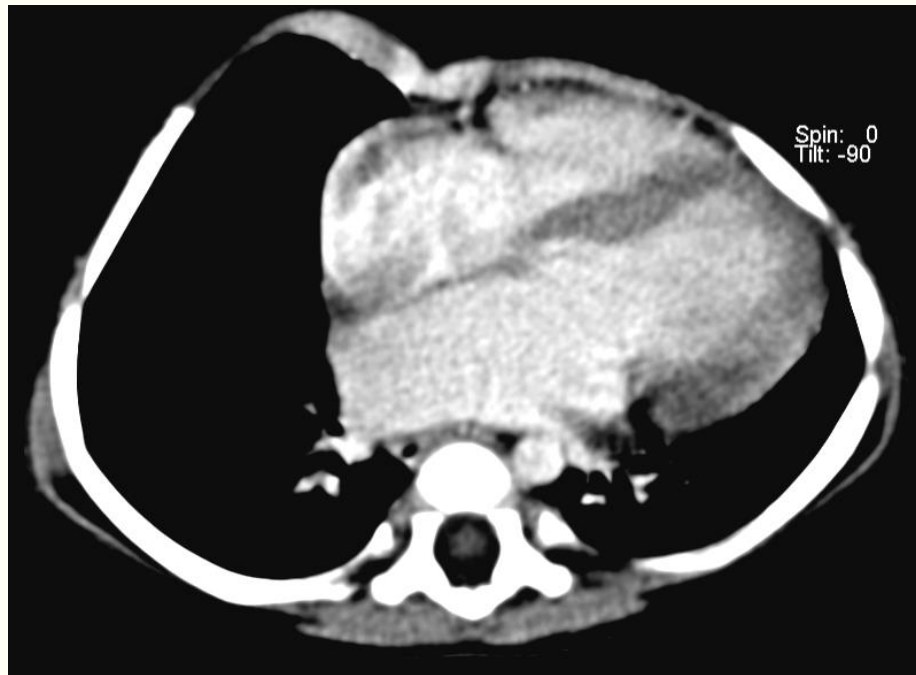

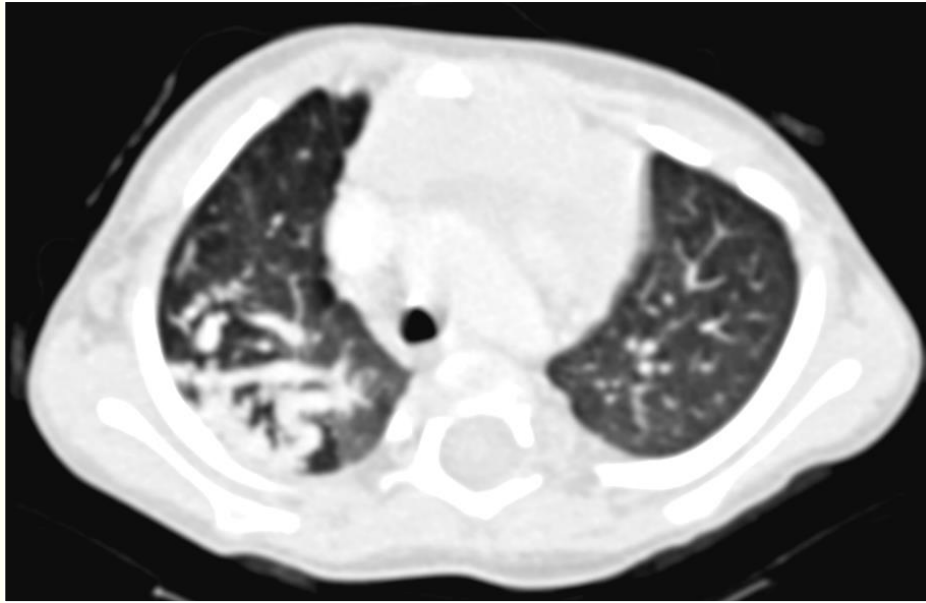

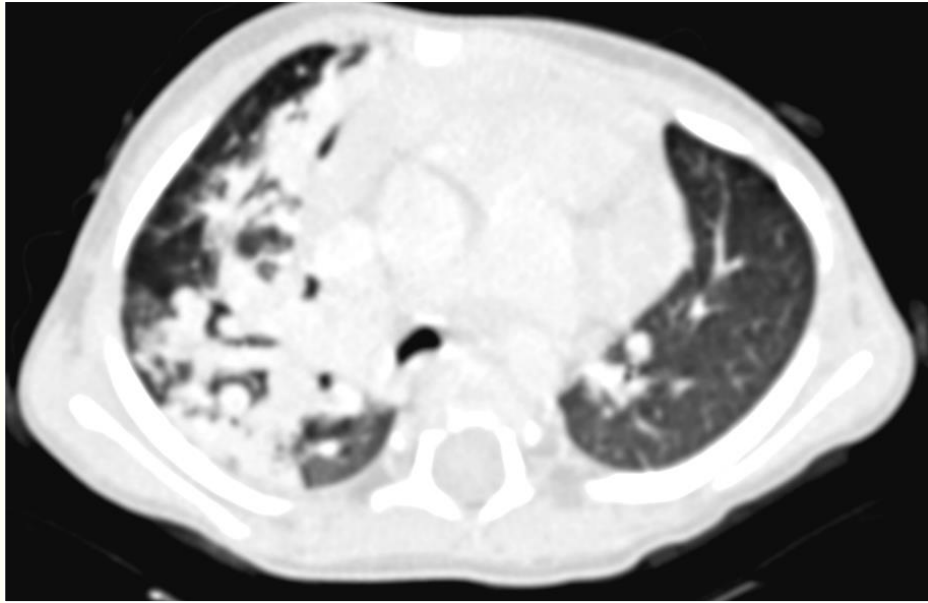

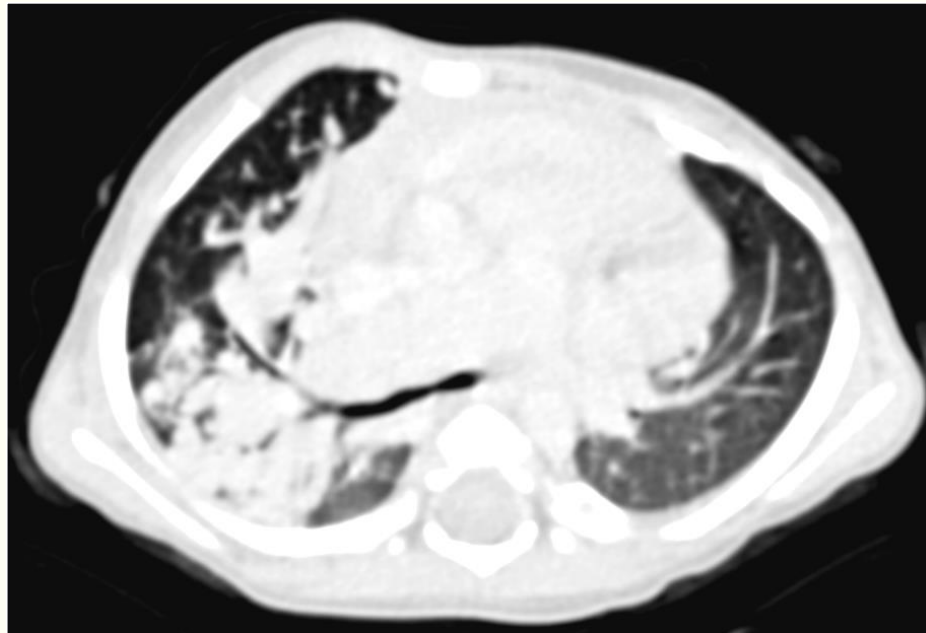

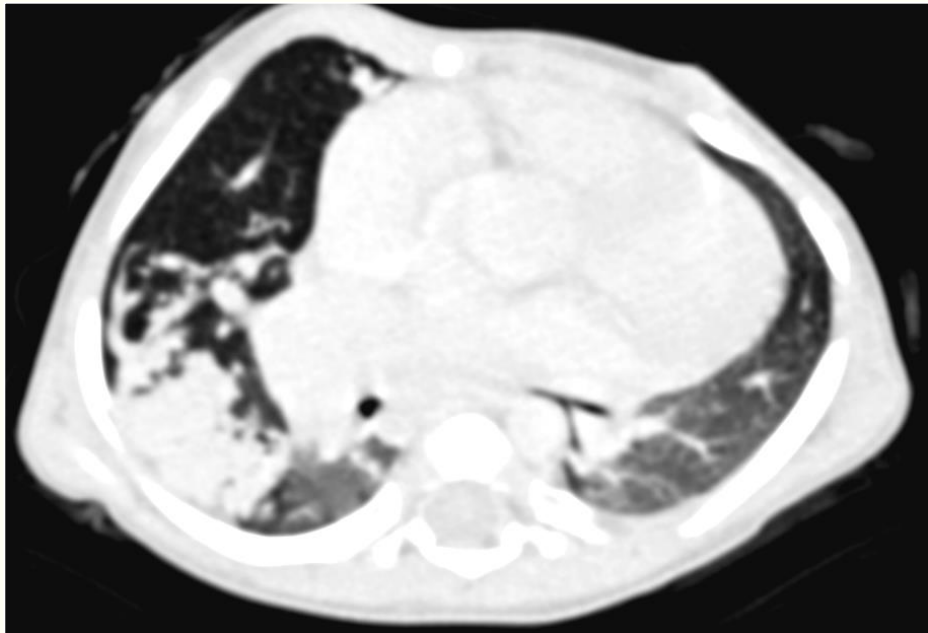

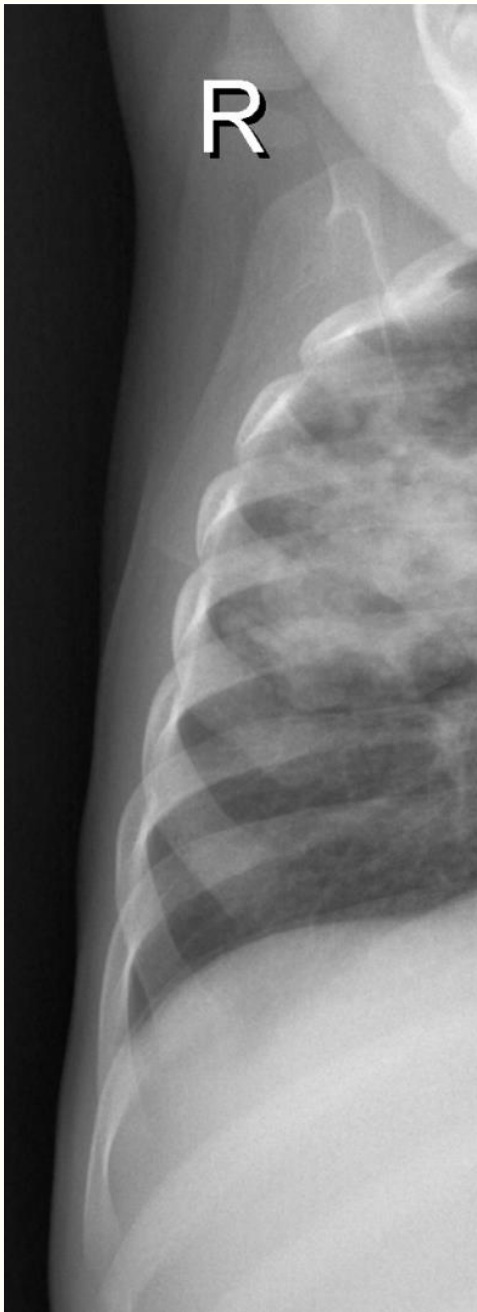

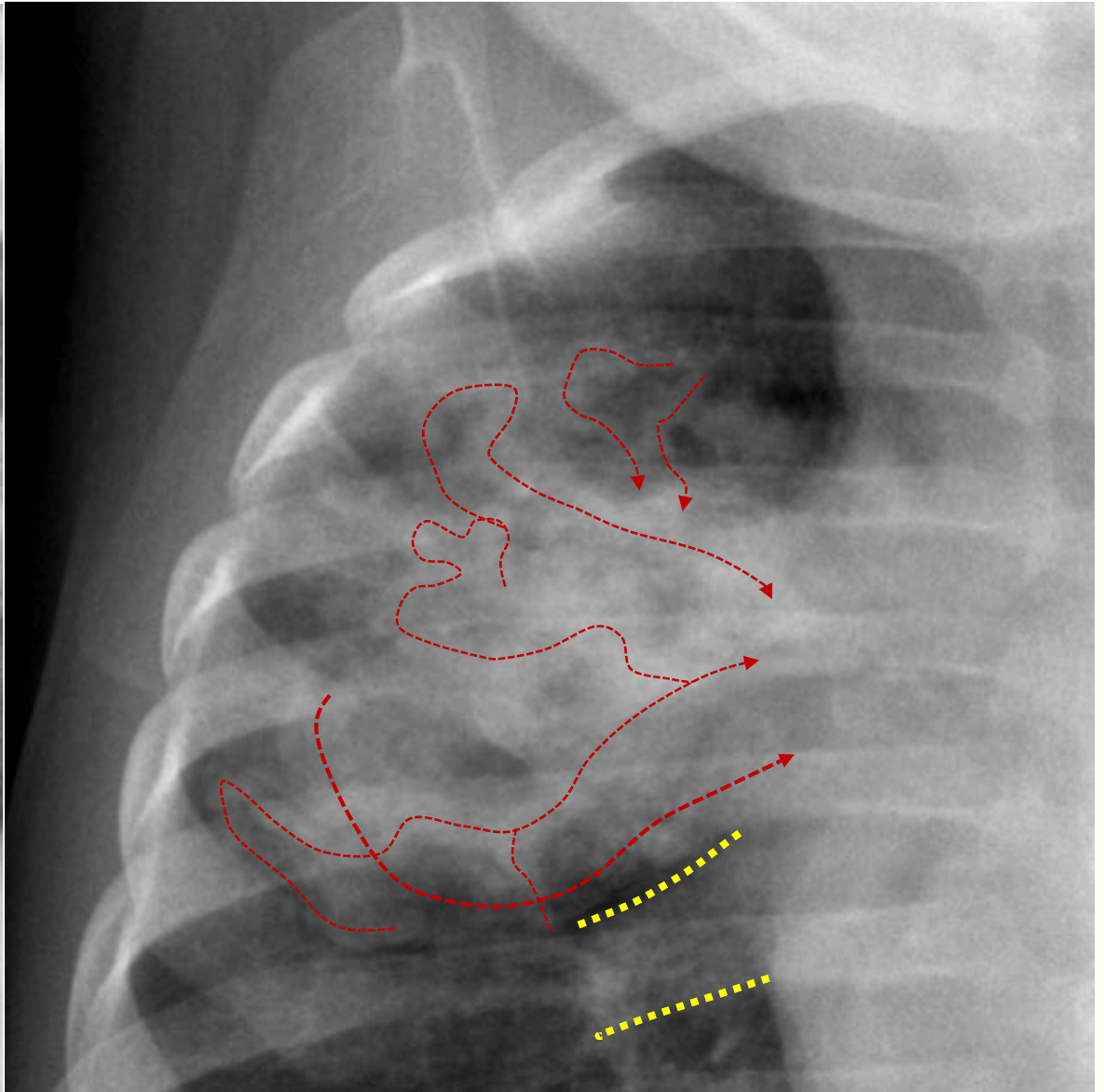

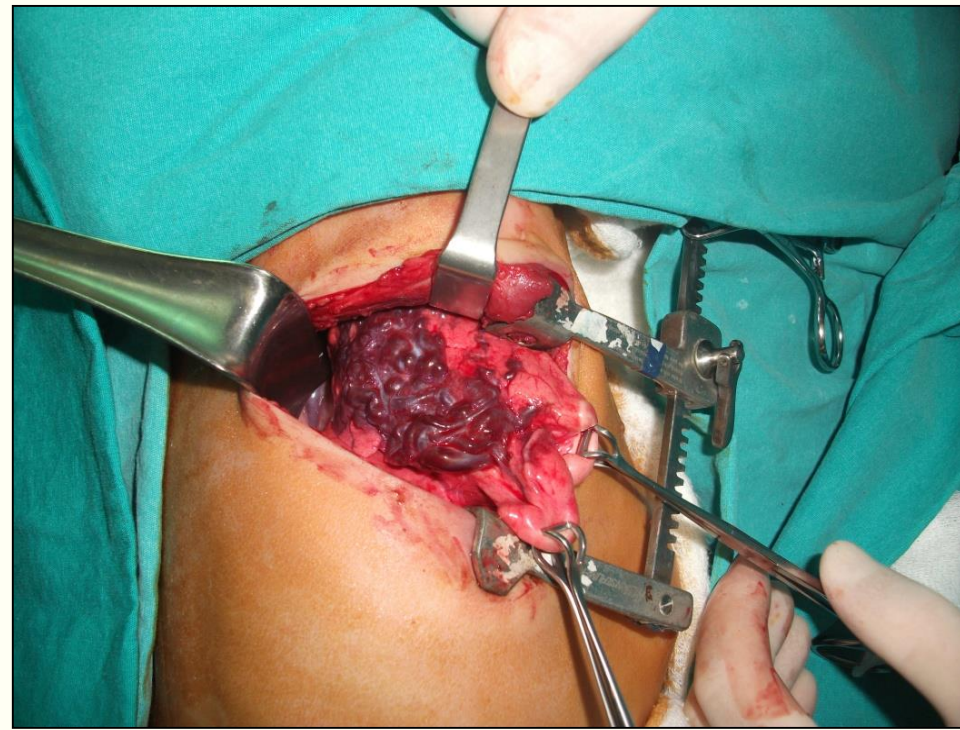

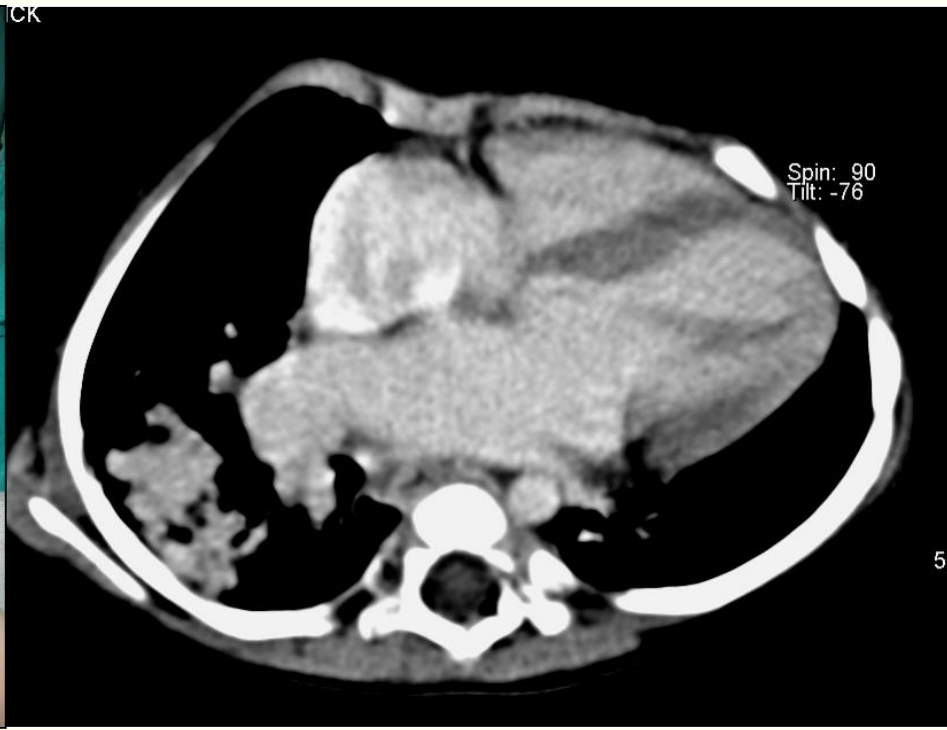

Sağ pulmoner arter dilatasyonu
Sağ pulmoner ven dilatasyonu
Sol atrium dilatasyonu
Sol ventrikül dilatasyonu
Serpanginöz yapılar içeren kitle

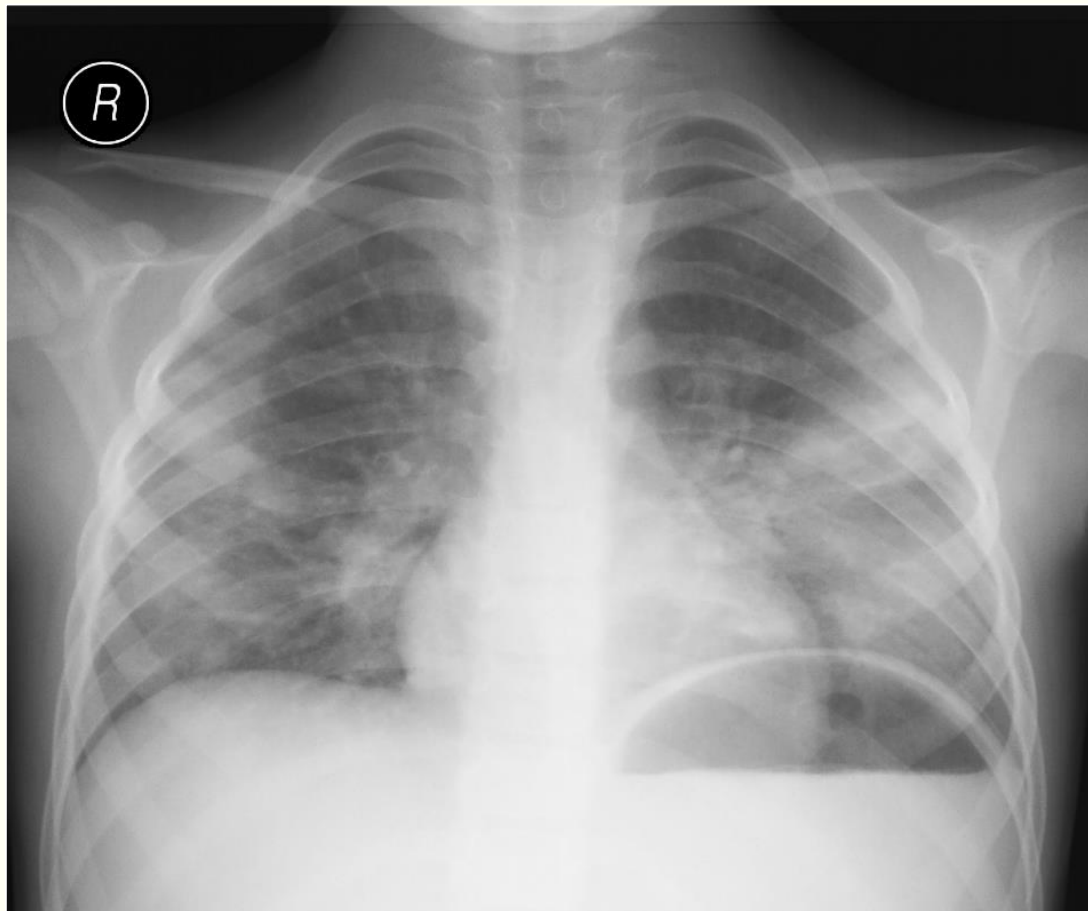

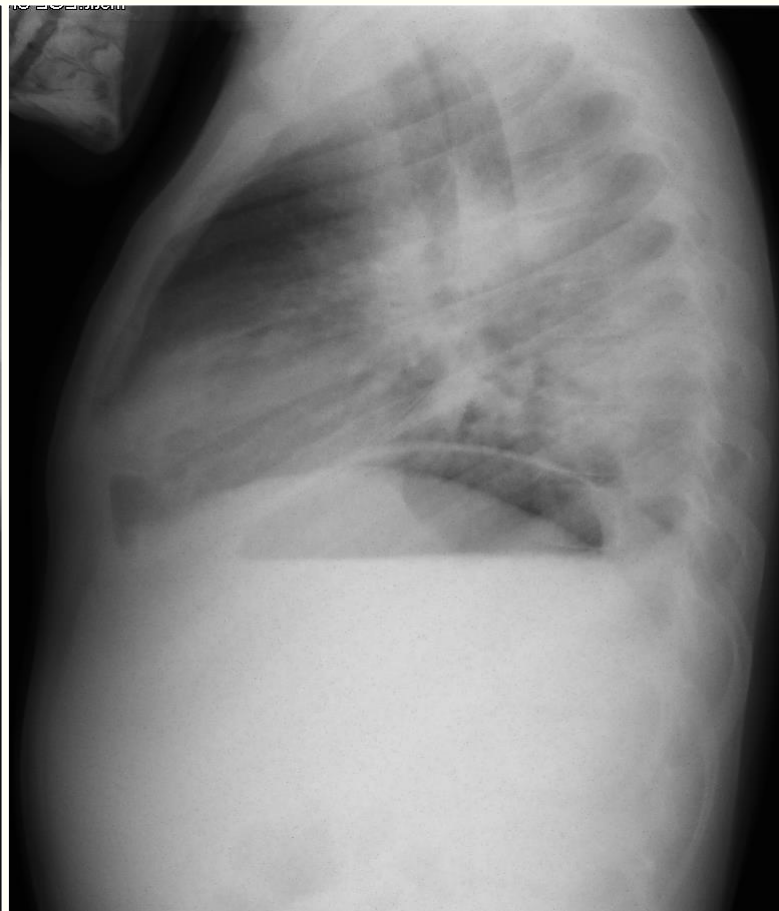

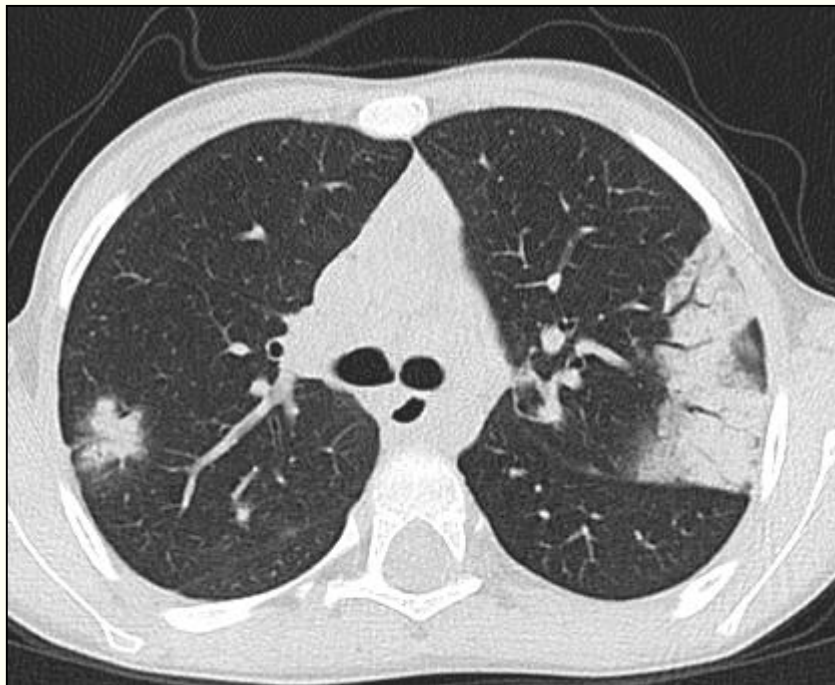

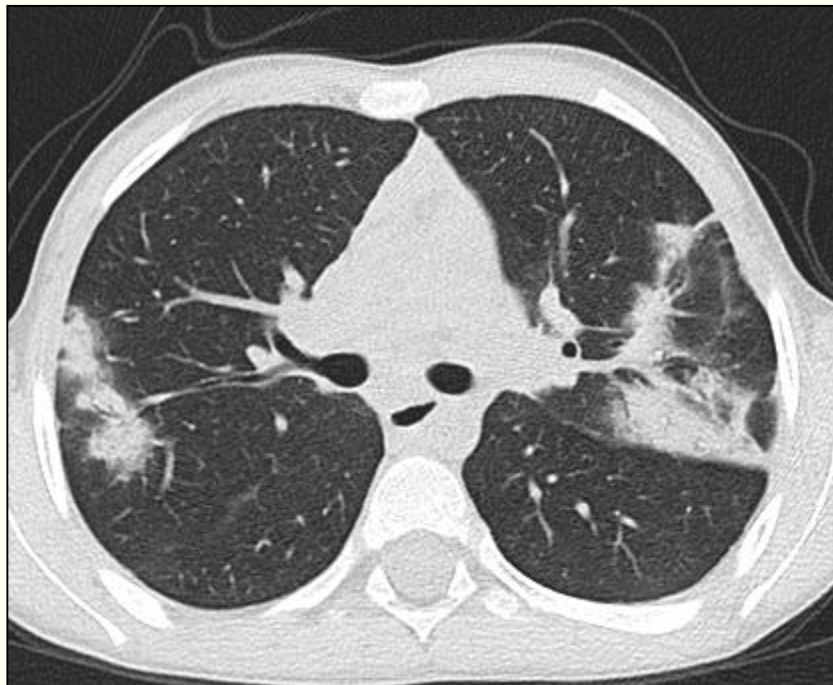

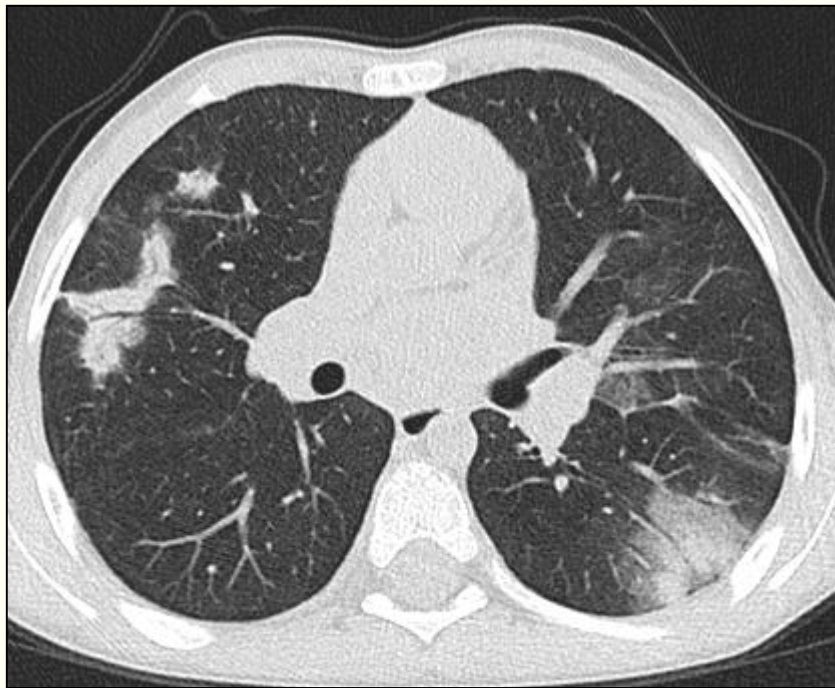

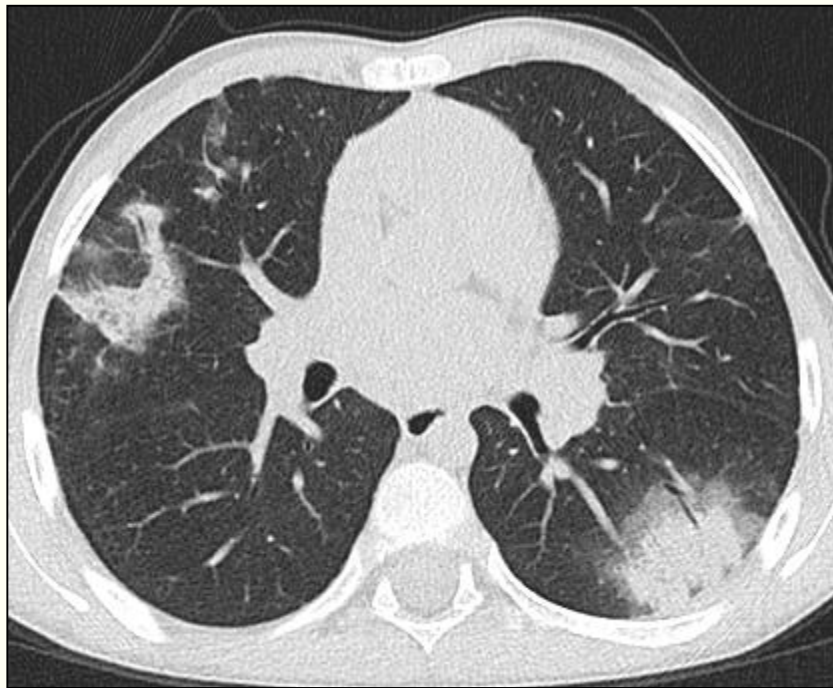

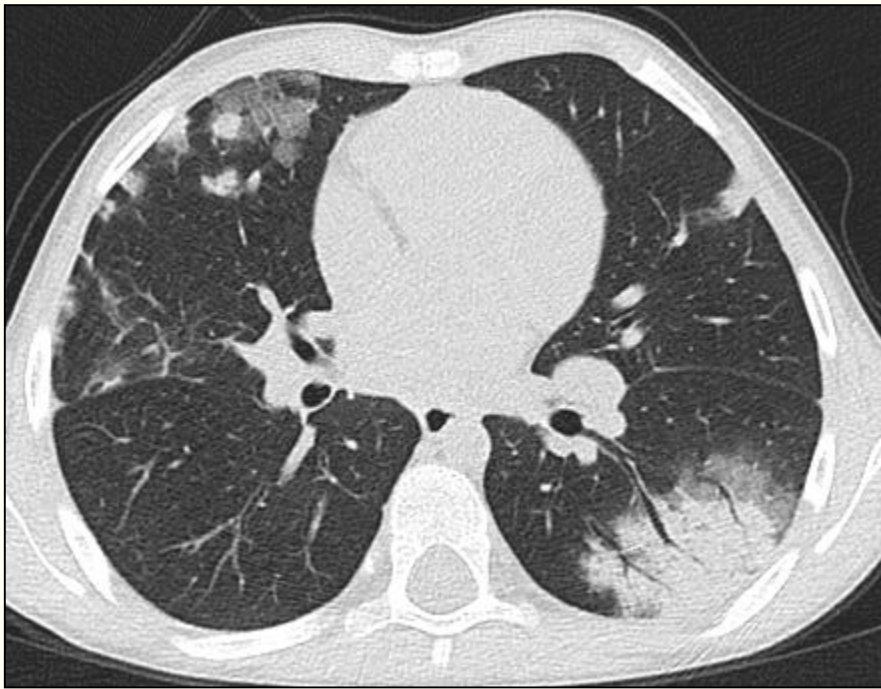

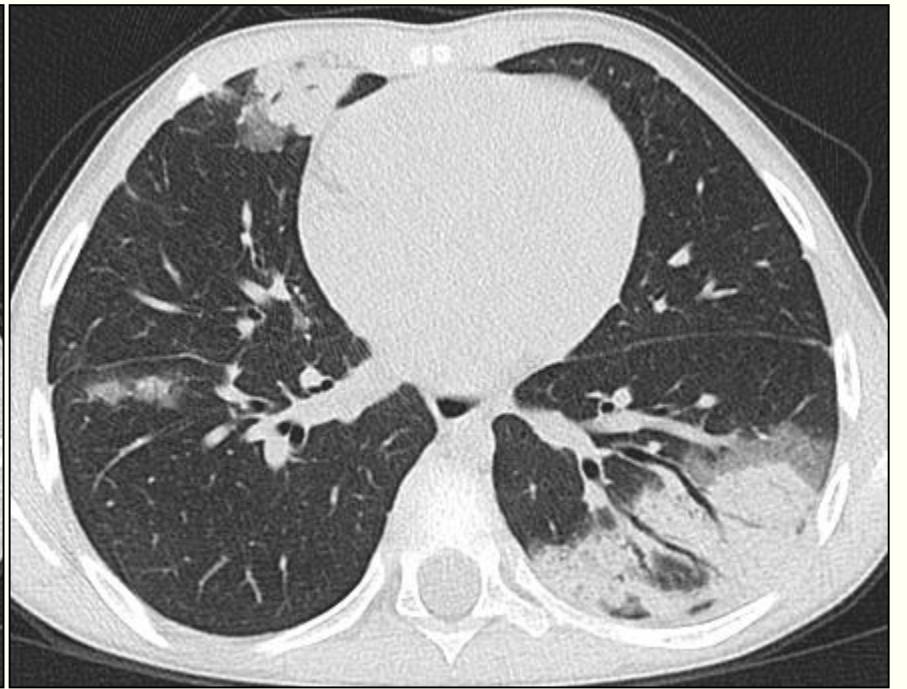

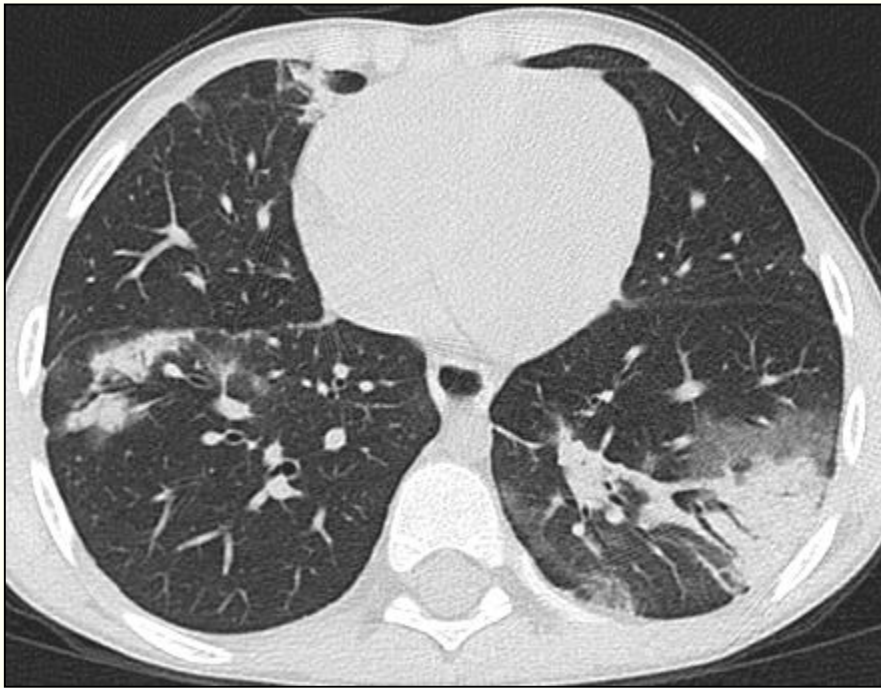

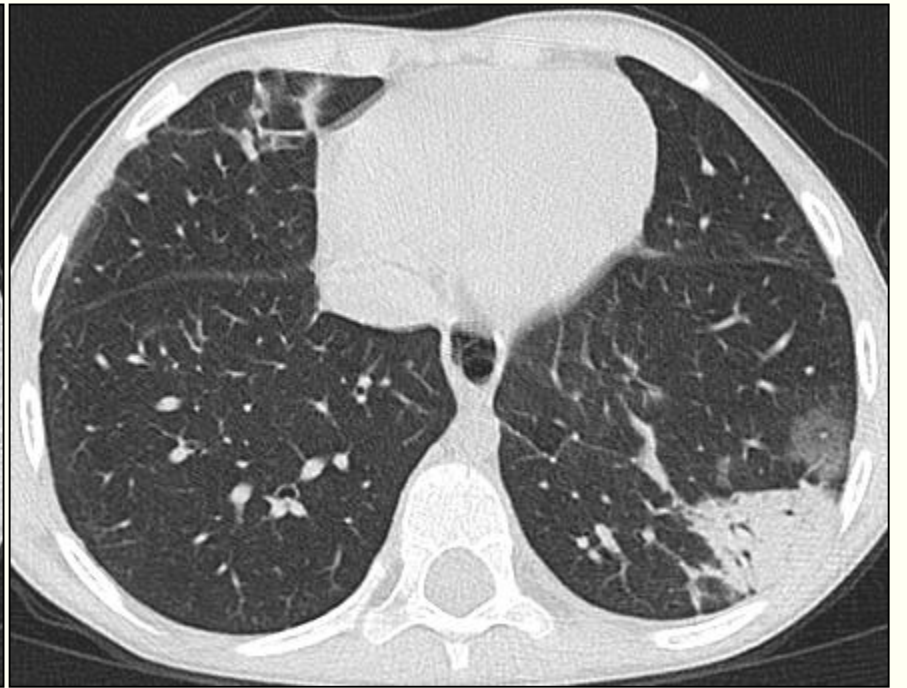

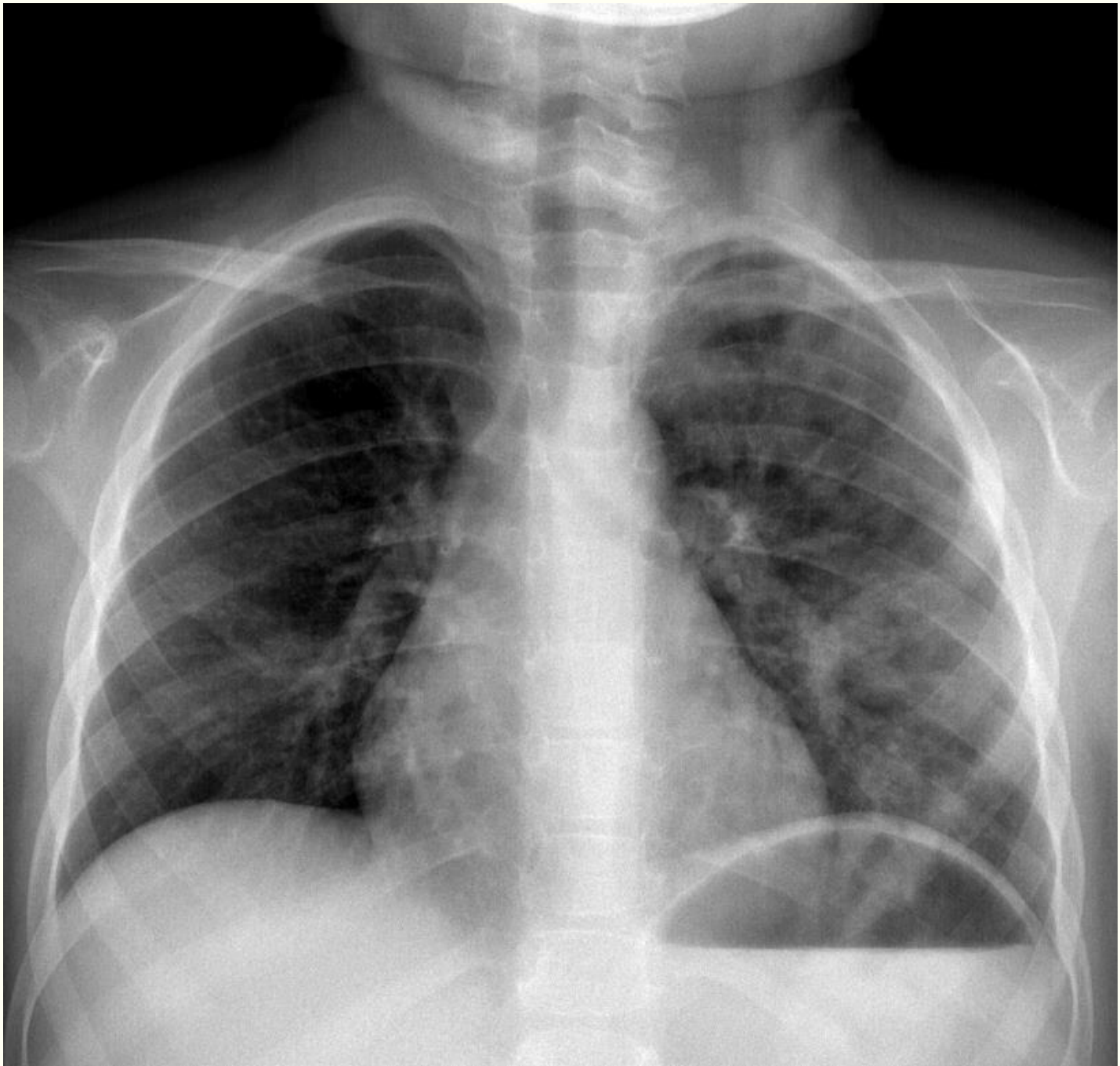

Instit: EGE
AcqDt: 12.08.2016
AcqTm: 14:52:40
SpatRes: 0.0
Model: SIEMENS FD-X

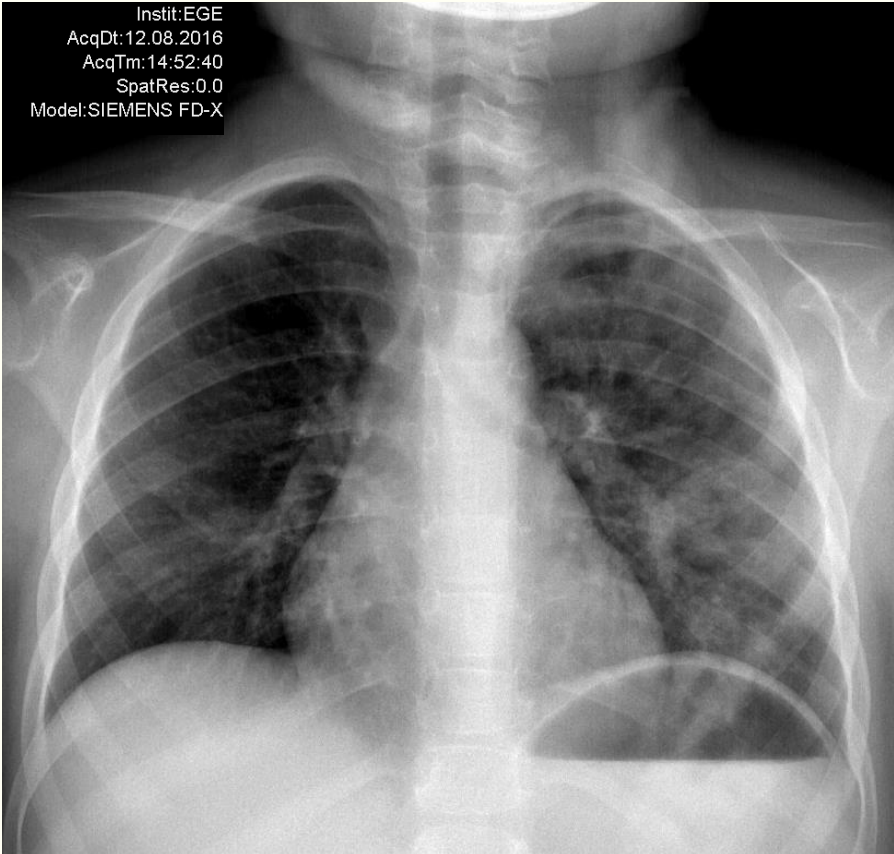

Instit: EGE
AcqDt: 12.08.2016
AcqTm: 14:52:40
SpatRes: 0.0
Model: SIEMENS FD-X

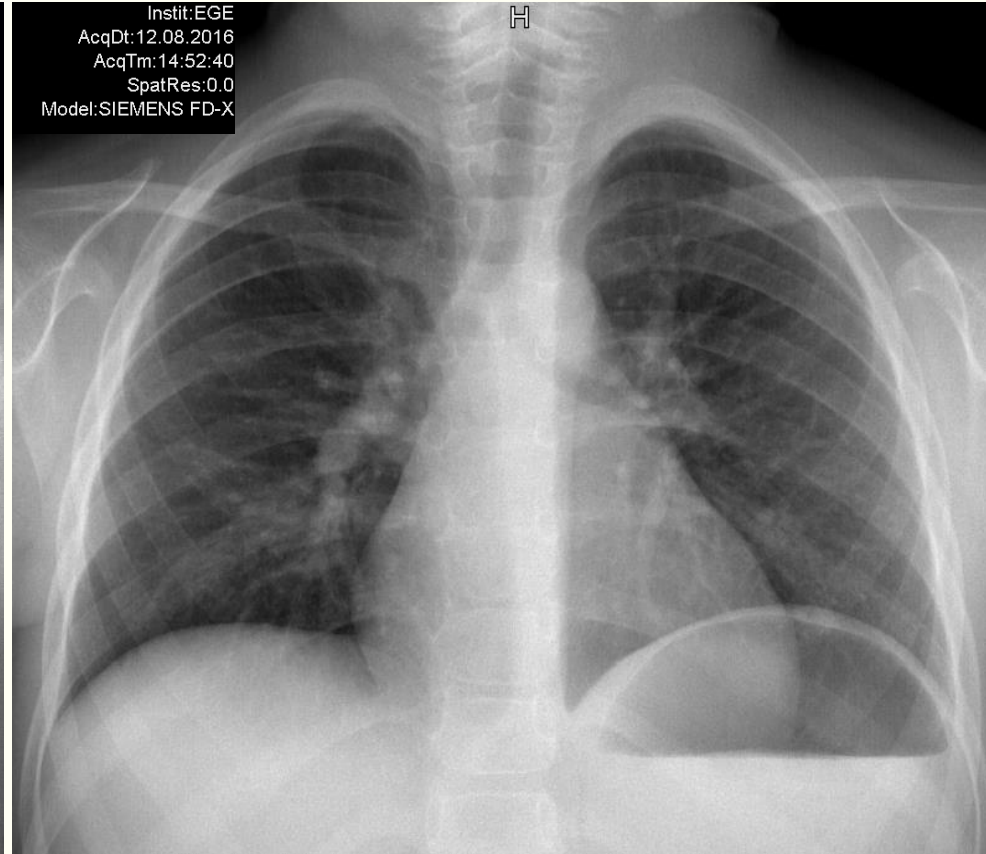

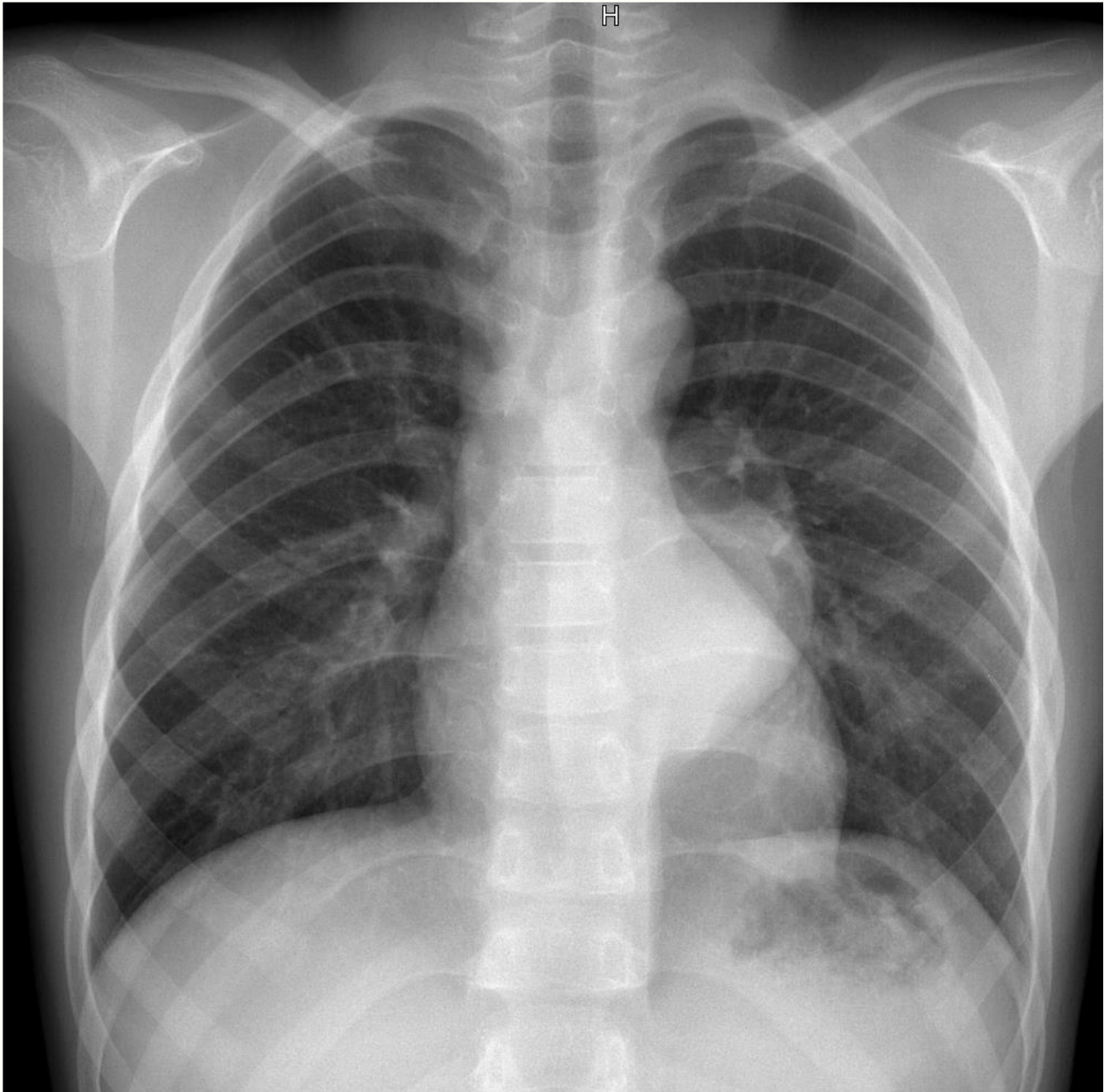

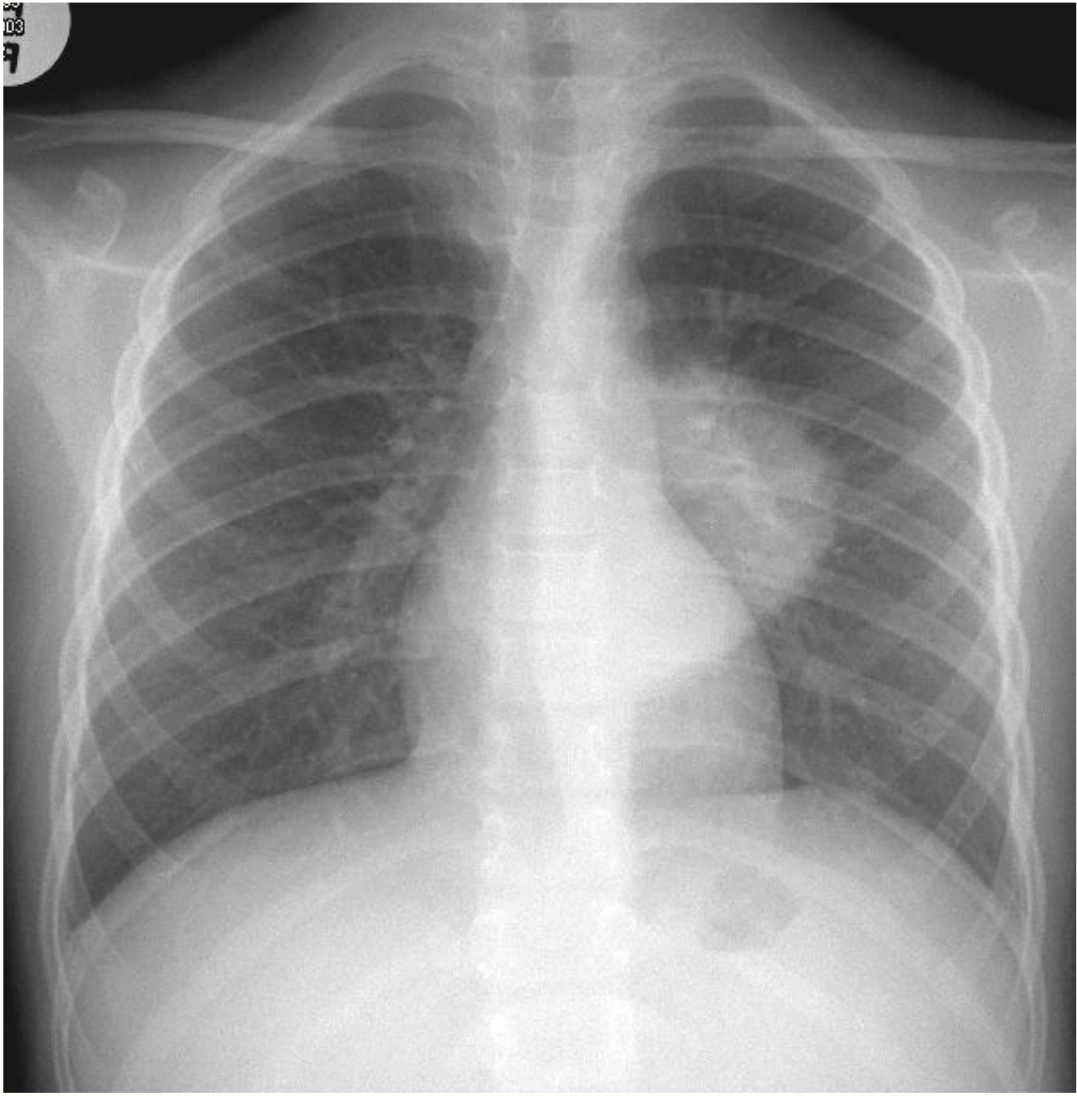

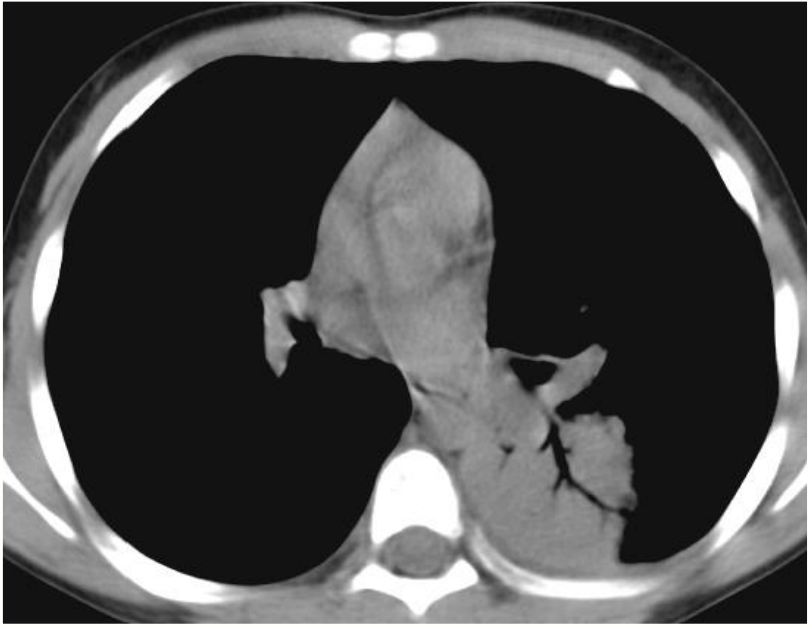

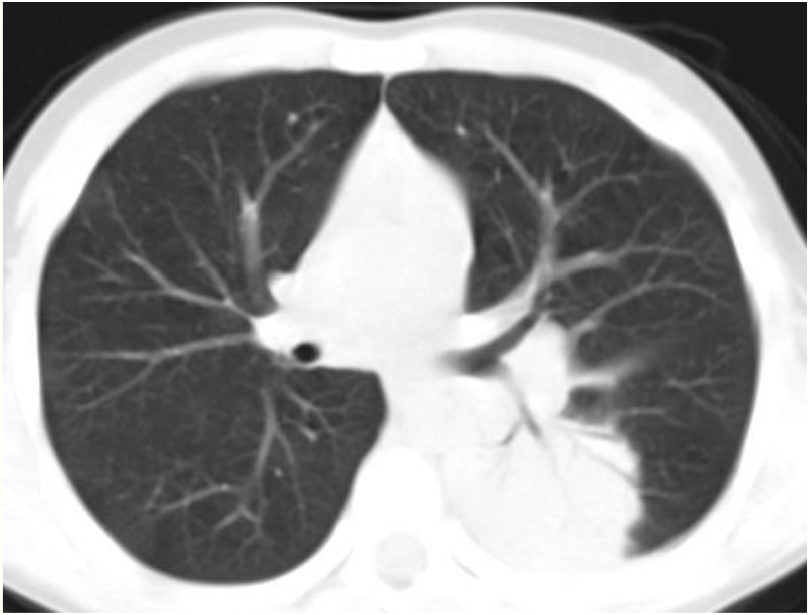

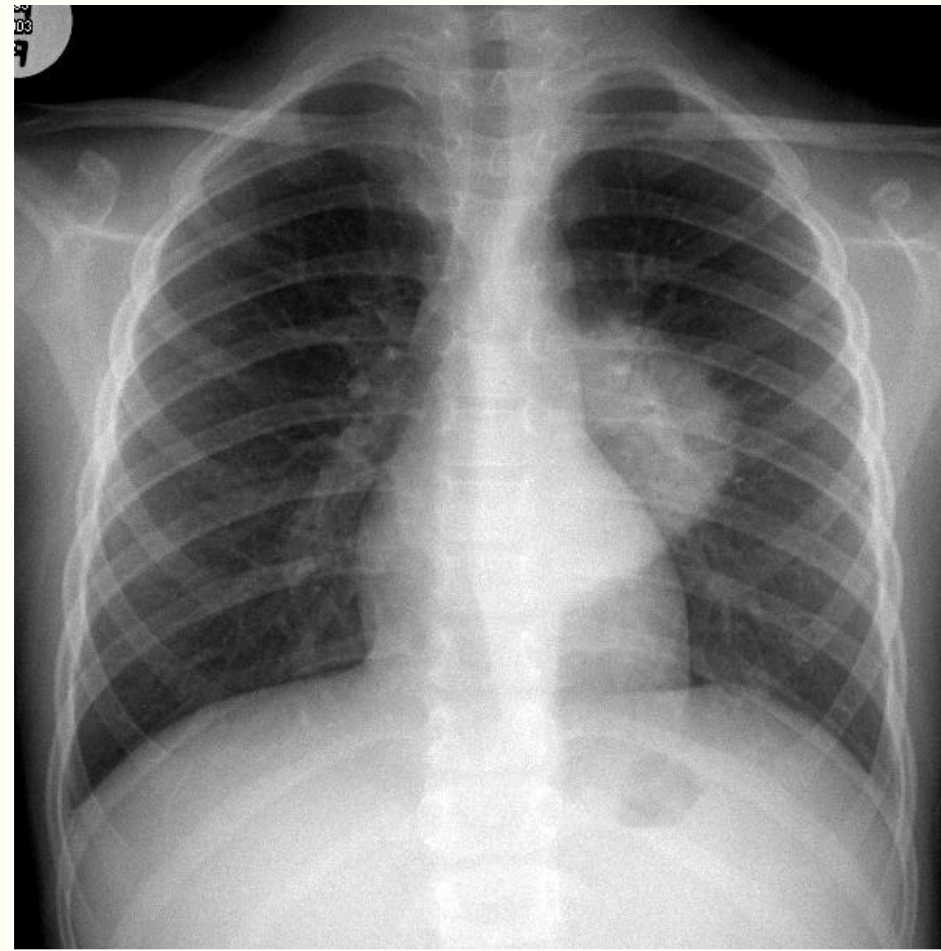

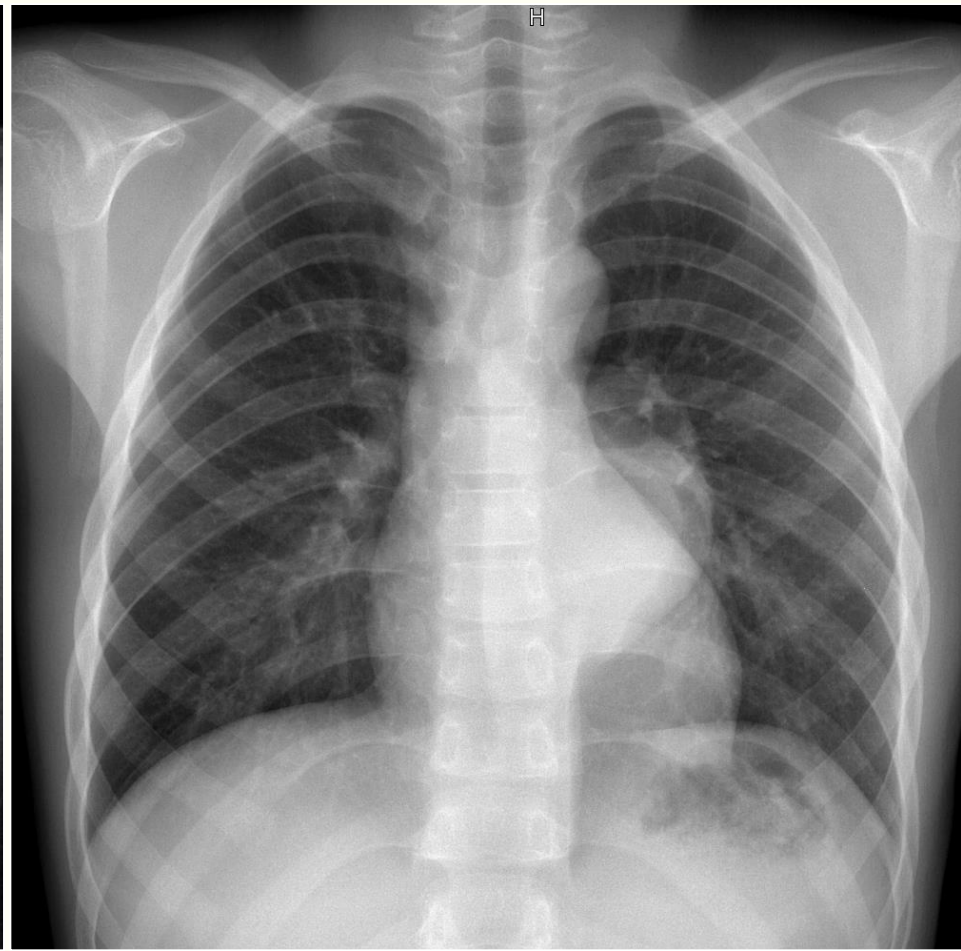

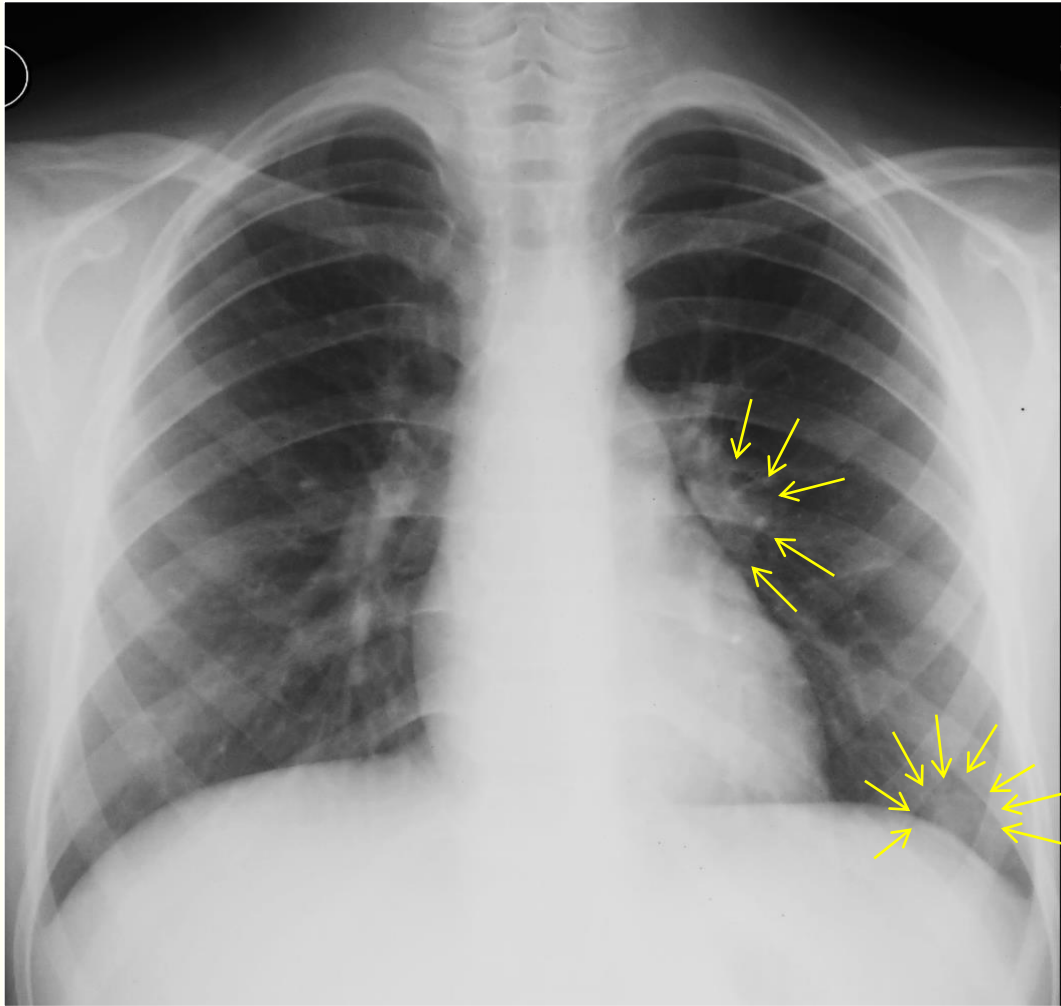

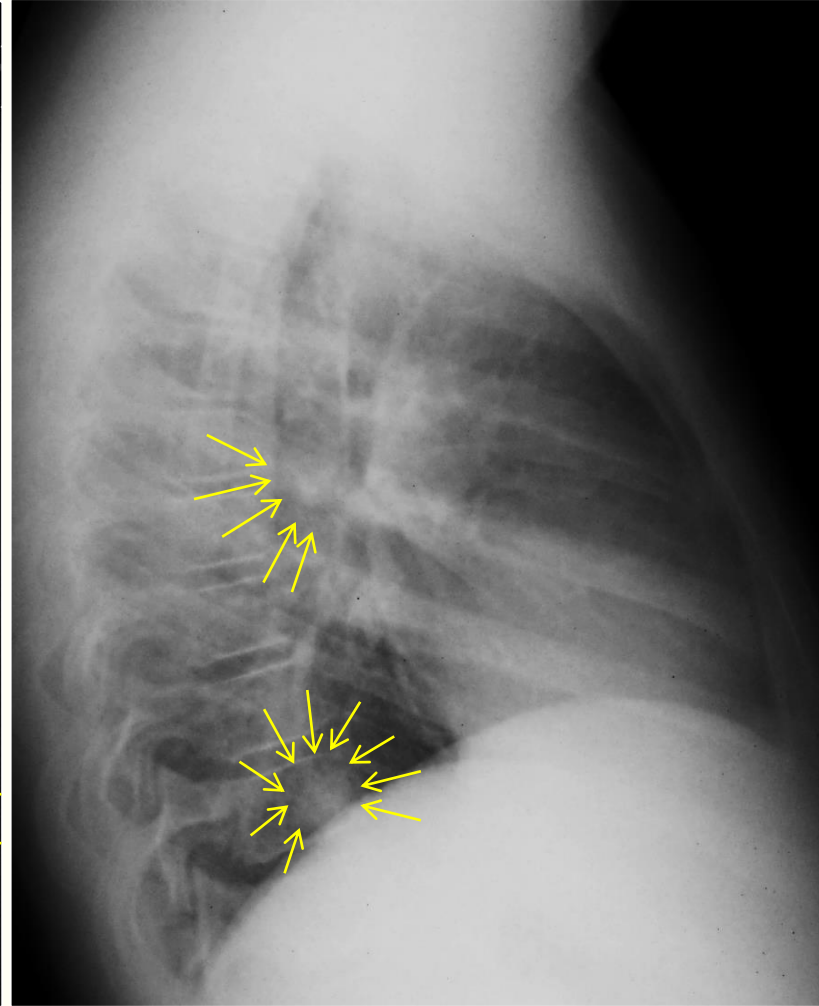

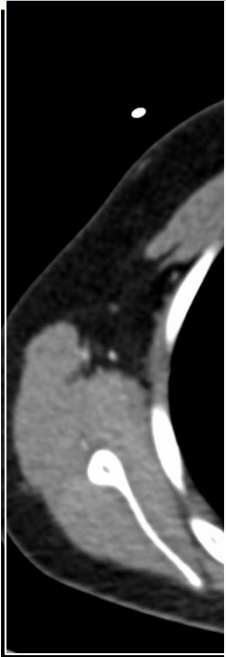

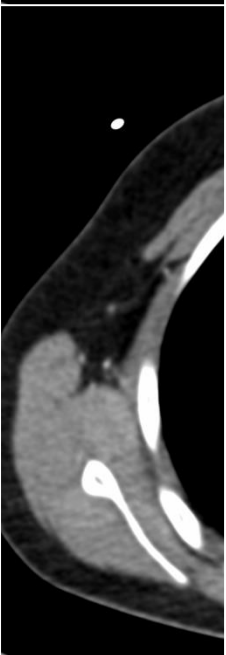

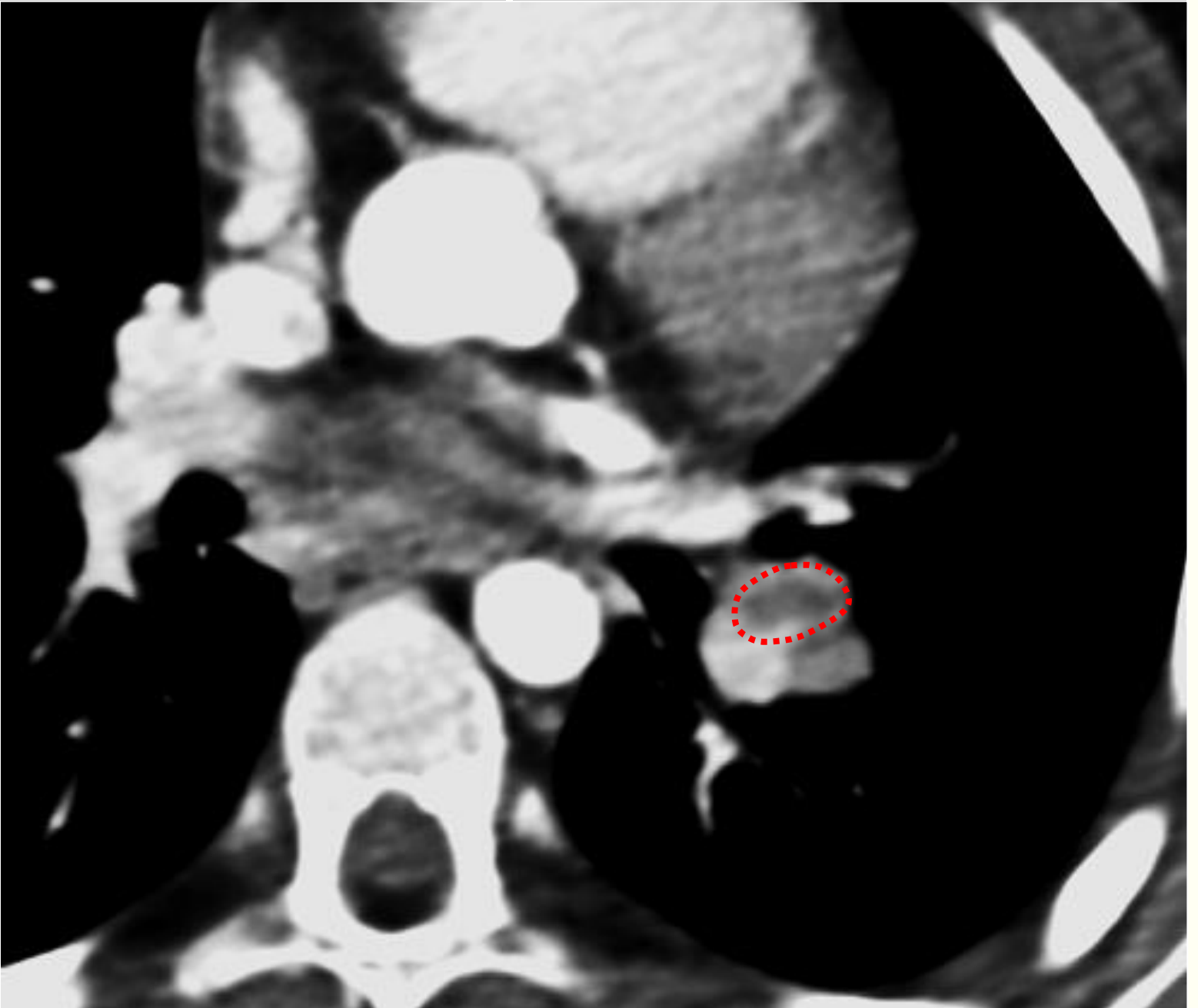

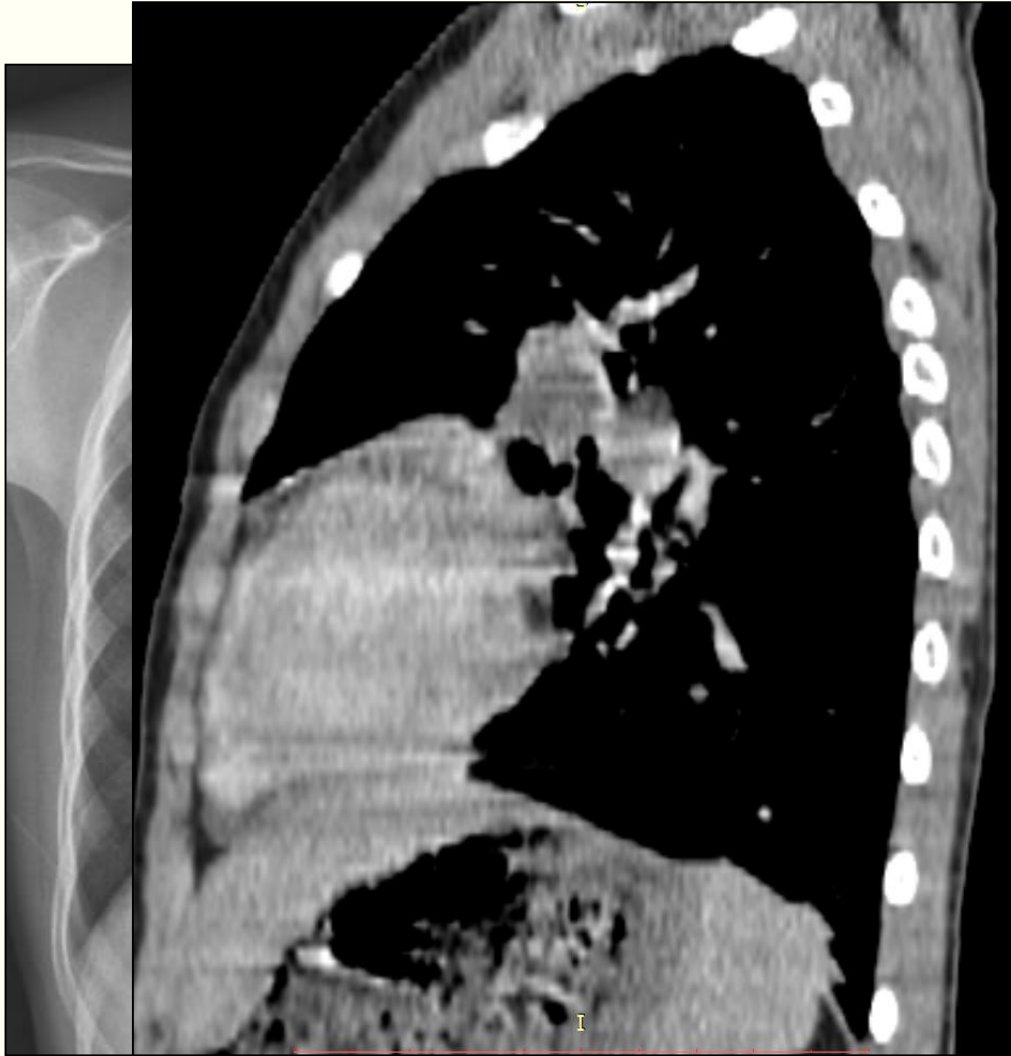

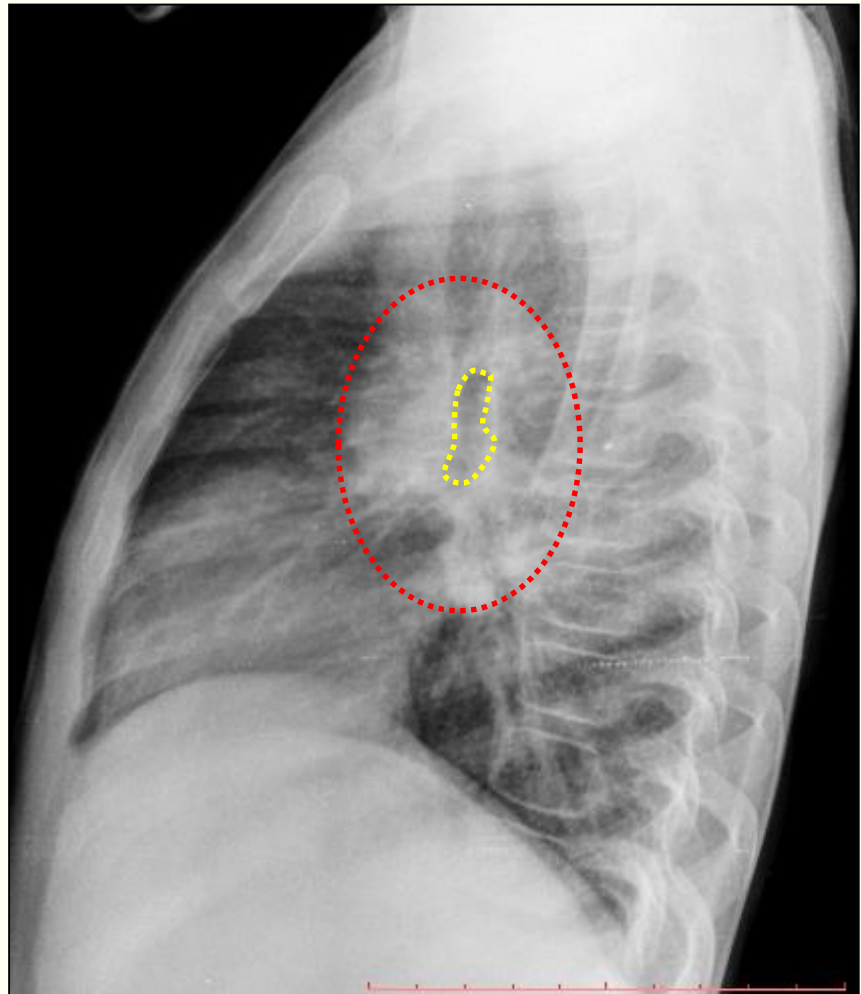

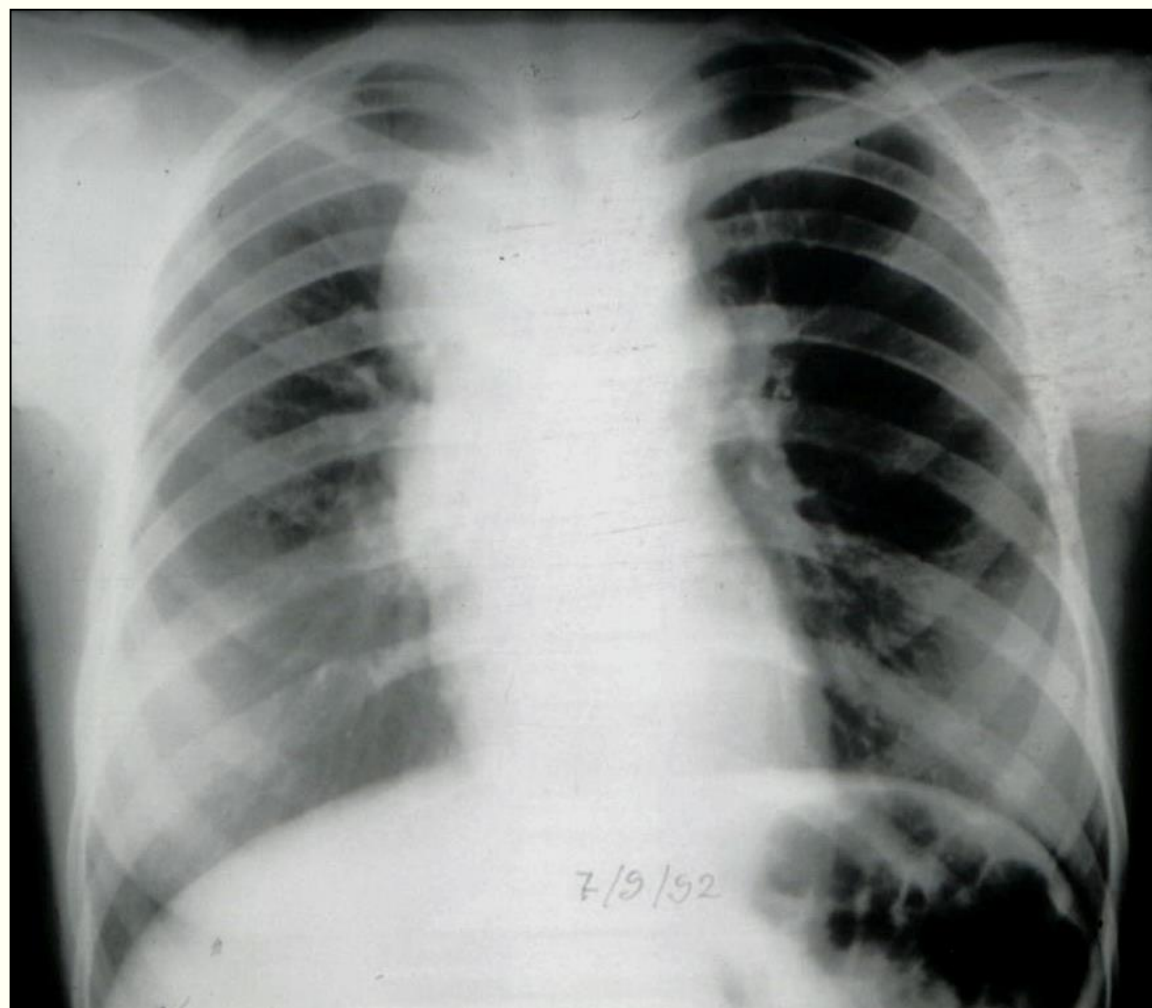

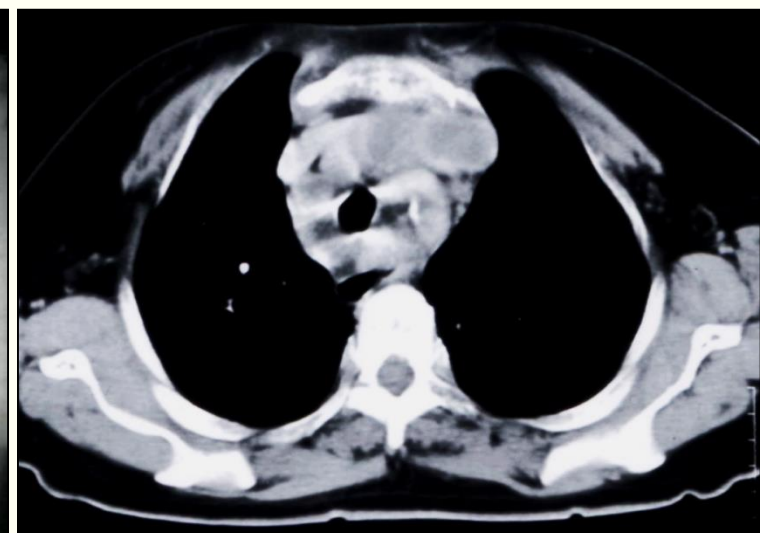

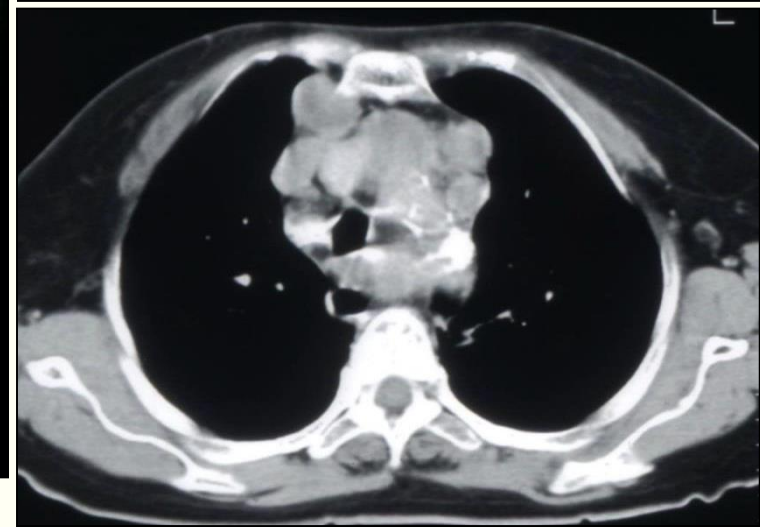

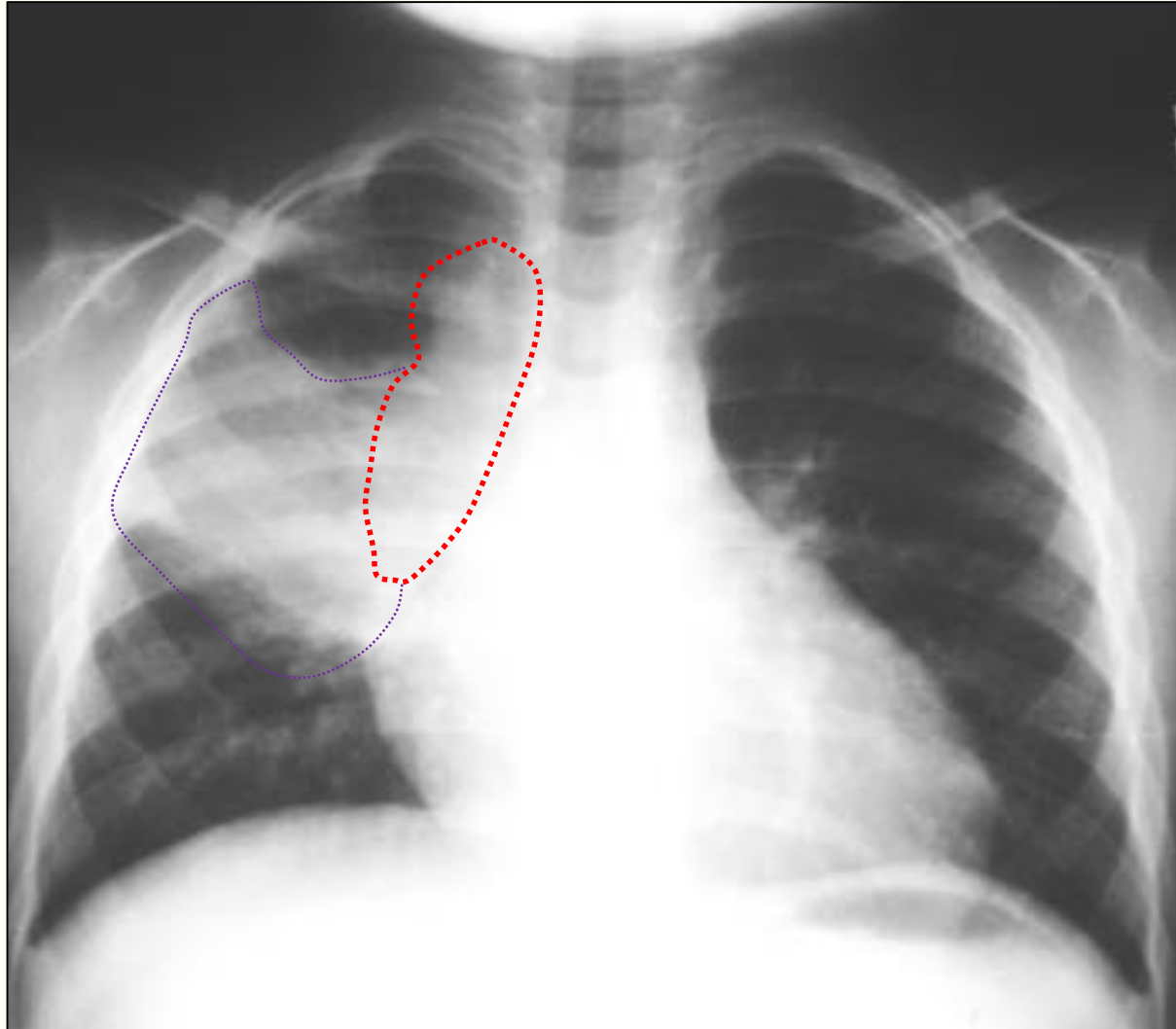

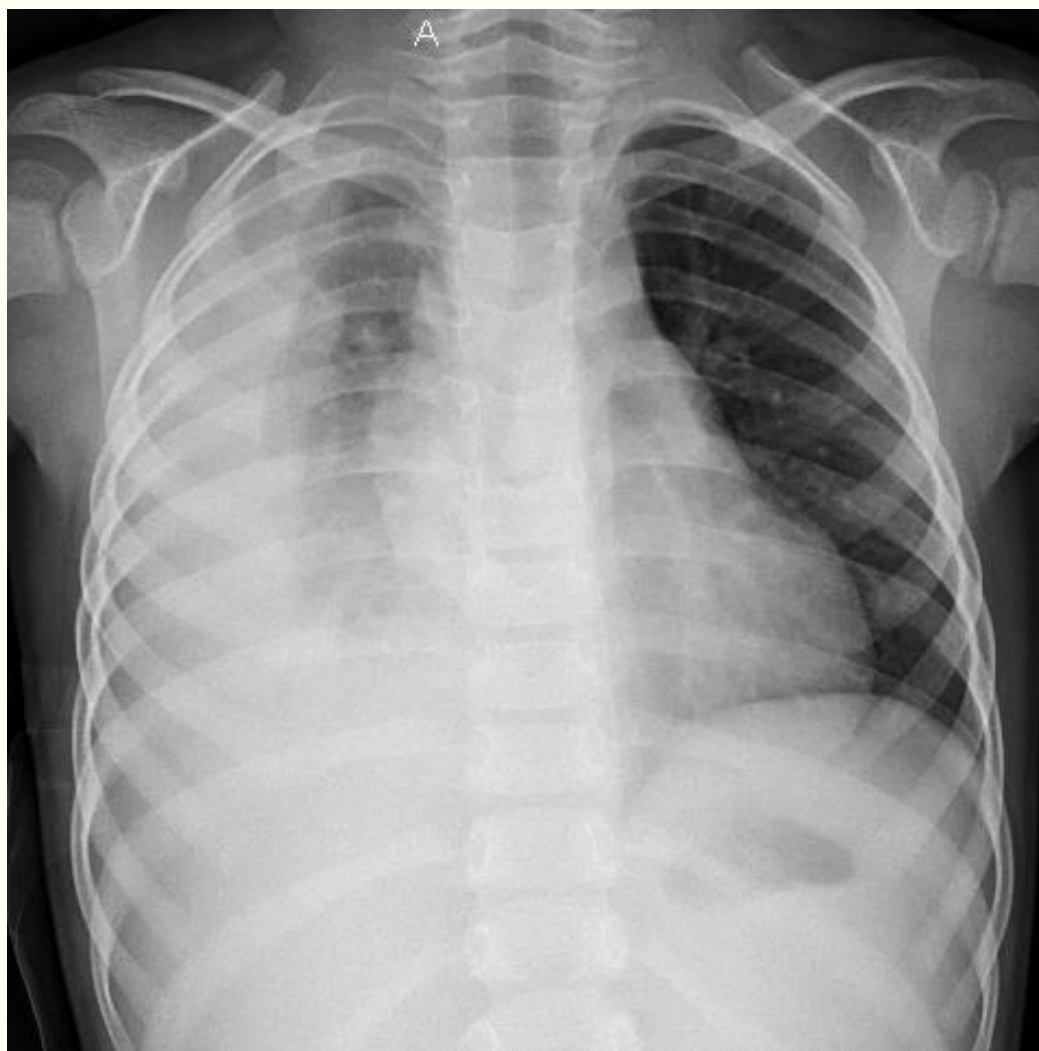

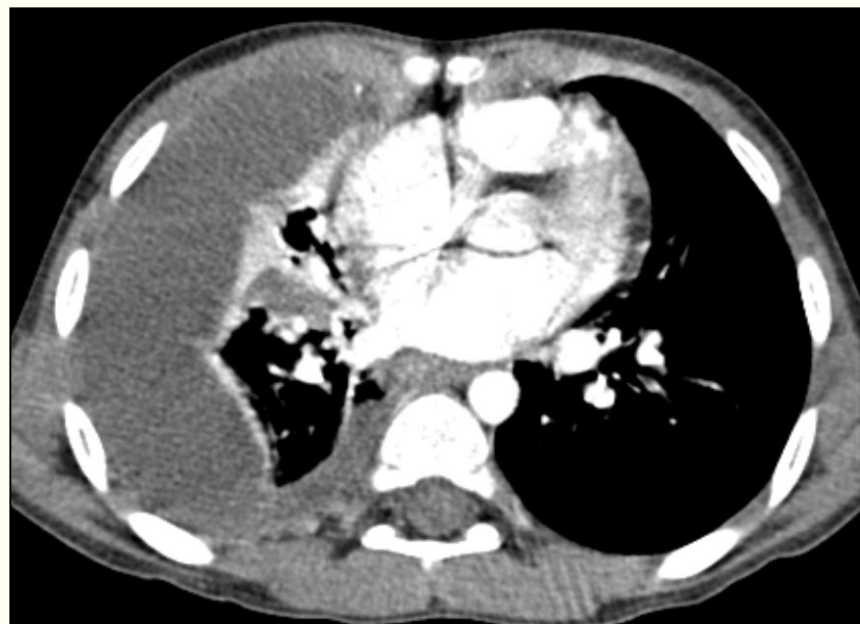

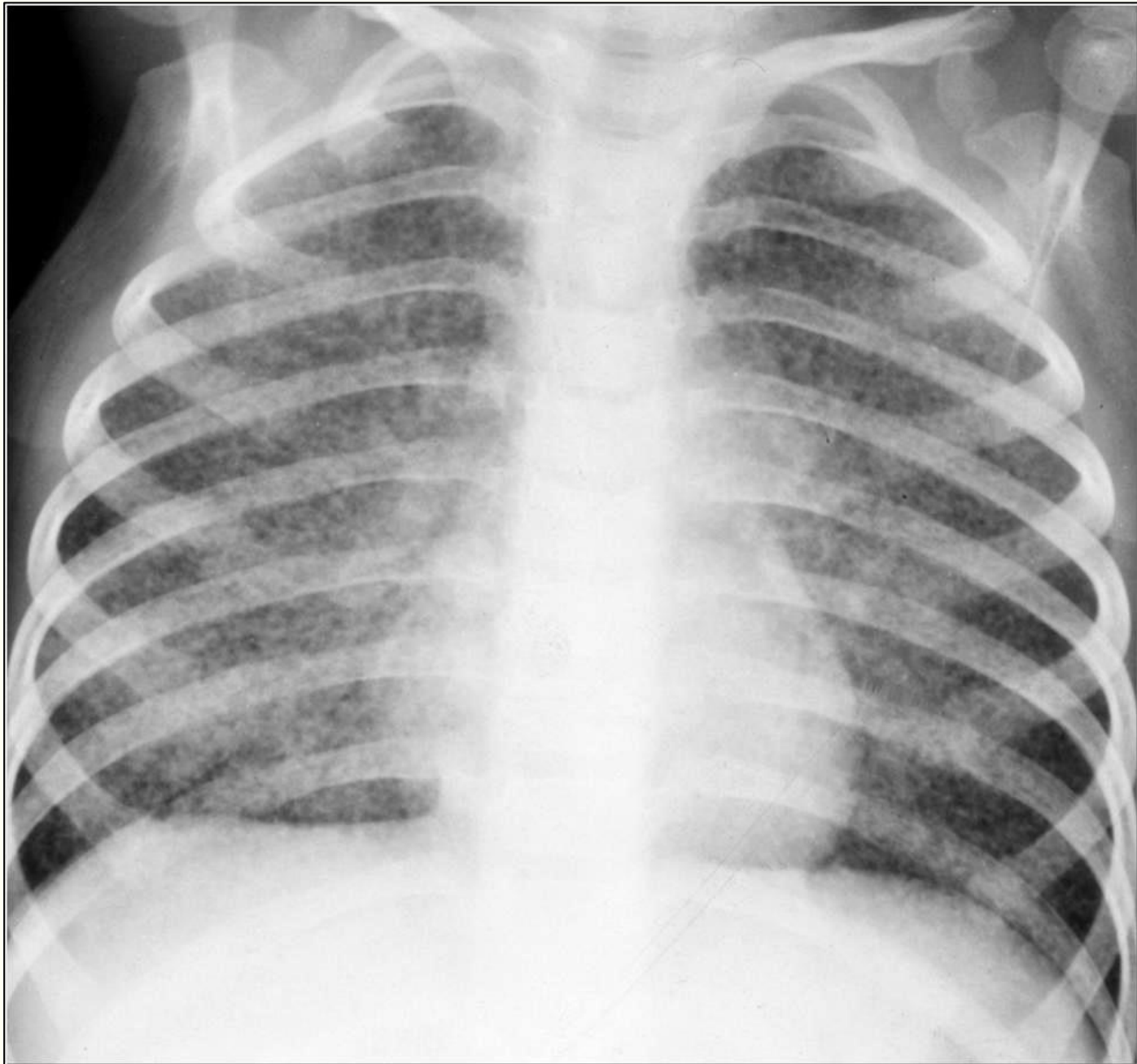

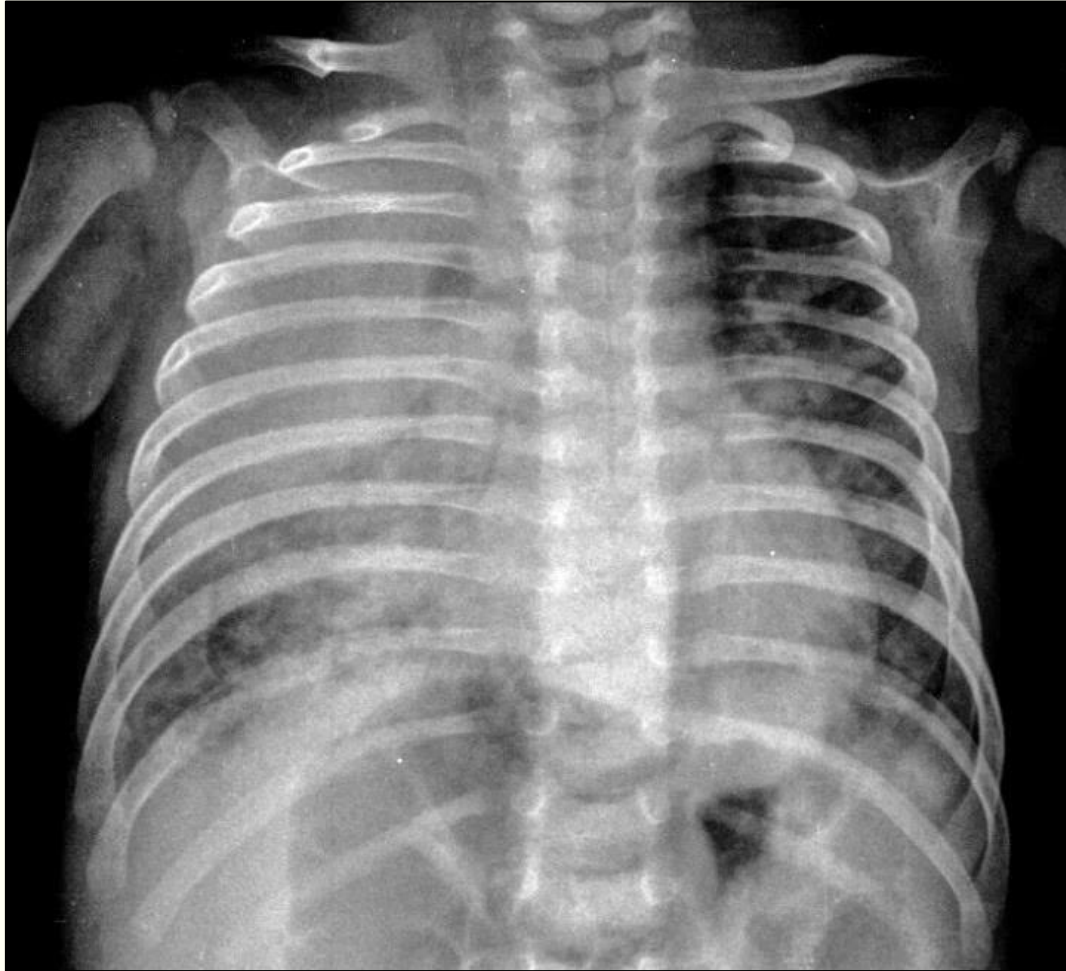

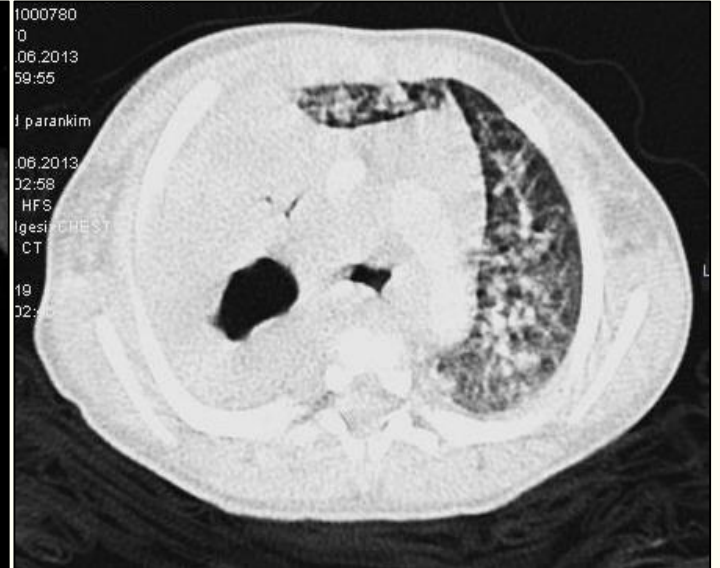

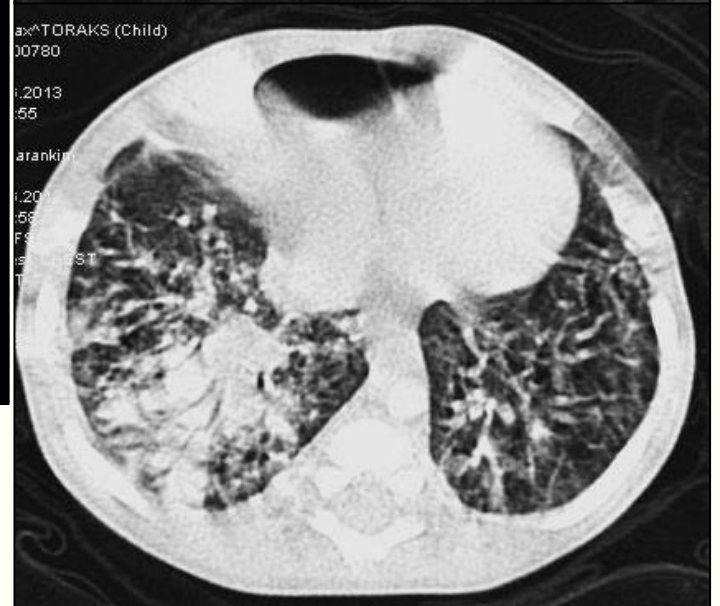

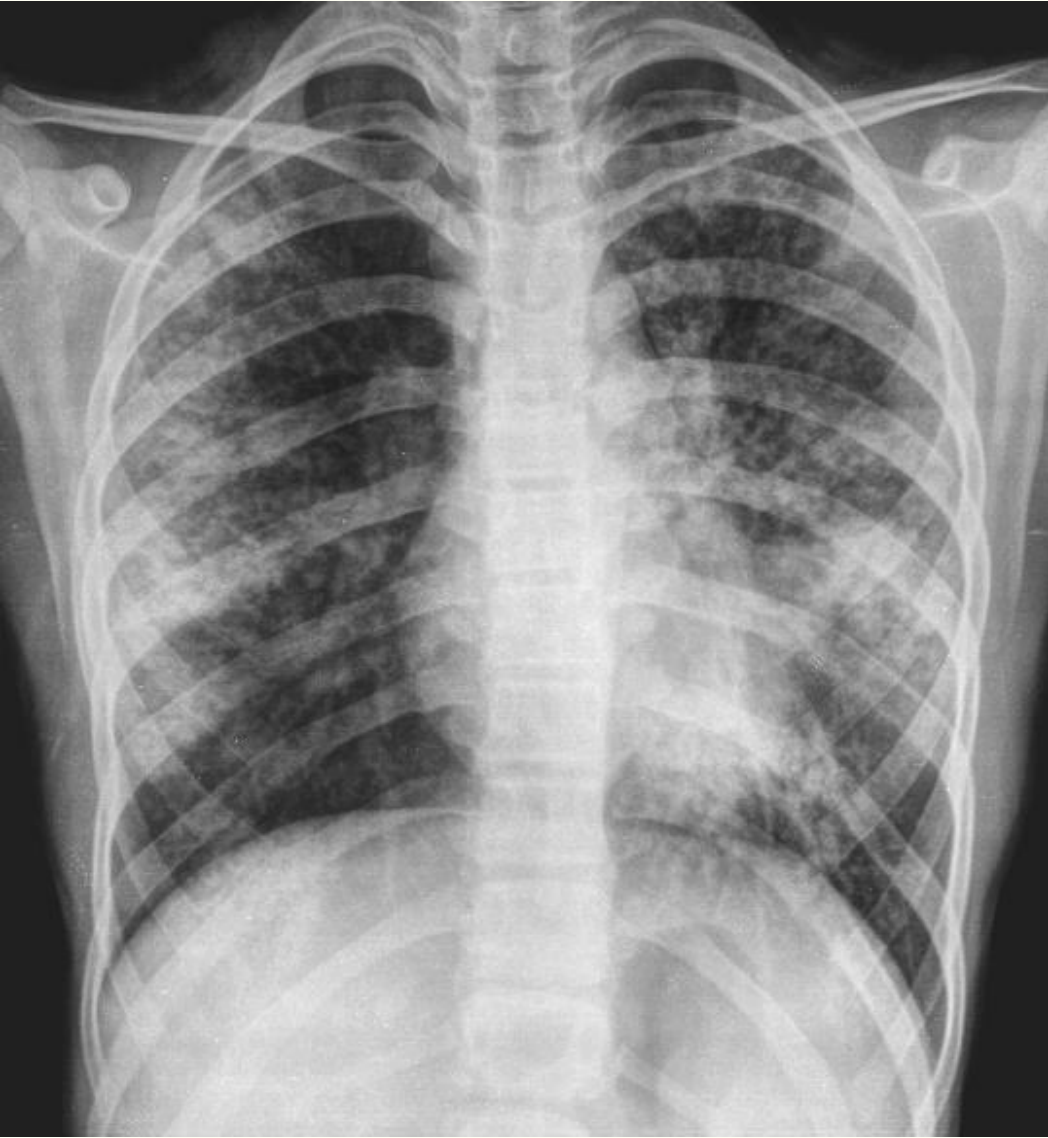

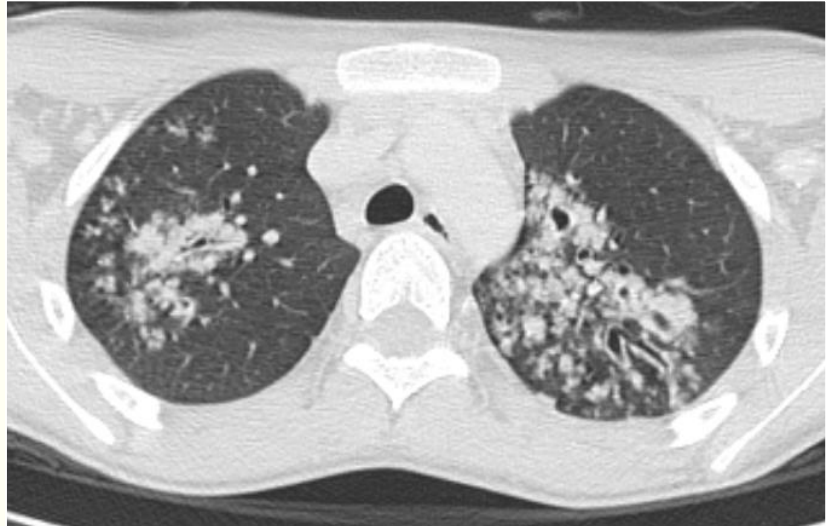

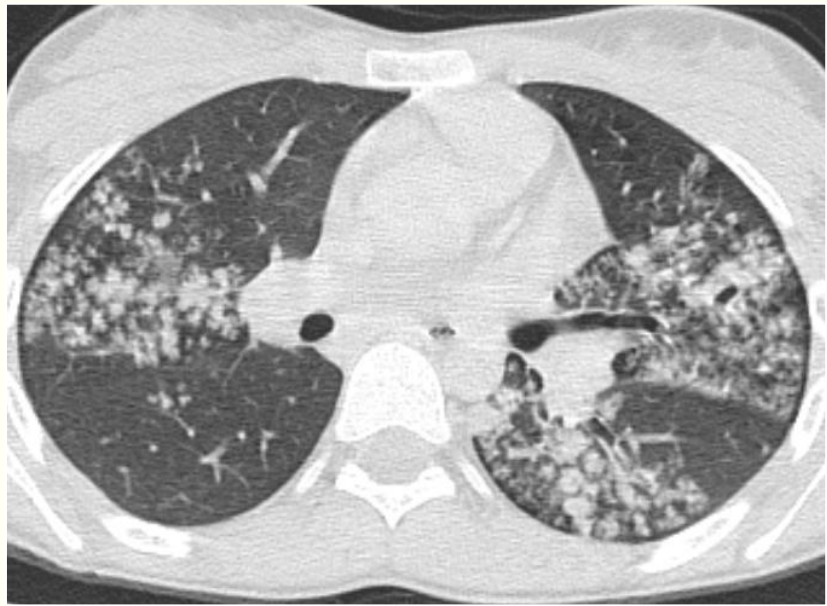

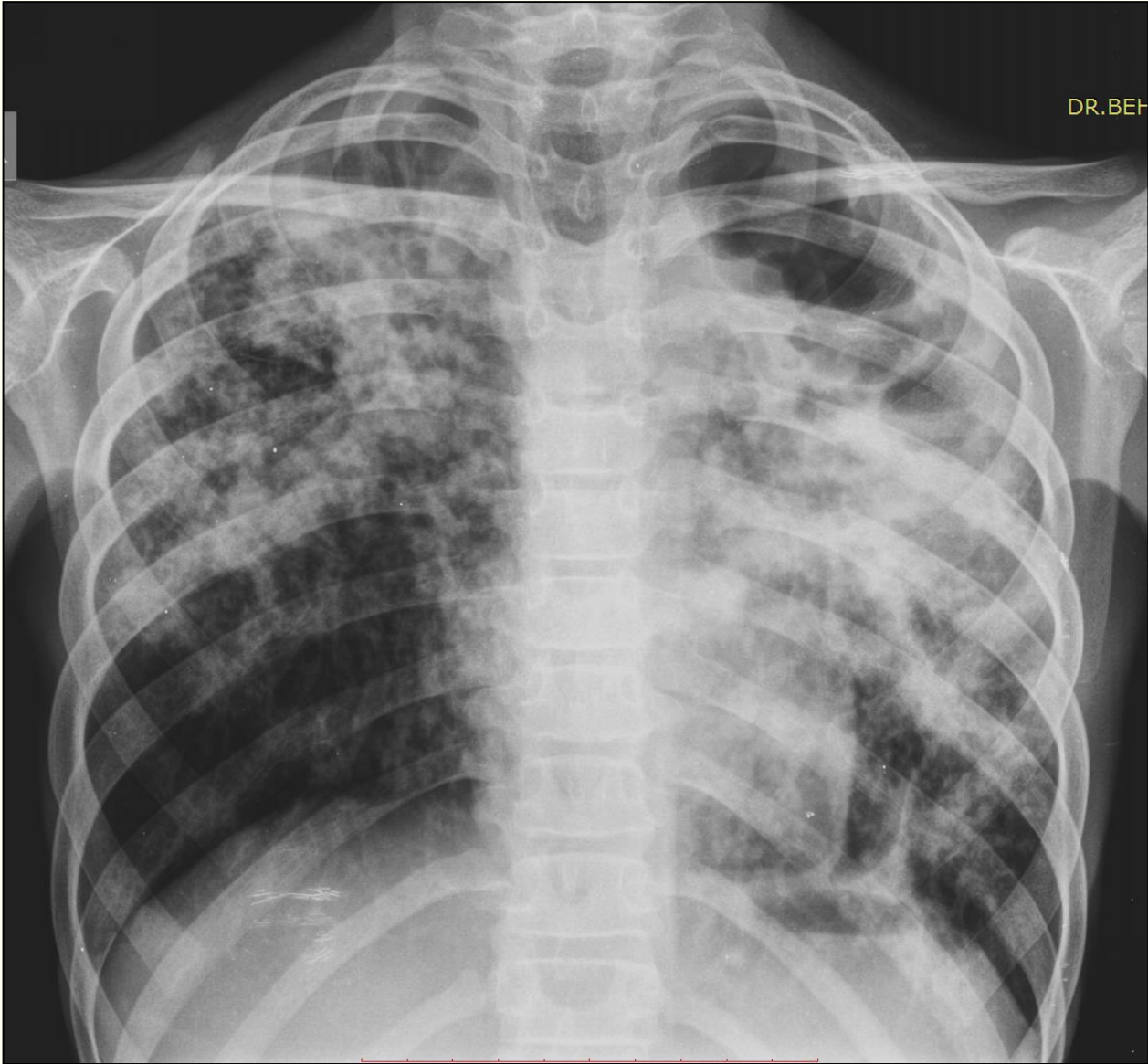

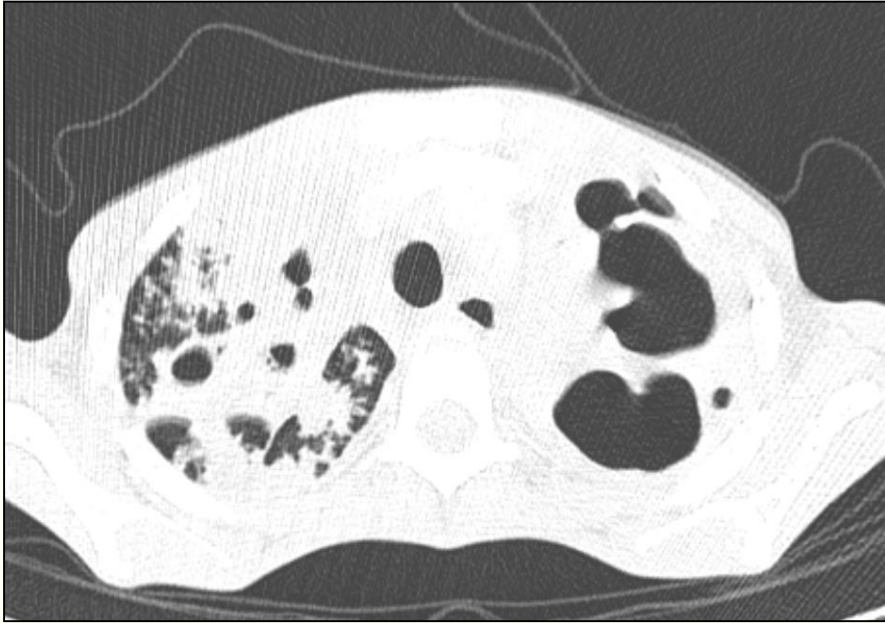

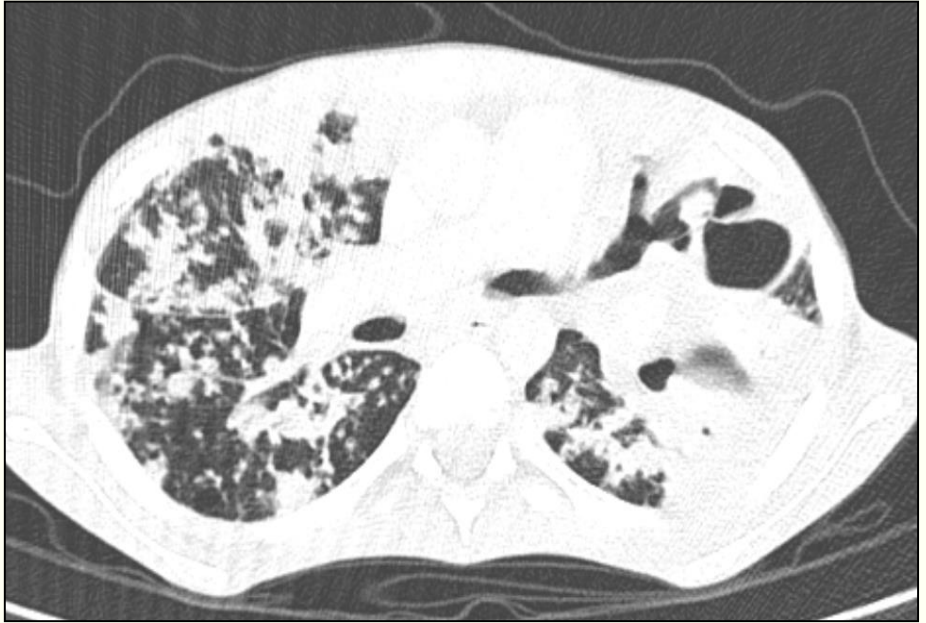

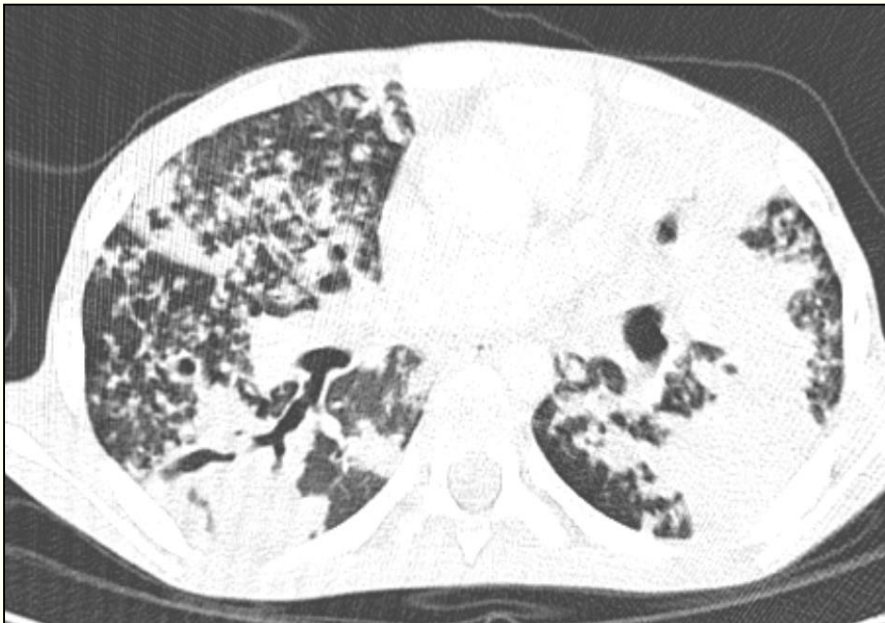

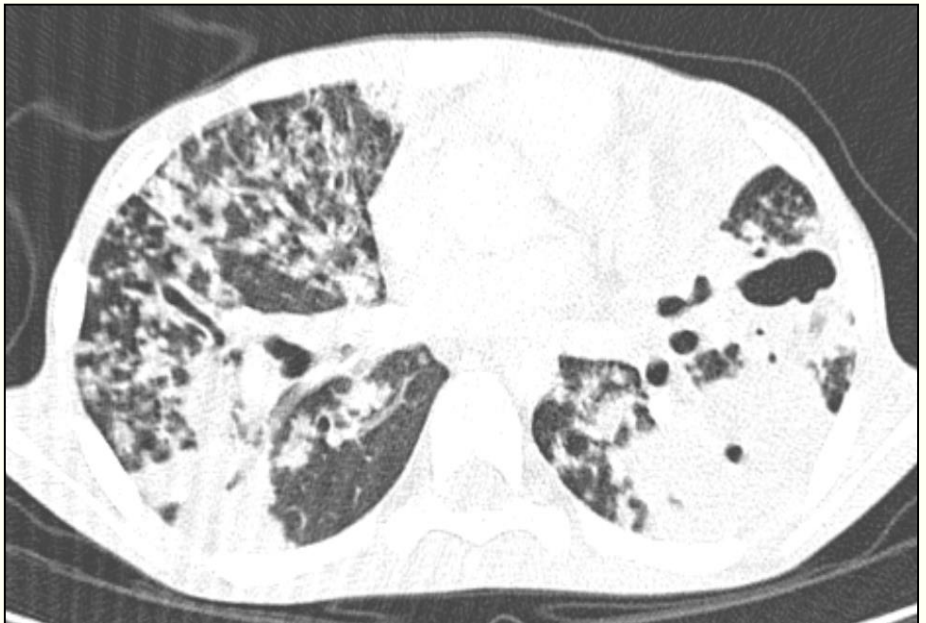

Primer Tüberkülozun Radyografik Bulguları

Parankimal konsolidasyonlar	****
Büyümüş hiler-mediastinal lenf bezleri	****
Plevral tutulum	***
Mediastinal lenf bezleri	*
Miliyer TB	Nadir
Primer kompleks	Nadir
Kavite (progresif primer TB)	Nadir

Nadir

İlginiz için teşekkür ederim

Dernek ve Kongrelerinizin de gelişip
güçlenerek devamı için dua ediyorum